

http://boneandspine.com/bony-pelvis-anatomy/

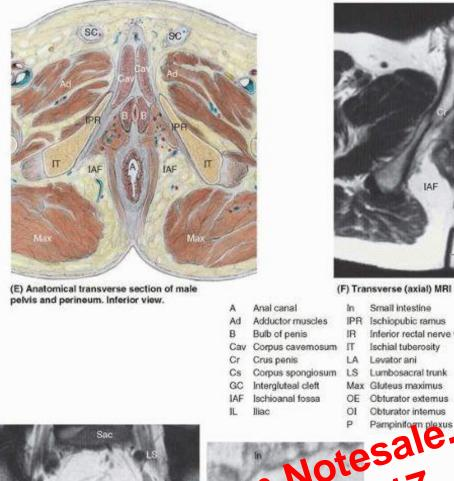

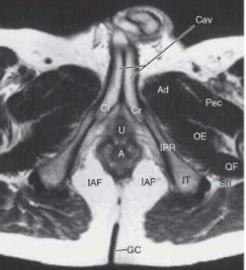

Pec Pectineus

CA A IR	Cs	89.	S	ep	
R OI	Di Di	Pec	Cav Ci		P T
Sac	B Bulb of penis Cav Corpus cavernosum Cr Crus penis Cs Corpus sponglosum GC Intergluteal cleft IAF Ischioanal fossa	IR IT LA LS Max OE	Inferior rectal nerve vessels Ischial tuberosity Levator ani Lumbosacral trunk Gluteus maximus Obturator externus	QF R SC Sep Sk Sn Sv	Quadratus femoris Rectum Spermatic cord Scrotal septum Skin Sala Vinerve Sala Vinerve Sala Vinerve Sala Singlands Public symphysis Testis Urethra
	Ad Adductor muscles	IPR-	Ischiopubic ramus	Pu	Pubic bone

Taken from Moore et al, Clinically Oriented Anatomy, Seventh Edition

(G)