

MIDDLE EAR

- *Eustachian tube*

- dimensions:

- 35-37 mm in adults

- 18 mm in children

- Anteromedial 2/3 →

- cartilaginous

- Posterolateral 1/3 →

- bony

- Tensor veli palatini

- Levator veli palatini



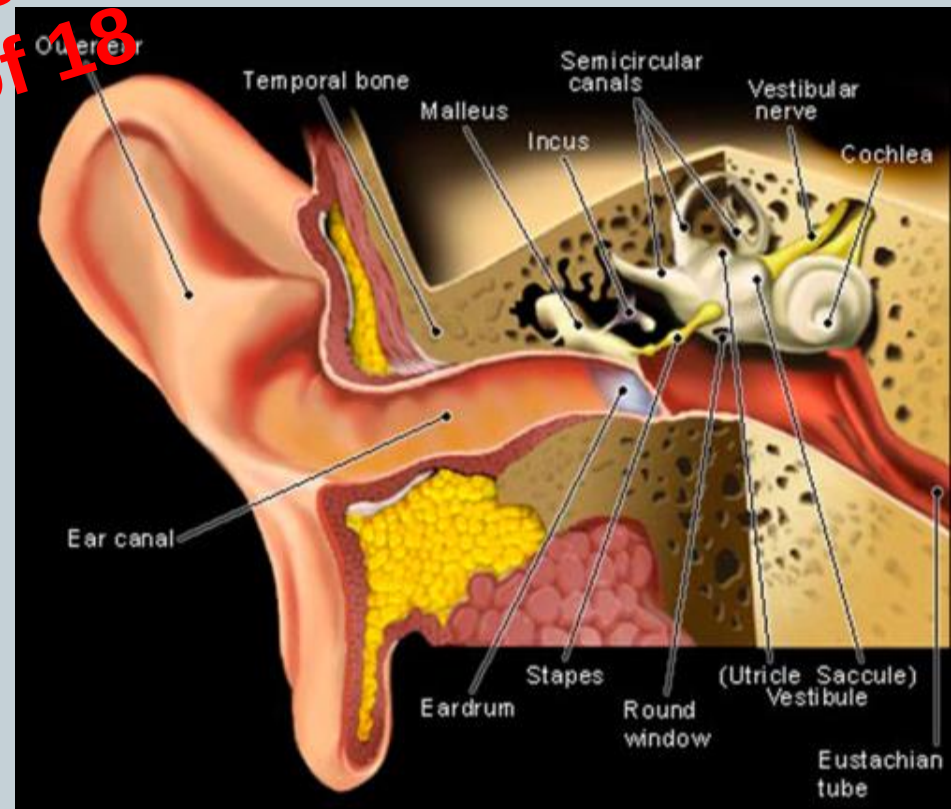

INNER EAR

Preview from Notesale.co.uk
Page 14 of 18



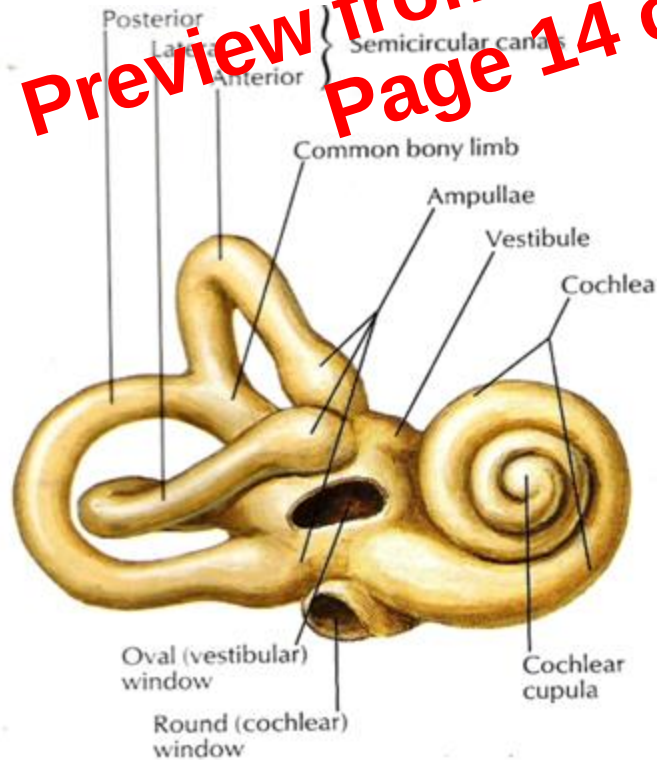

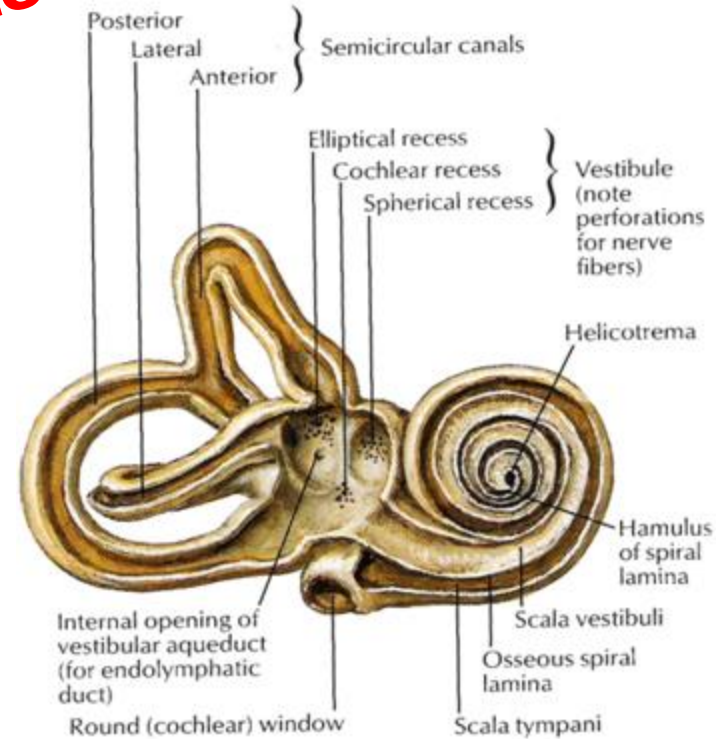

INNER EAR

B. Membranous labyrinth

3. endolymphatic sac

4. cochlear duct

Right membranous labyrinth with nerves: posteromedial view

