Tissues in the lungs

Trachea & Bronchi

Elastic fibres misde rucus secretin glands loose tissue utth eleistic smooth small Certilage Abres. muscle

## Trachea

O cartilage

Is strong & Plexible, so it holds open during exhalation · Is C-shaped to allow food to pass down the desophagus without catching

@ loose hosue

· Including glandular tissue, competitive tissue,

(3) Inner uning

Ciliated epithelium & from Note Ariscle & blood vessels
Goblet Cellevier Smooth Page 6 of 12

VESSEL

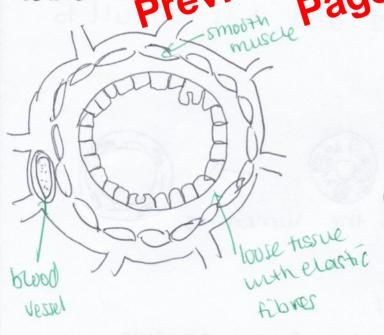

## Bronchiole

- O ino cartilage
- 2) smaller and Namwer
- 3) mainly loose tissues with elastic Pibres and smooth muscle
  - (4) Have alveoli at end
  - (9 less mucus secreting gland

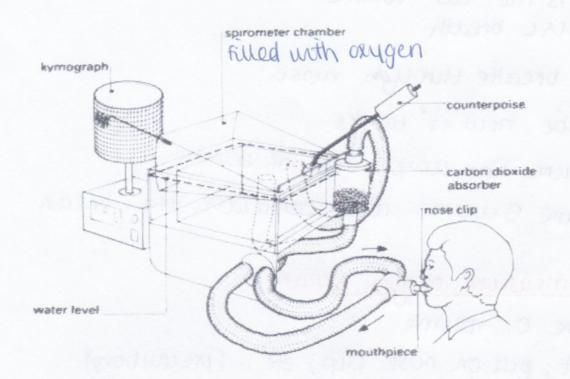

\* oxygen-filled chamber
floating on a tank of water.

\* person base NV = attacher to tube connected to

chamber.

\* oxygen inhaled: chamber sink; breathing out: floats up.

\* movement recorded using deuta logger

sodaline absorbs (0) exhaled = The total reduction equal volume of az wed up Crowne 02 in = volume cozont), in aerobic respiration, and We is absorbed by seder lime