3. THE PQRSST COMPLEX IN THE EKG

The “PQRST” complex

Preview from Notesale.co.uk
Page 5 of 31



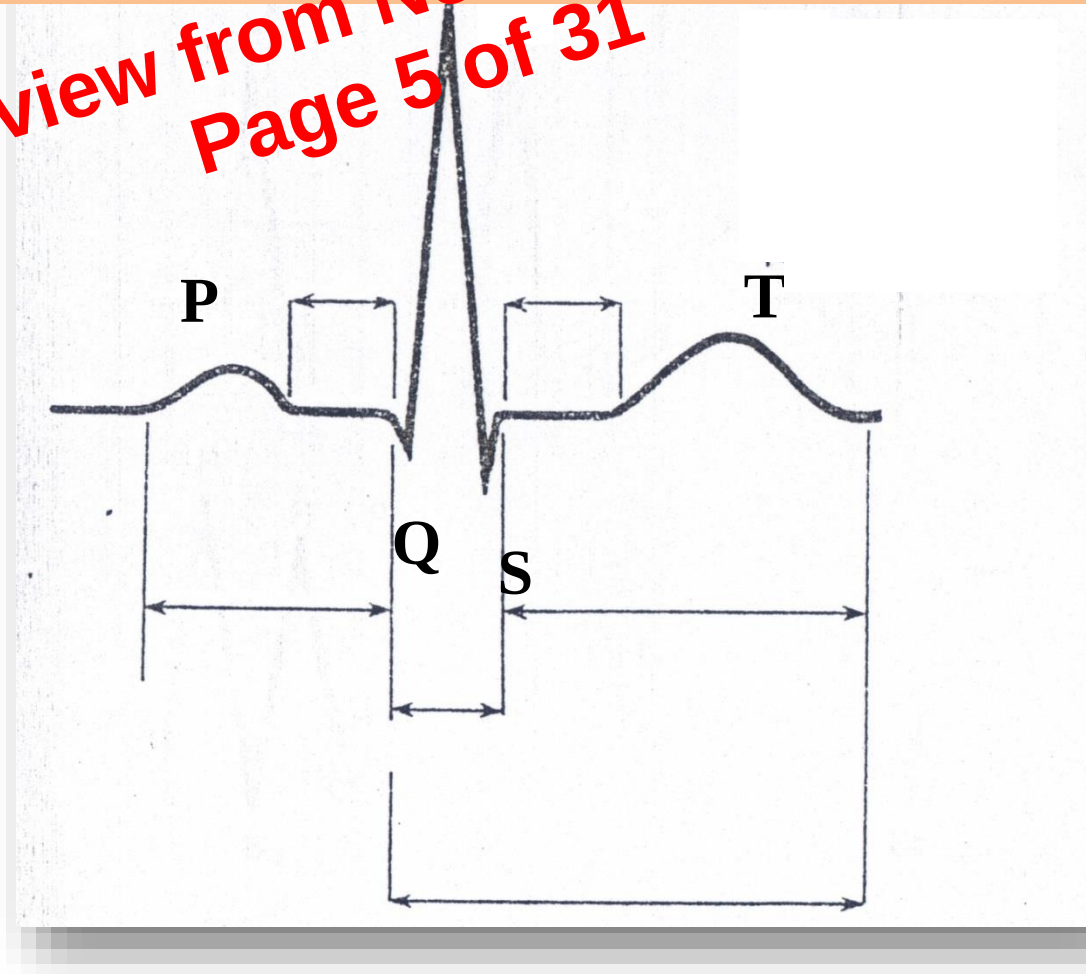

4. PERIPHERAL & PRECORDIAL DERIVATIONS

Standard (peripheral/ limb) leads: I-II-III-aVR-aVL-aVF

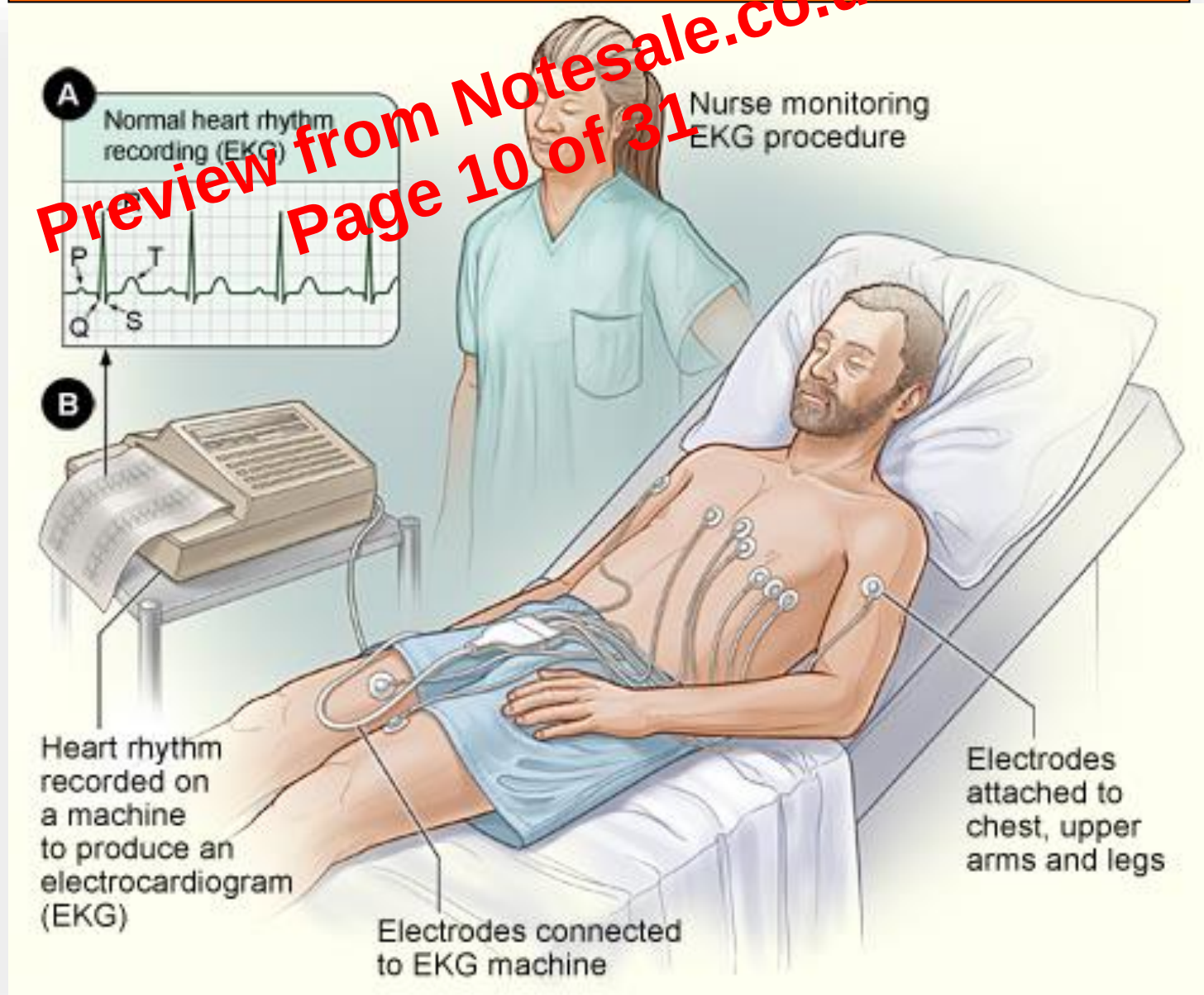

4. PERIPHERAL & PRECORDIAL DERIVATIONS

Standard (peripheral/ limb) leads: I-II-III-aVR-aVL-aVF



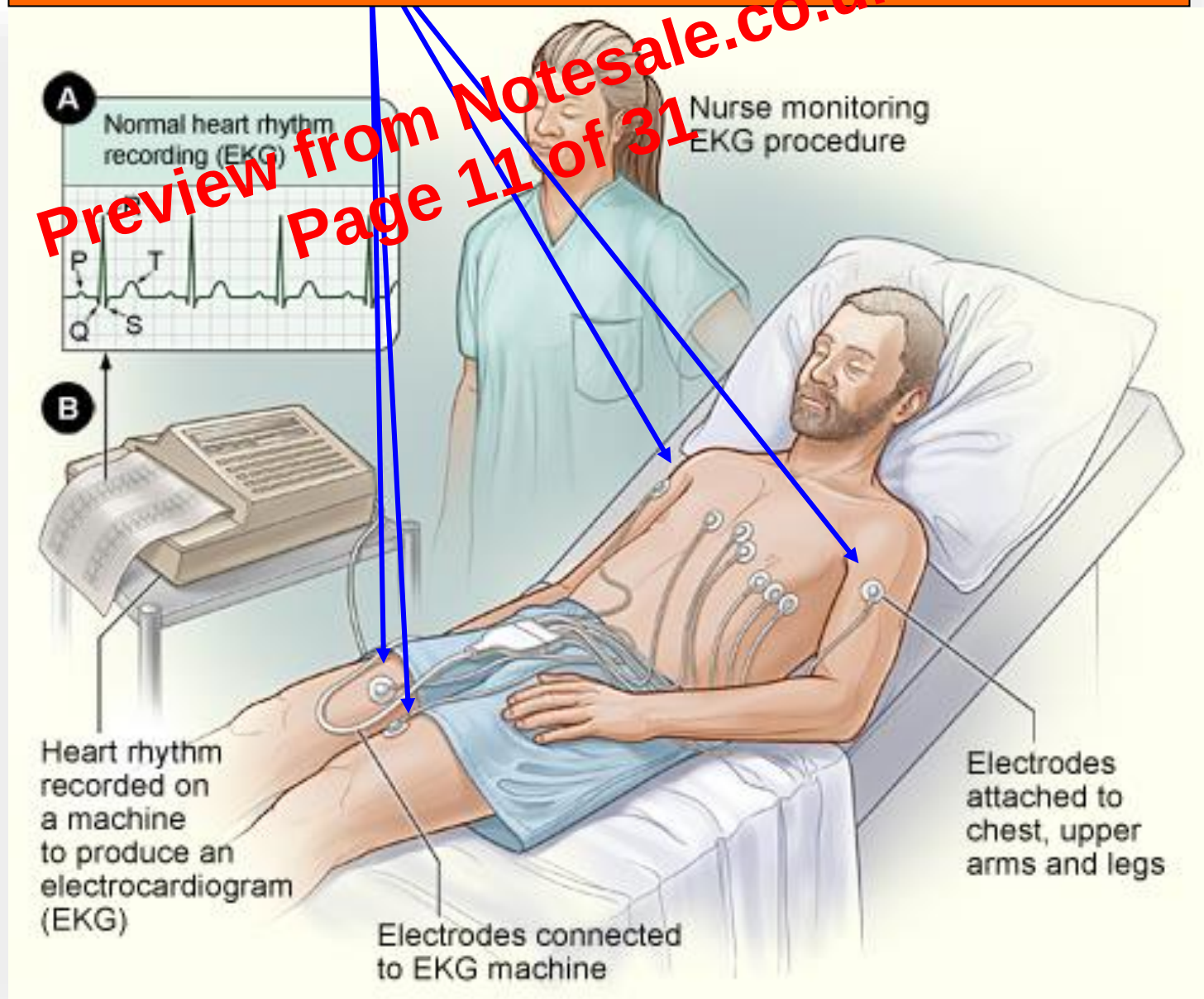

VENTRICULAR TACHYCARDIA



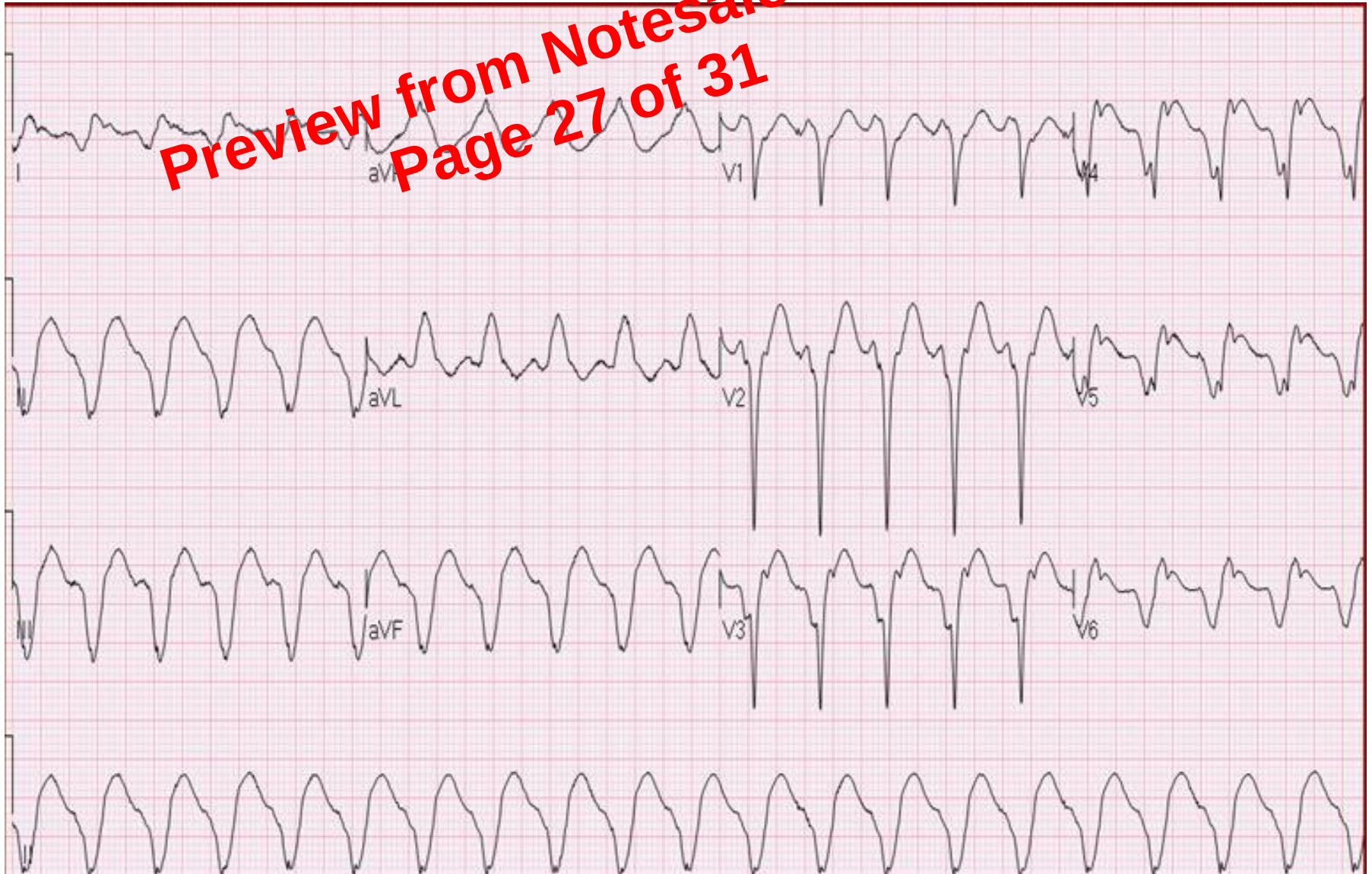

LEFT BUNDLE BRANCH BLOCK

Preview from Notesale.co.uk
Page 28 of 31

