You can add false colour and create 3D anatomical reconstruction to view a more detailed structure of the heart

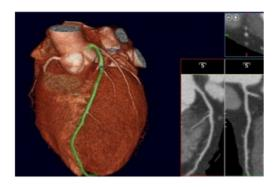

3D Anatomical Reconstruction

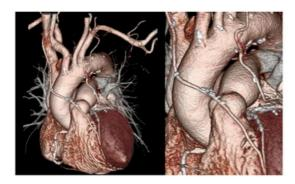

High resolution for smaller coronary artery segments and side branches

CT Cardiac Angiography

- More accurate than any other non-invasive modality
- Excellent diagnostic accuracy
- Limitations:
 - Slow HR (<80) needed (but meds can be given to slow the heart)

Cardiac MRI

Difficulty assessing narrowing with severe calcification - contrast is quite the No functional information
Cannot intervene

Anatomical and functional calcological actions and support of the North Contrast is quite the North Contrast in the North Contrast is quite the North Contrast in the North Contrast is quite the North Contrast in the North Contrast is quite the North Contrast in the North Co Anatomical and u signals emitted from the body's hydrogen

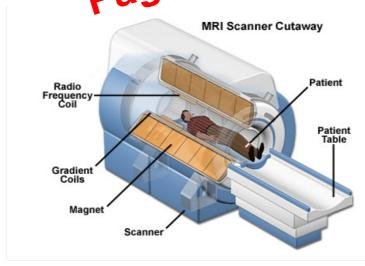

• Patients who are dependant upon cardiac pacemakers or those who have metallic foreign objects in the brain or around the eye cannot be scanned with an MRI