

Medial two third:-

- 1. Round in shape
- 2. Has four surfaces anterior, posterior, superior and inferior.

Surfaces:-

- 1. Anterior surface is **convex forward**.
- 2. Posterior surface is smooth.
- 3. Superior surface is rough in its medial part.
- 4. Inferior surface has oval impression and lateral part of this surface has a longitudinal subclavian groove.
- 5. Nutrient foramen lies at lateral end of subclavian groove.

Attachment:-

- Anterior surface gives origin to pectoralis mape Sale.co.uk
 Rough superior surface gives origin to react a surface gives origin to r 3. Oval impression an inferior surface give attachment to costoclavicular ligament.
- 4. Subclavian groever wes insertion to subclavius muscle and clavipectoral fascia.

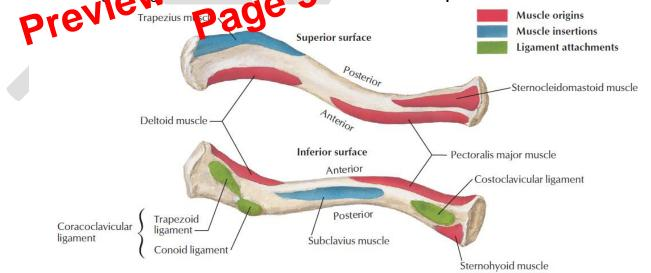

Nutrient Artery:-

Branch of **suprascapular artery** (branch of thyro-cervical trunk).

Ossification:-