Arteries of the Upper Limb:

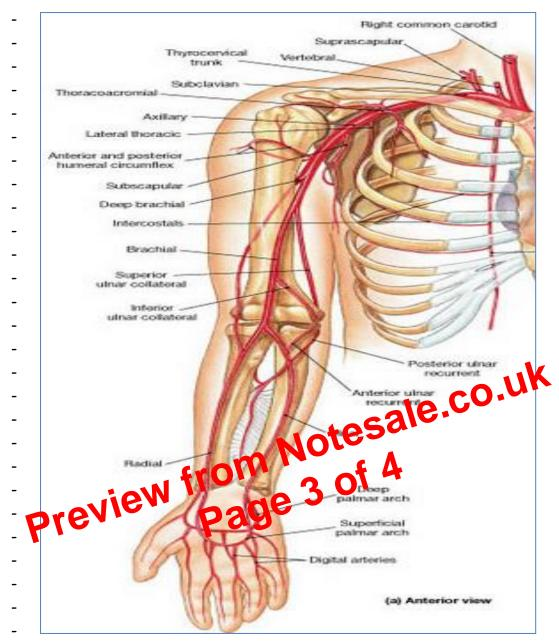

- The SUBCLAVIAN artery crosses the FIRST RIB to become the AXILLA ARTERY.
- AXILLA artery gives of posterior + anterior circumflex humeral arteries which then anastomose.
- AXILLA artery descends down the humerus to become the **BRACHIAL** artery at the **LOWER BORDER OF TERES MAJOR**.
- A second branch is the **PROFUNDA BRACHI** which is in the **posterior compartment** of the arm in the brachum + peters out at the **distal** end of the **ARM**. It is NOT in the forearm.
- The **brachial** artery splits into the **RADIAL** + **ULNAR** arteries at the elbow. Bifurcation can occur higher though.