- Squamous suture –between the parietal bone and the lower part of the temporal bone the par squamosal



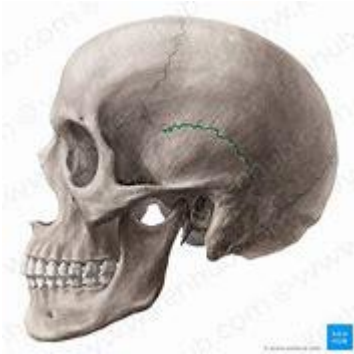

- Sphenoparietal- between the sphenoid bone and the parietal



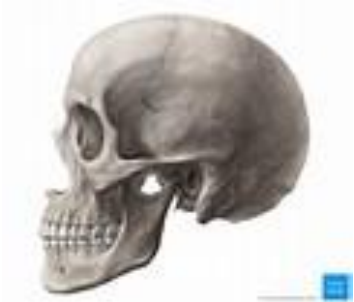

- Sphenosquamous suture- the greater wing of the sphenoid and the squamous part of the temporal bone



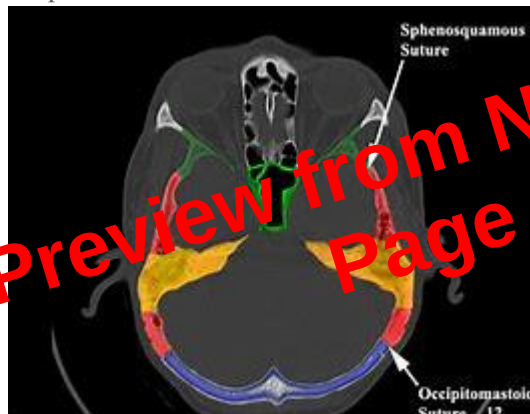

- Parietomastoid-between the parietal bone and the mastoid process of the temporal bone



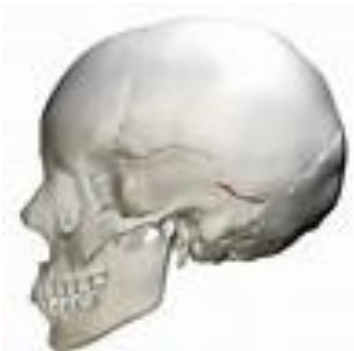

- Occipitomastoid suture- between the occipital and the mastoid part of the temporal bone