



#### Four kinds of represent in the adult humans are

- Incisor (8): For cutting and biting
- Canines (4): For tearing and piercing

Premolars (8): For crushing and grinding

Molar (12): For crushing, grinding and masticating food.

## Preview from 17 of 32 page 17 of 32

#### **Tongue**

- Freely movable organ.
- Attached to the floor of oral cavity by franulum.
- Help in chewing food.

- → Aids in swallowing
- $\rightarrow$  An organ of taste

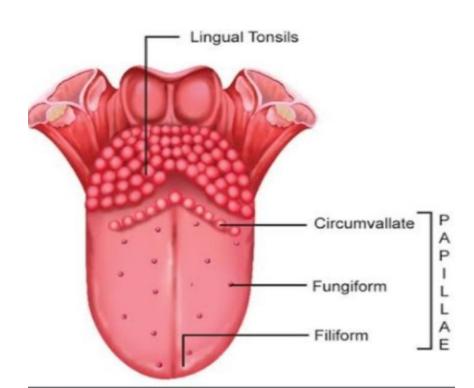

### Preview from 29 of 32 ntestine

#### Consists of:

- 1. Appendix
- 2. Caecum
- 3. Colon (ascending, transverse descending and sigmoid)
- 4. Rectum

- Length: Approx. 1.5 m
- Width: 7.5 cm

# Preview from 32 of 32 Preview from 32 of 32 Colon

- Concerned with conservation of water, sodium or other minerals and formation of faeces.
- Descending colon: opens into the rectum which opens out through anus.