

Border movement in sagittal plane

- Traces the movement of mandible from

Centric occlusion (CO)



Maximum protrusion (F)



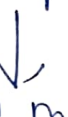

Maximum mouth opening (E)



closing while returning to CO

while closing condyle translates (EB) the → F

Preview from Notesale
Page 2 of 5

