Triangles in Surgery

Triangle	Borders	Importance	Image
SHERREN'S triangle	Bounded by the umbilicus, symphysis pubis and the anterior superior iliac spine	Indicates the area of hyperaesthesia in an acute episode of appendicitis.	
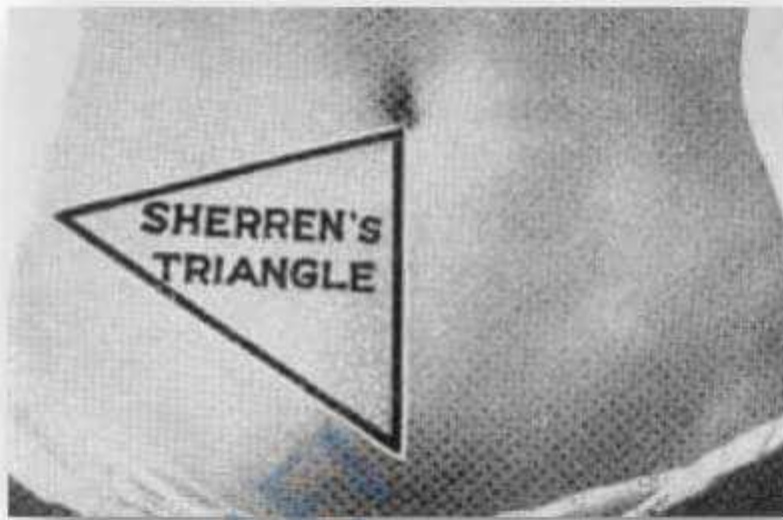

SCALENE triangle	Bounded by scalenus anticus anteriorly, scalenus medius posteriorly and first rib inferiorly.	Subclavian artery and trunks of the brachial plexus pass through the scalene triangle where they may be compressed causing thoracic outlet syndrome	
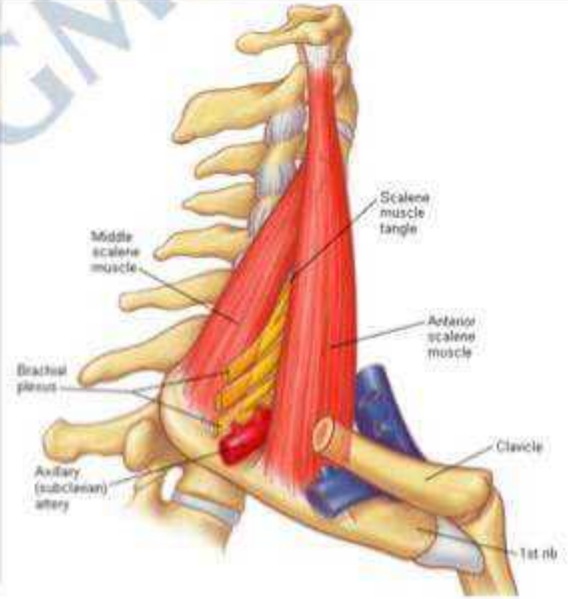

UROGENITAL triangle	A transverse line joining the anterior parts of the ischial tuberosities and passing immediately anterior to the anus divides the perineum into two triangles, anal and urogenital triangle	- Anal triangle contains the termination of the anal canal in the median plane and an ischiorectal fossa on each side. - Both the perineal and ischiorectal spaces in the anal triangle are common sites of abscess	

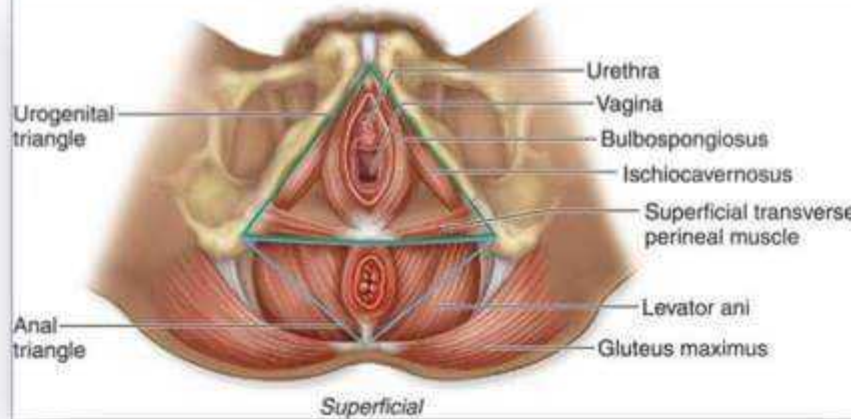

Preview from Notesale.co.uk
page 6 of 6