

Preview from 1 of 29

Page 1 of 29

Femur (file Femur (thigh bone) Posterior Anterior crucuate crucuate ligament ligament Lateral Medial collateral collateral ligament ligament Medial Lateral meniscus meniscus Fibula © 2010 Medicine Net, Inc. Tibia (shin bone)

# **Quadriceps femoris:**

line, medial lip of linea aspera, and medial supracondylar ridge.

## **Vastus lateralis:**

**Root of greater** trochanter, lateral lip of gluteal tuberosity, and lateral lip of linea aspera.

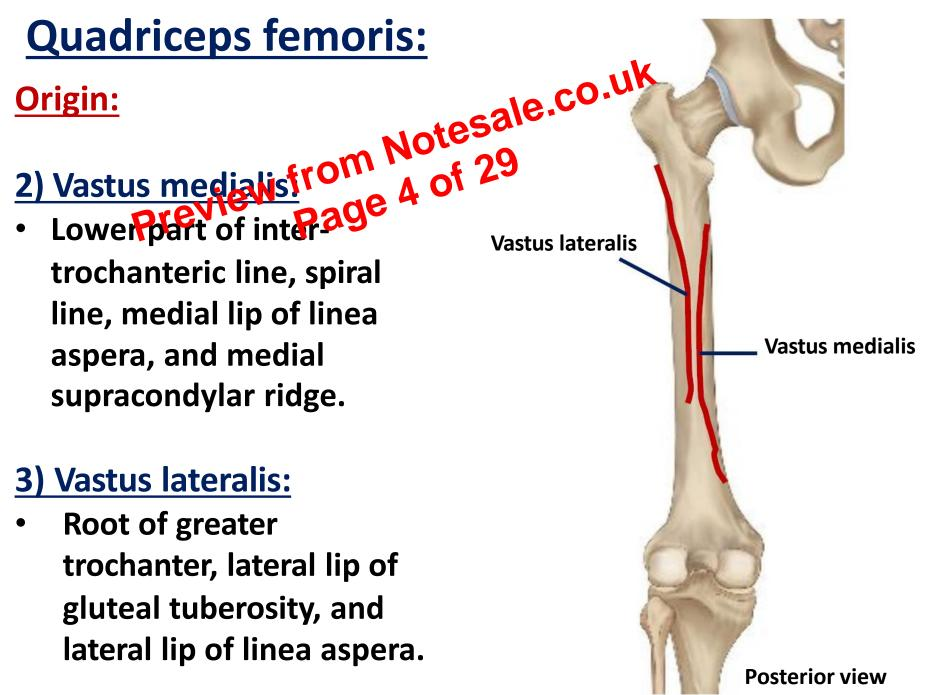

## **Quadriceps femoris:**

### **Actions (cont.):**

Lower deep fibers of vastus sale.co.uk intermedius forms m Notes articularis gentu muscle 8 of 29 which tenses and pulls the knee joint capsule superiorly during knee extension to protect it from crushing between femur and tibia.

- Quadriceps muscle is supplied by femoral nerve (it is an anterior compartment muscle).
- Each head has its own branch from the femoral nerve.

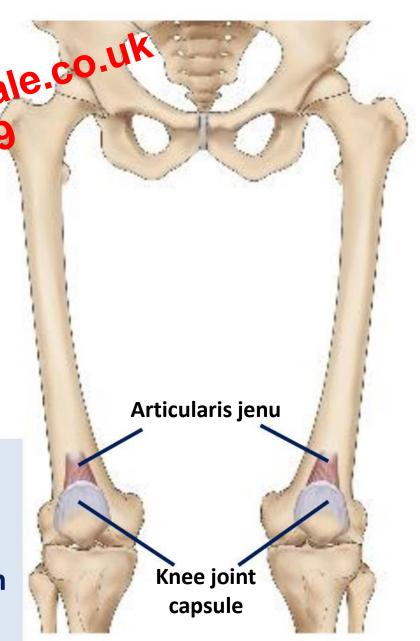

# **Biceps femoris:**

## Origin:

Long head: ischiald@berosity 29
 + sacrotederous ligament.

 Short head: lower part of lateral lip of linea aspera + upper part of lateral supracondylar ridge.

#### **Insertion:**

Into the head of fibula.

