

Lecture 5

HIR Respective Compartment)

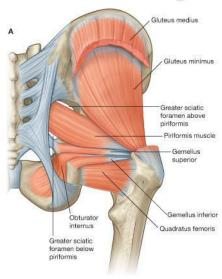



Piriformis:

Origin:

Anteriorestimace of graddle
3 sacral pieces.

Insertion:

Upper border of greater trochanter of femur (it passes through the greater sciatic foramen).

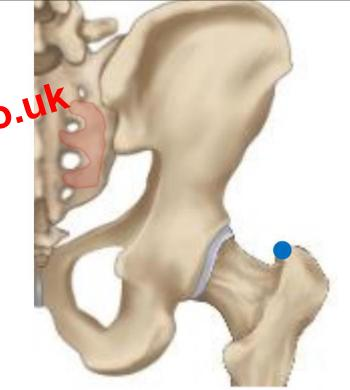

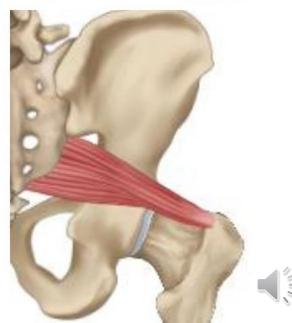

Actions of the 6 small muscles:

- They rotate the thighat Notes ale co.uk
 the hip joint less from the sale co.uk the hip jointdenerally 23 of 27 (they are called the lateral rotators of the hip joint) (they cross behind the hip joint).
- They stabilize the hip joint (specially during abduction of the thigh).
- They help also in horizontal extension of the thigh at the hip joint.

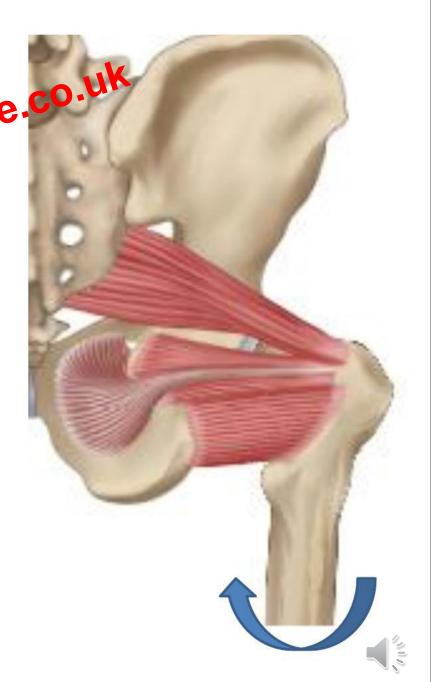

Applied anatomy:

SAFE AREA FOR INTRAMUSEULAR INJECTION

- Intramuscular injection enables a large amount of a drug to be introduced at once but absorbed gradually.
- The injection site must be carefully selected to avoid injury to the underlying large vessels and nerves.

Outer upper quadrant of the buttock is the safe area for intramuscular injection to avoid injury to the underlying sciatic nerve



