

Pectoralis Minor

- **Origin** 3rd to 5th ribs near their costal cartilages
- **Insertion** Medial border and superior surface of coracoid process of scapula
- **Action** Stabilizes scapula by drawing it inferiorly and anteriorly against thoracic wall
- **Innervation** Medial pectoral nerves;



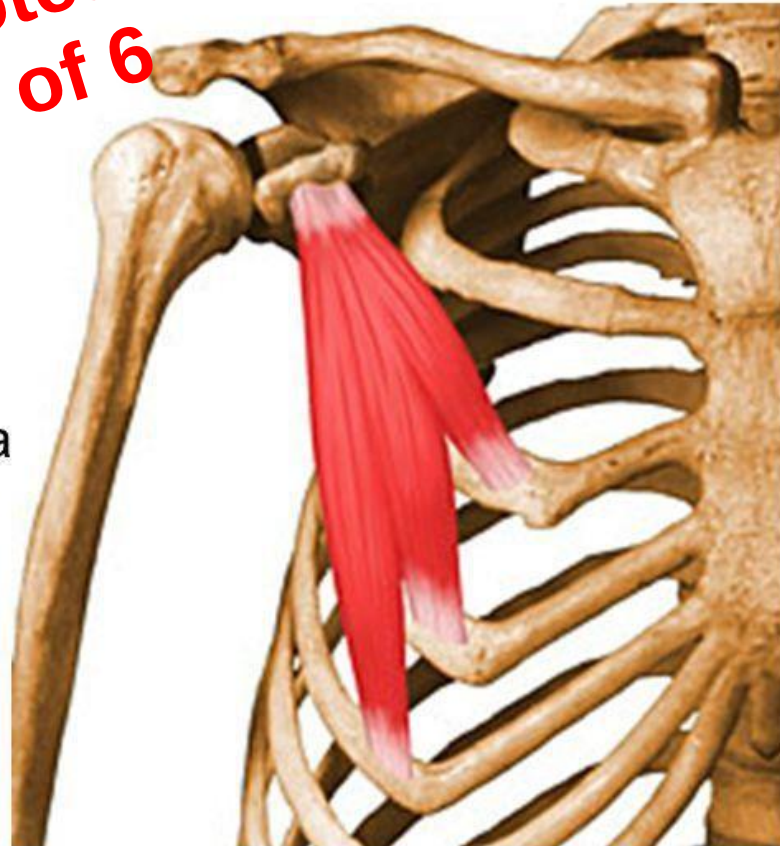

**Action :draw Scapula Anteriorly = Protraction of the scapula
draw Scapula Inferiorly**