Vertebral Column

- General Characterististesale
- The vertebral column 40 consists of 33 vertebrae (7 cervical, 12 thoracic, 5 lumbar, 5 fused sacral, and 4 fused coccygeal vertebrae).

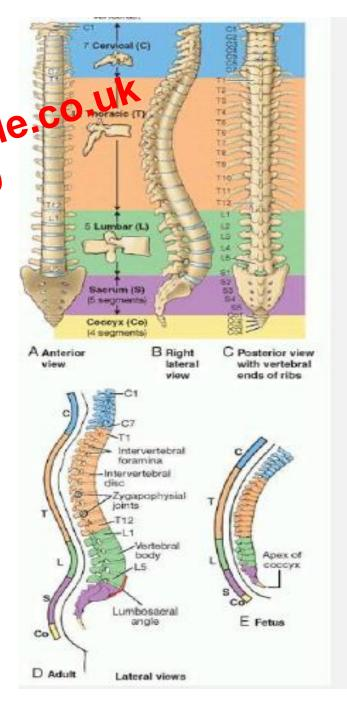

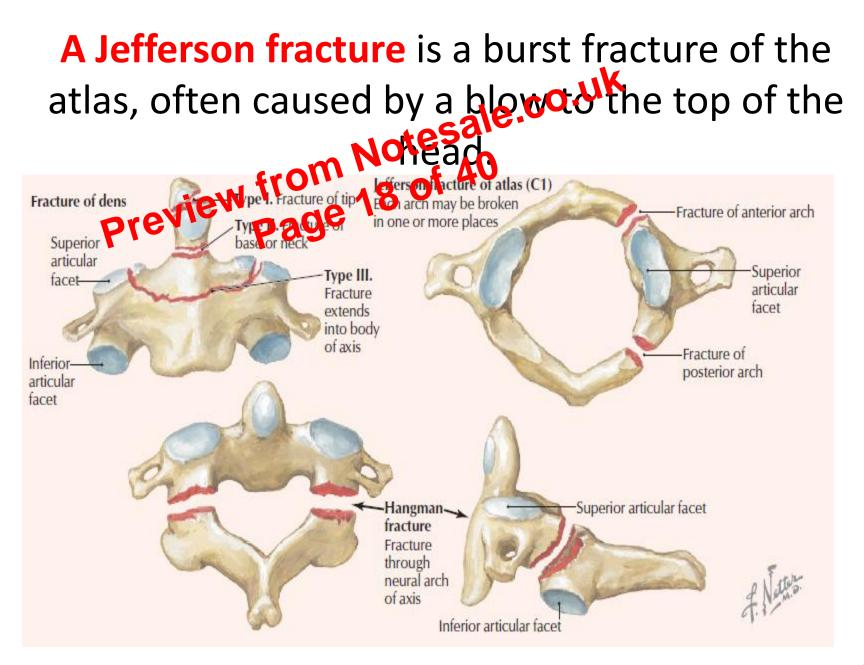

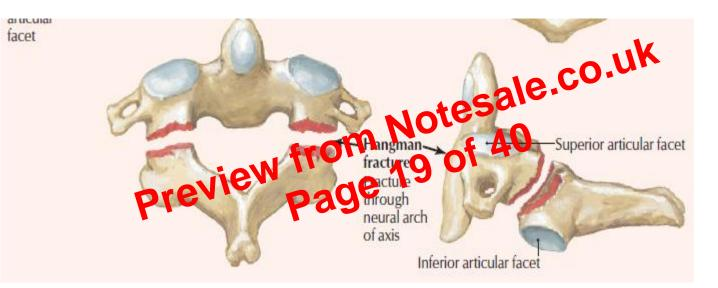

- The "hangman" fracture, a pedicle fracture of the axis, can be stabilized, if subject survives, with or without spinal cord damage
- Hangman's fracture may occur as a result of judicial hanging or automobile accidents. In this fracture, the cruciform ligament is torn and the spinal cord maybe crushed, causing

Spondylitis (ankylosing or rheumatoid spondylitis) Involves inflangeation of the joints between the

- vertebrae and sacroiliac joints.
- Ankylosing spondylitis is a form of chronic inflammatory arthritis, the most common of which is rheumatoid arthritis, and causes pain, stiffness, swelling, and limited motion in the (lower) back.
- It causes the affected vertebrae to fuse or grow together, resulting in a rigid spine (bamboo (nine) noor nosture and deformities Pain and

A herniated (slipped) disk output: It is a protrusion of the hucleus pulposus through the termulu softbrosus of the intervertebrat disk into the intervertebral foramen or into the vertebral canal, compressing the spinal nerve root.

• It commonly occurs posterolaterally where

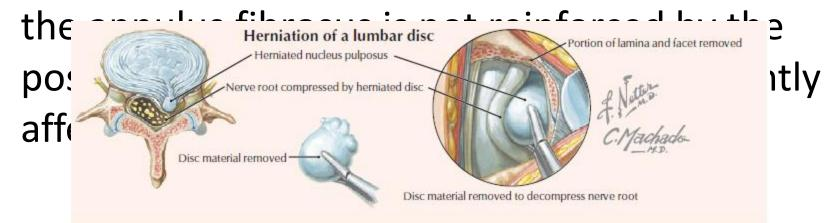

Sciatica: Notesale.co.uk

• It is character by back in radiating from the back into the buttock and into the lower limb and is most commonly caused by herniation of a lower lumbar intervertebral disk.