- vertebral column. \diamond extend from T12 to L3.
- The right kidney is slightly lower in position than the left kidney ?????

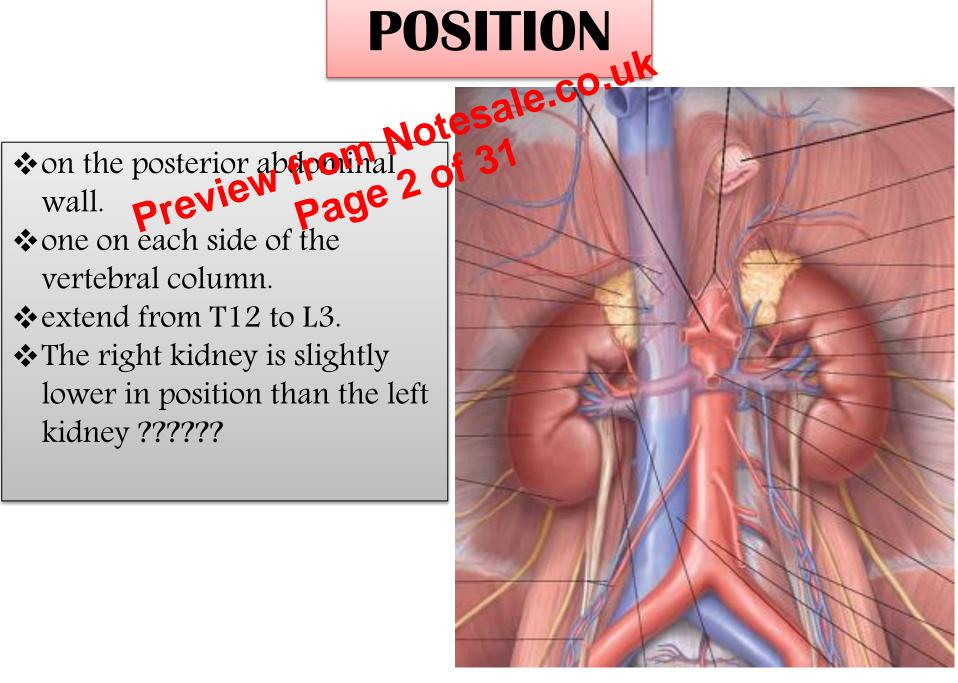

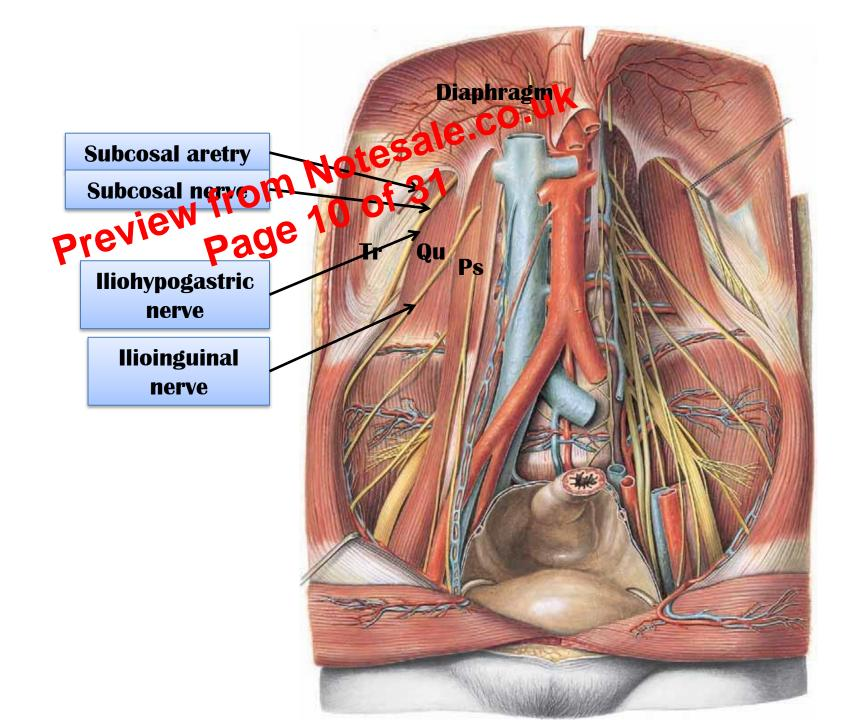

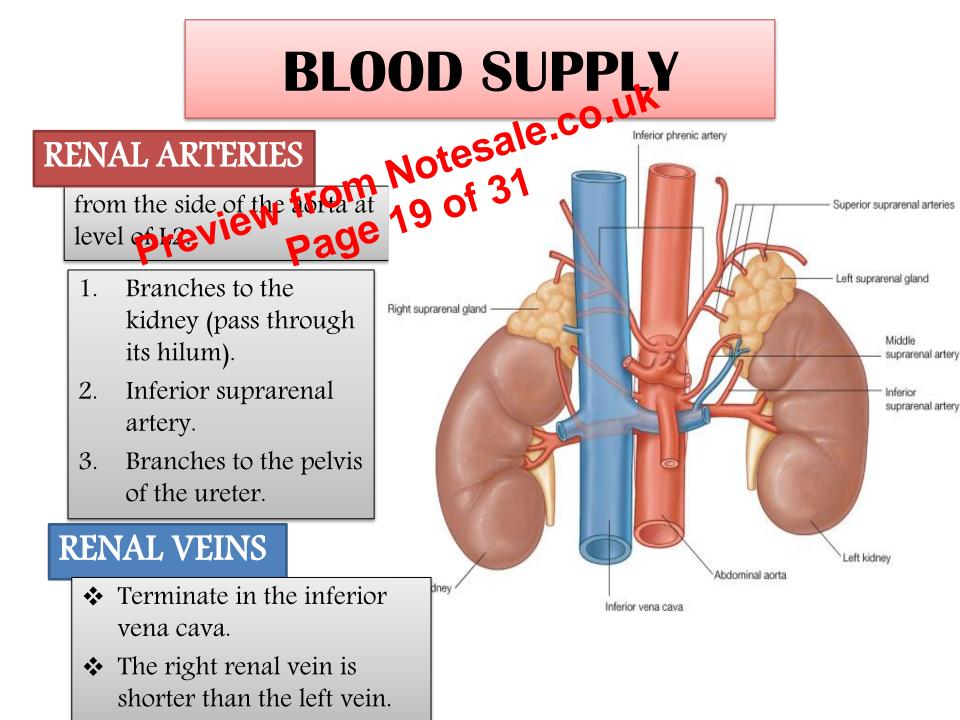

Renal Vein Entrapment (nutcracker) Syndrome

- Ieft renal vein traverses an acute angle between SMA Notesale.C anteriorly and etalominal aorta posteriorly. Page
- Downward traction on the SMA may compress the left renal vein (and perhaps the third part of the duodenum) resulting in a renal vein entrapment syndrome "nutcracker syndrome".

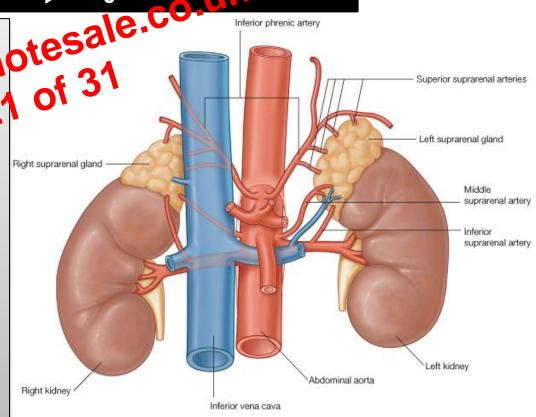

- ✤ The syndrome may include:
 - 1. hematuria or proteinuria.
 - 2. abdominal (left flank) pain.
 - 3. nausea and vomiting (indicating compression of the duodenum).
 - 4. left testicular pain (related to the left testicular vein).

