Histology of the Ovary



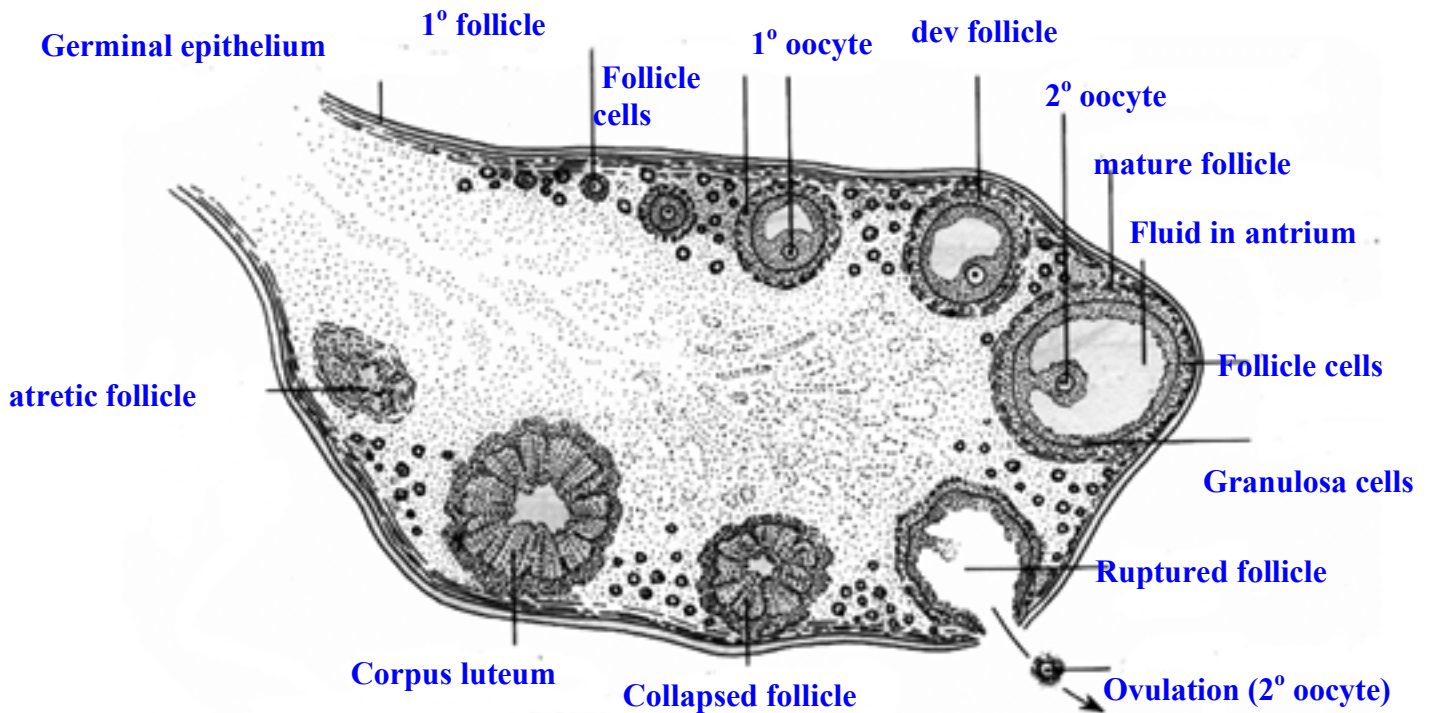

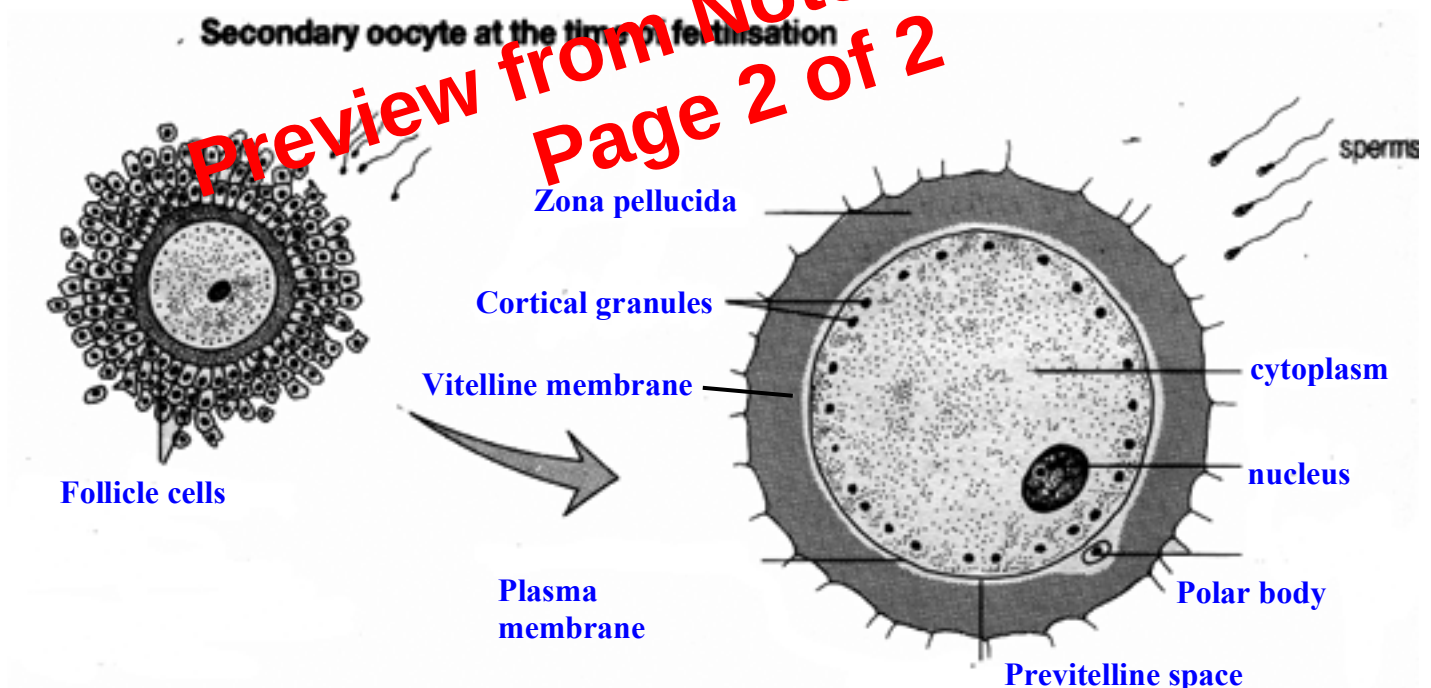

The human egg cell is about 0.1 mm (100µm) across, whereas the sperm at its widest point is 2.5µm in diameter

You are expected to annotate the ovary with the labels above and draw the ovum above.