

Turgescence des veines jugulaires

Preview from Notesale.co.uk
Page 7 of 285



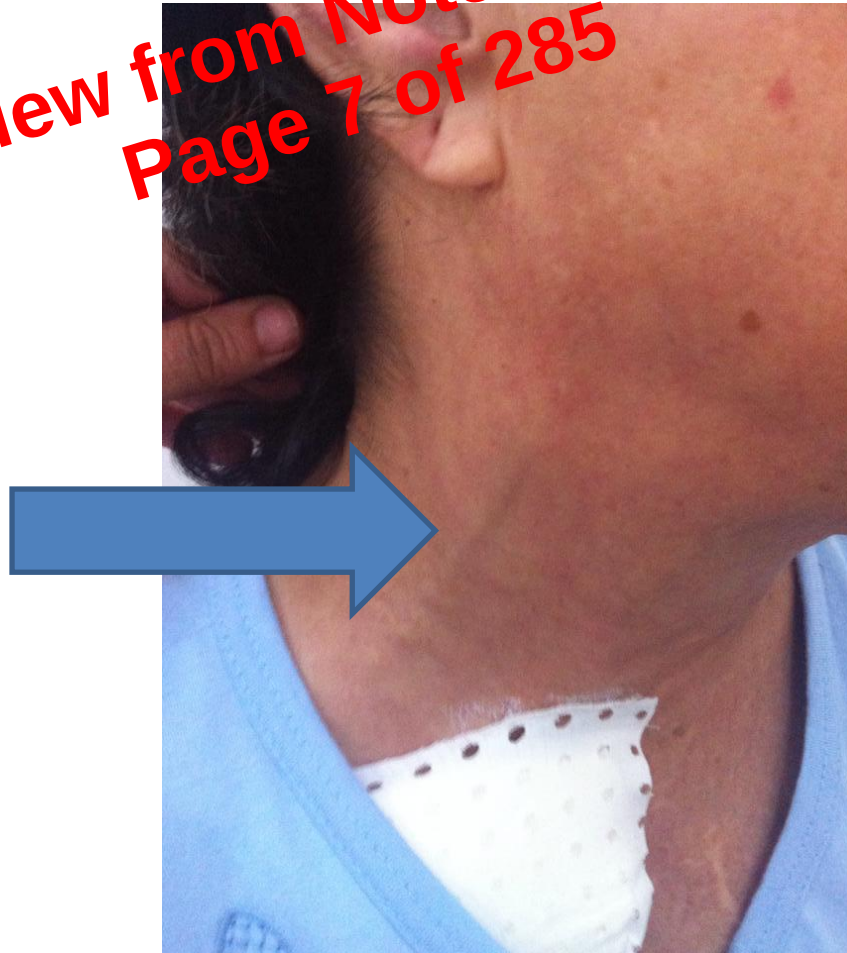

Circulation veineuse collatérale thoracique



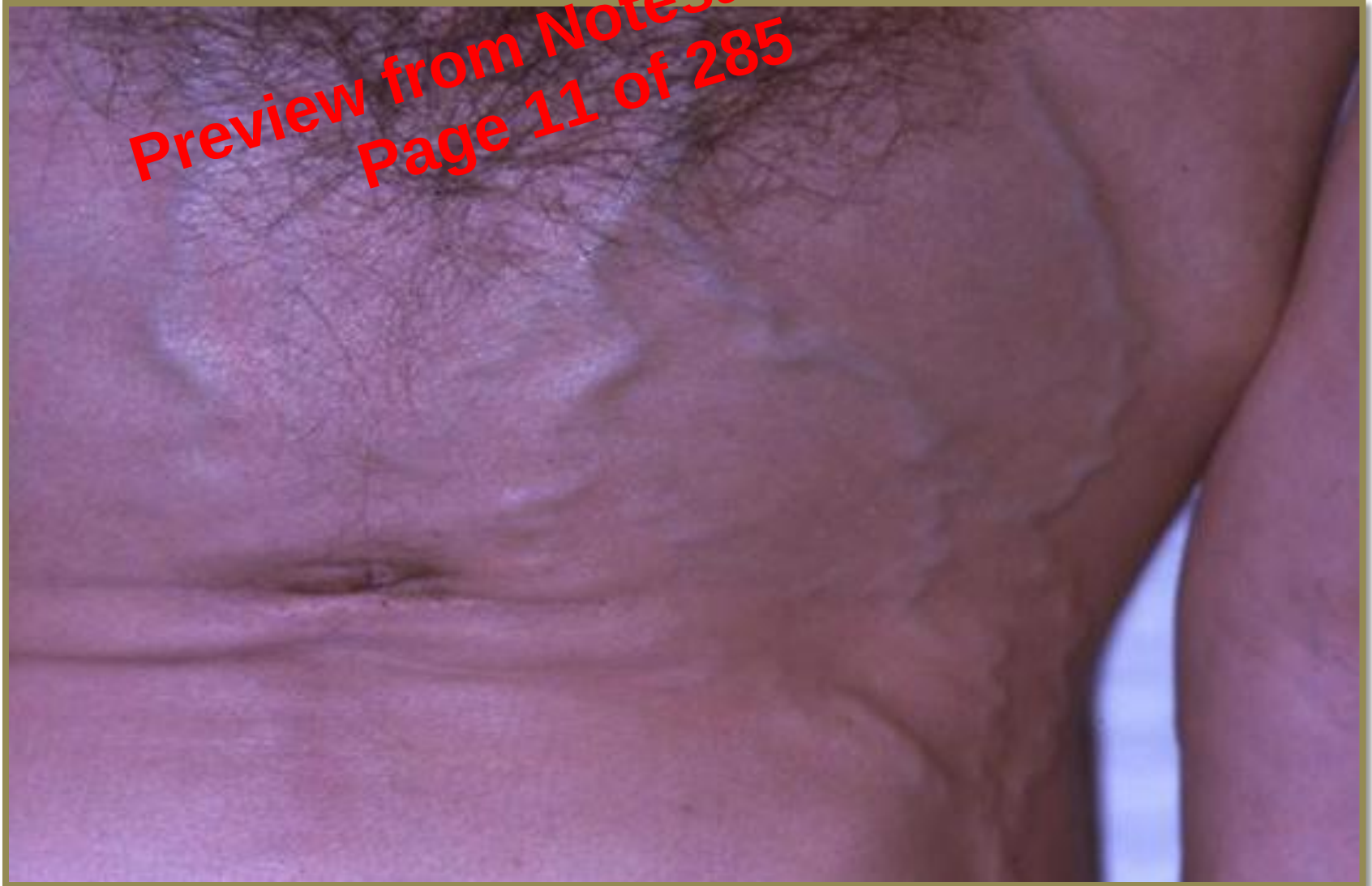

Hippocratism digital

Preview from Notesale.co.uk
Page 13 of 285



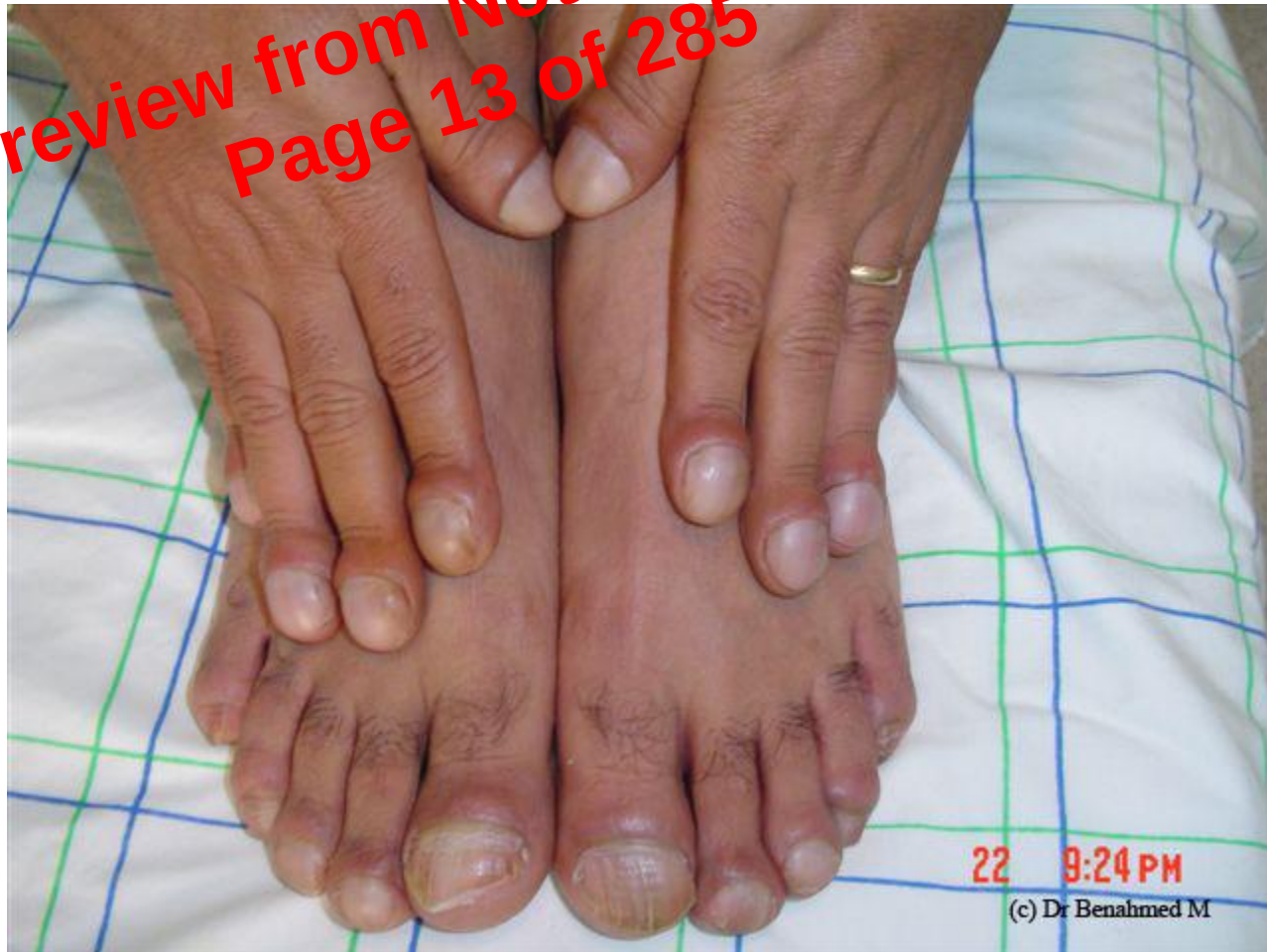

Cyanose des orteils

Preview from Notesale.co.uk
Page 20 of 285



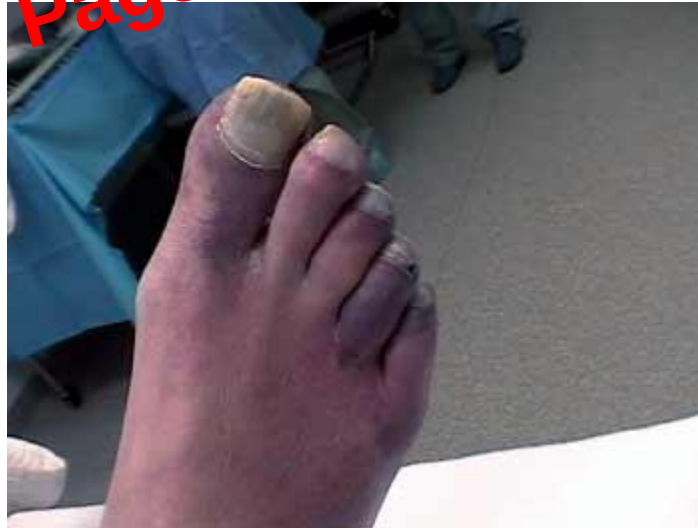

Éruption vésiculeuse, purpurique et nécrotique par endroit



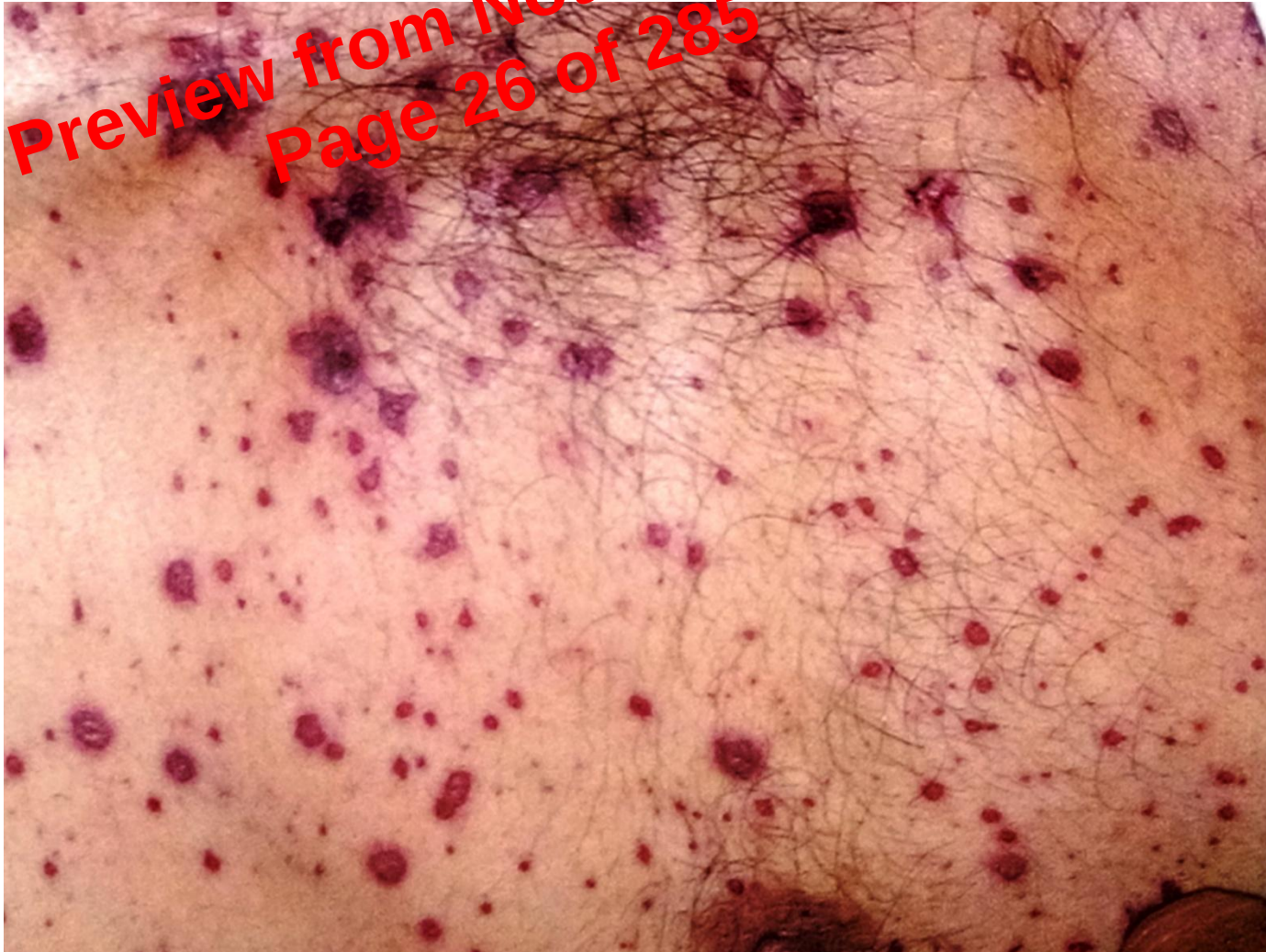

Maculo-papules érythémateuses punctiformes

Preview from Notesale.co.uk
Page 34 of 285



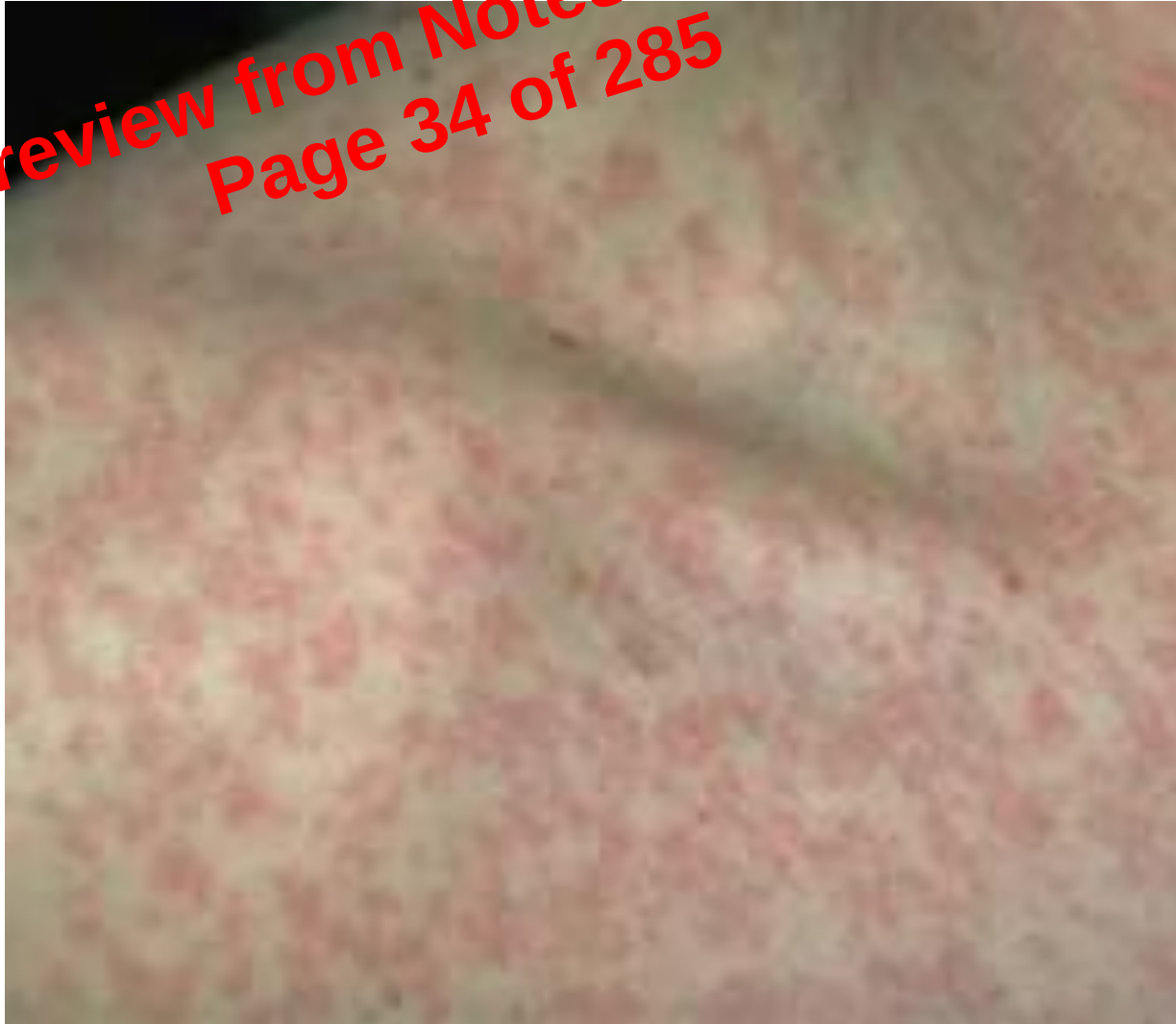

Langue framboisée

Preview from Notesale.co.uk
Page 38 of 285



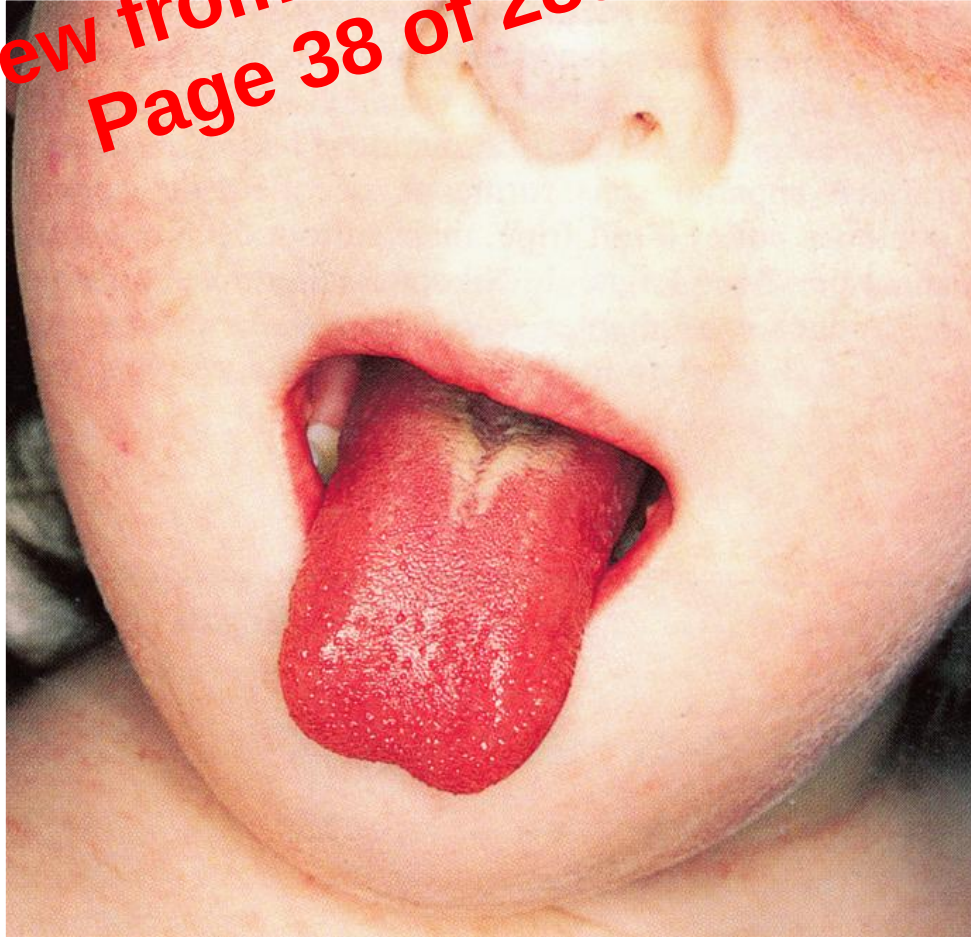

macules érythémateuses diffuses

Preview from Notesale.co.uk
Page 40 of 285



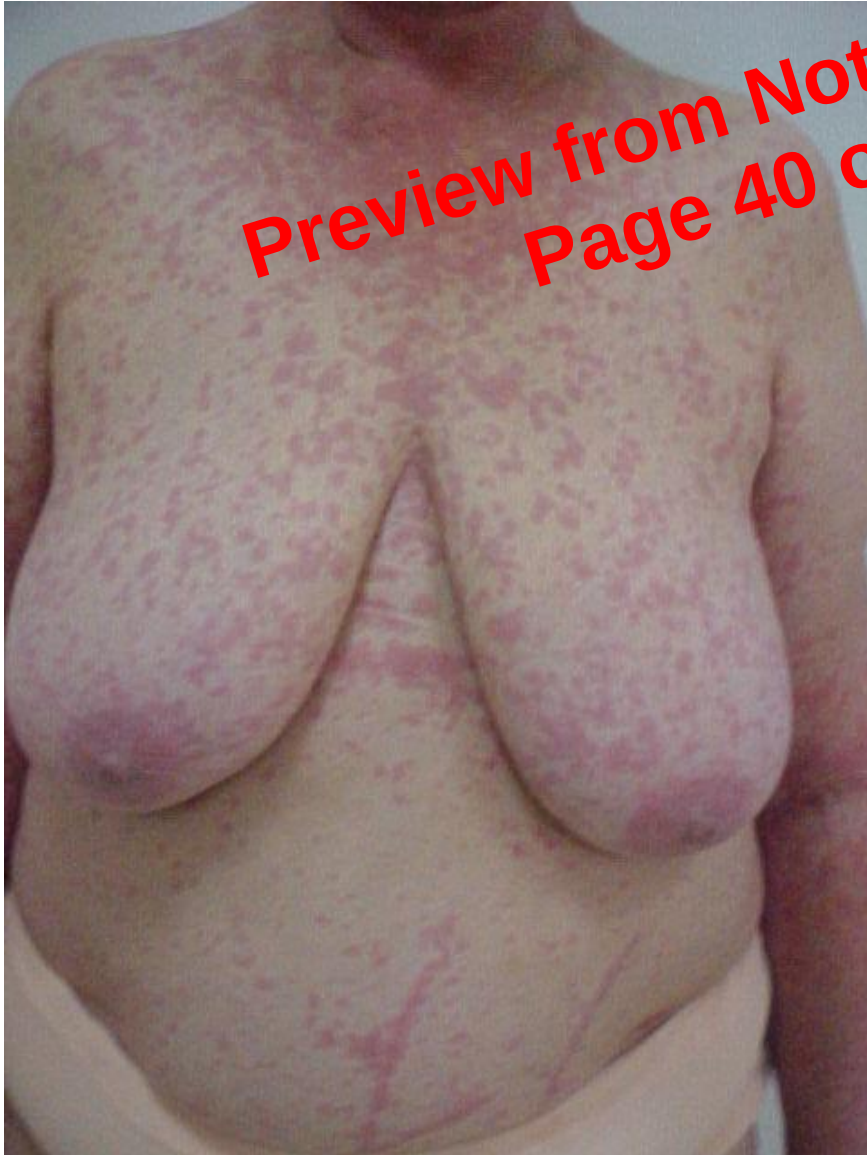

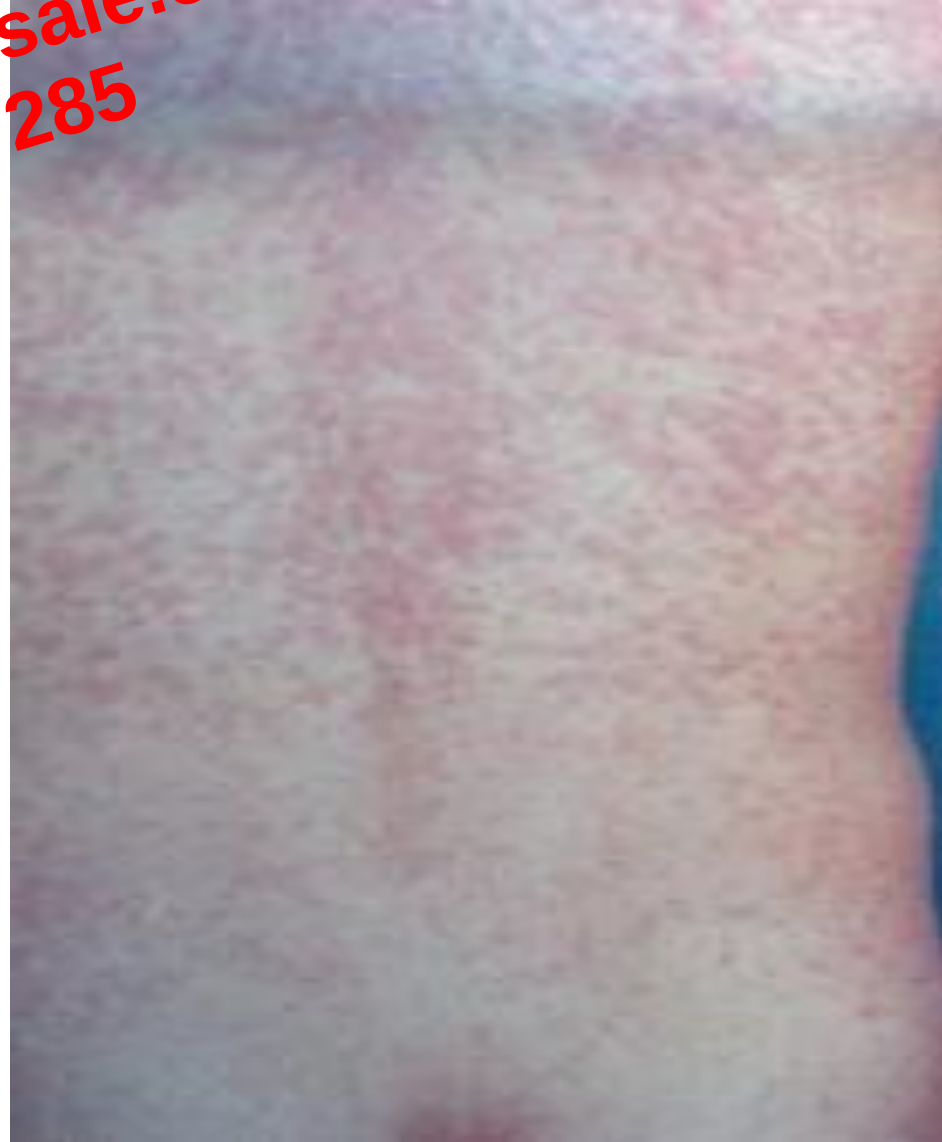

Macules pigmentées



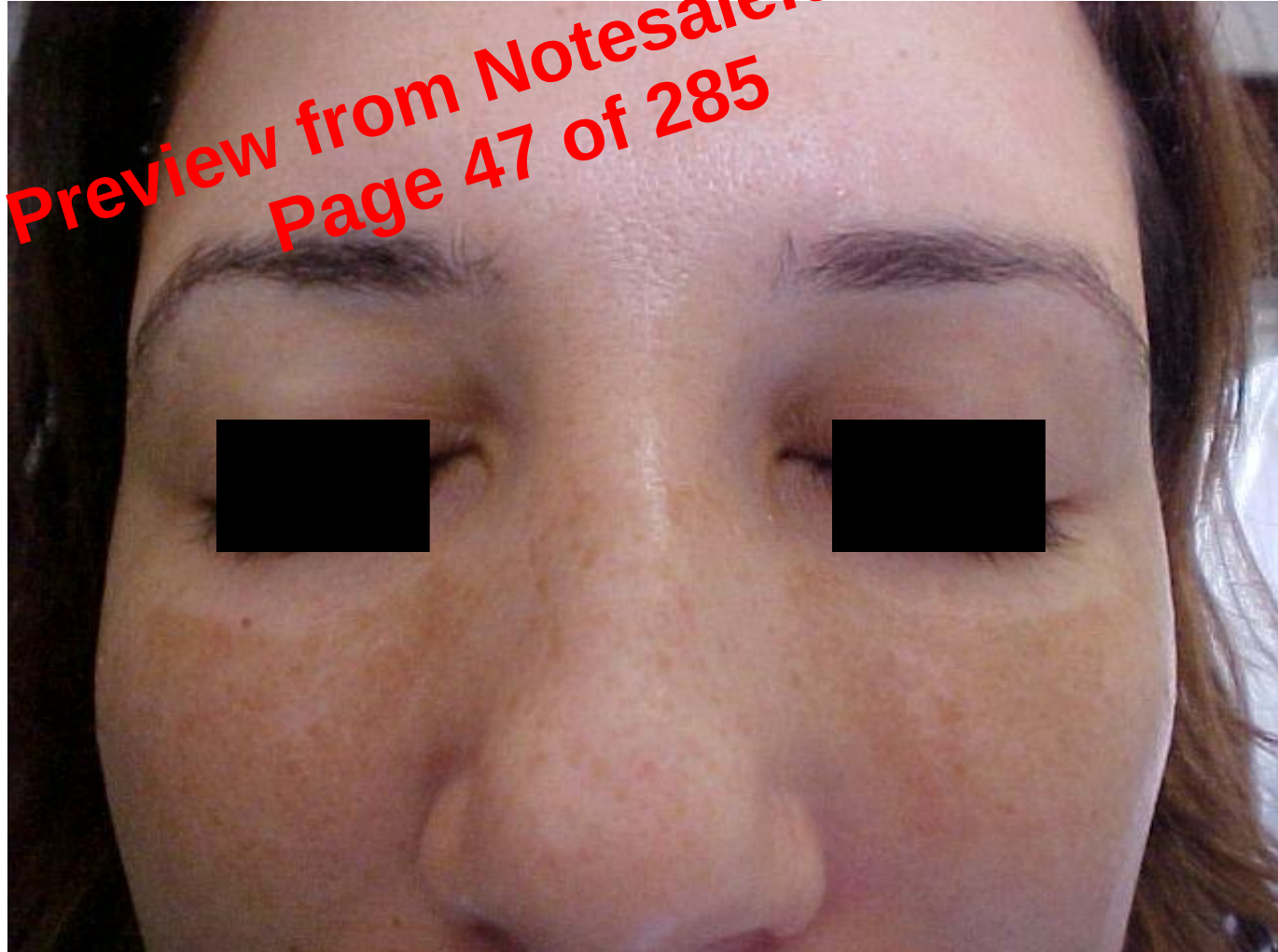

Mélasma

LA MACULE PURPURIQUE

Preview from Notesale.co.uk
Page 49 of 285



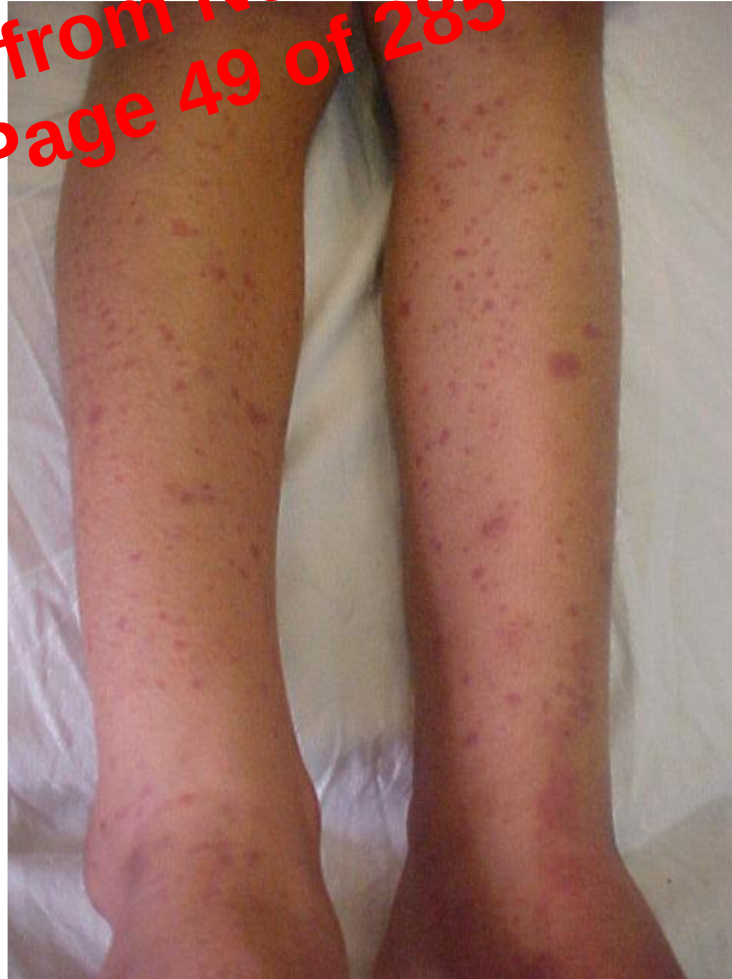

Eruption érythémato-papuleuse

Preview from Notesale.co.uk
Page 53 of 285

Urticaire



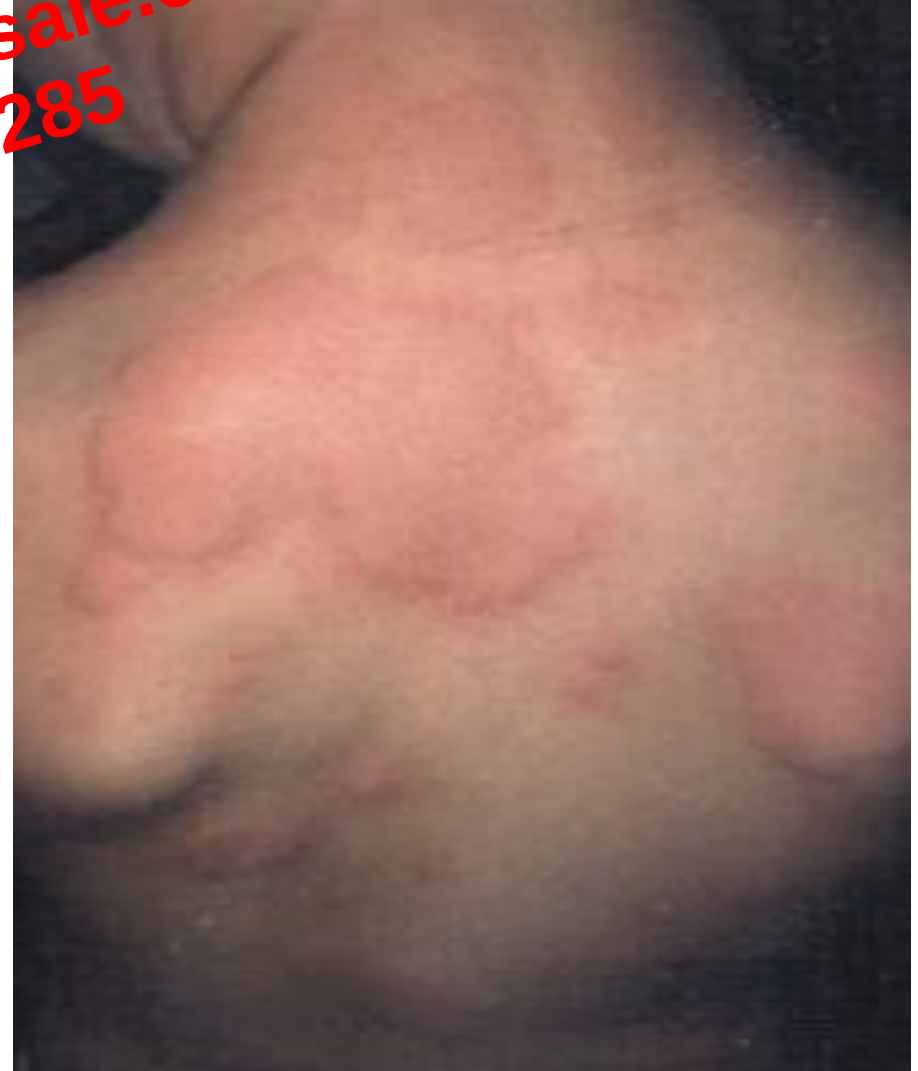

Eruption érythémato-vésiculeuse du membre supérieur



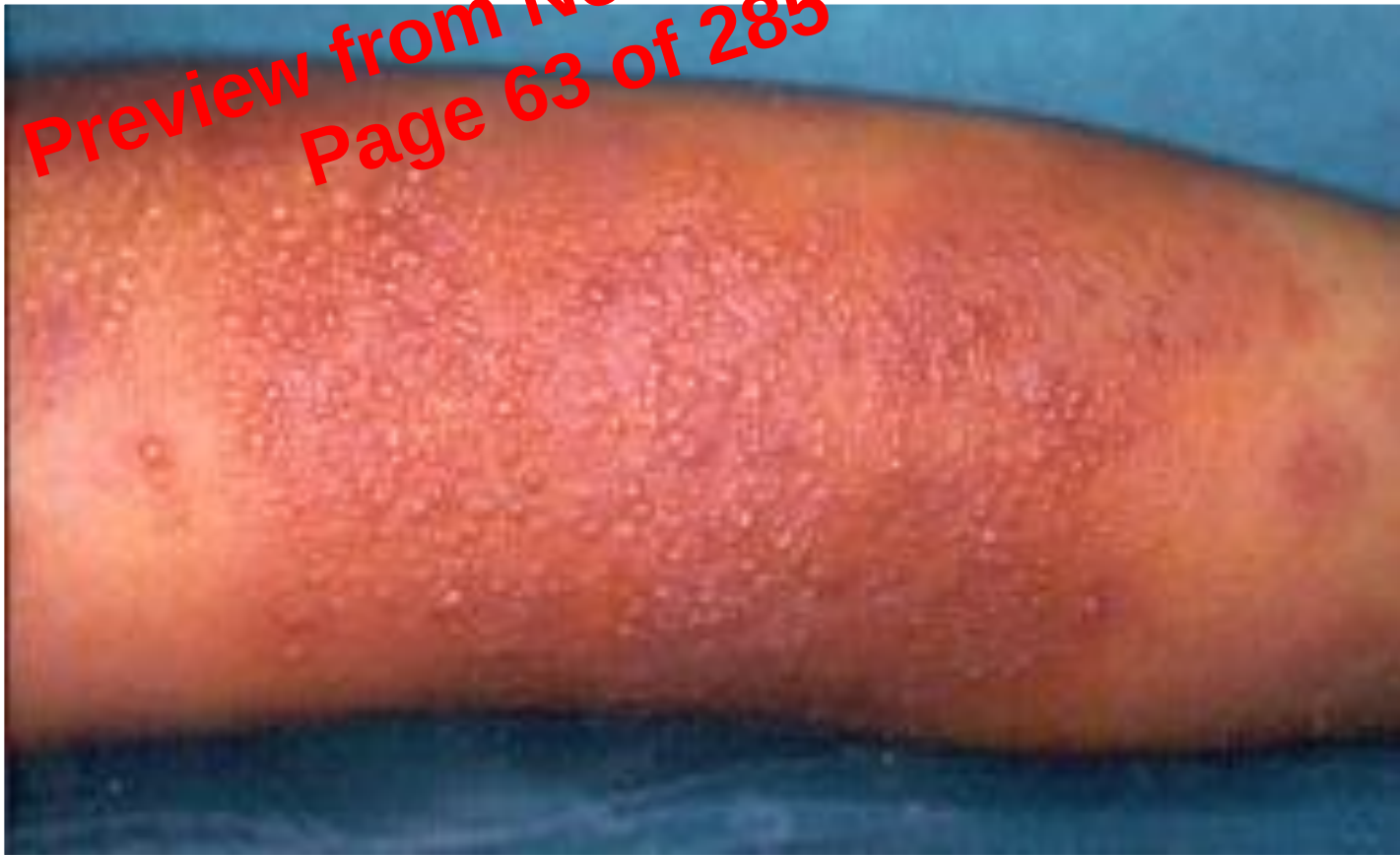

ECZEMA AIGÜE

Pustule non centrée par un poil

Preview from Notesale.co.uk
Page 68 of 285



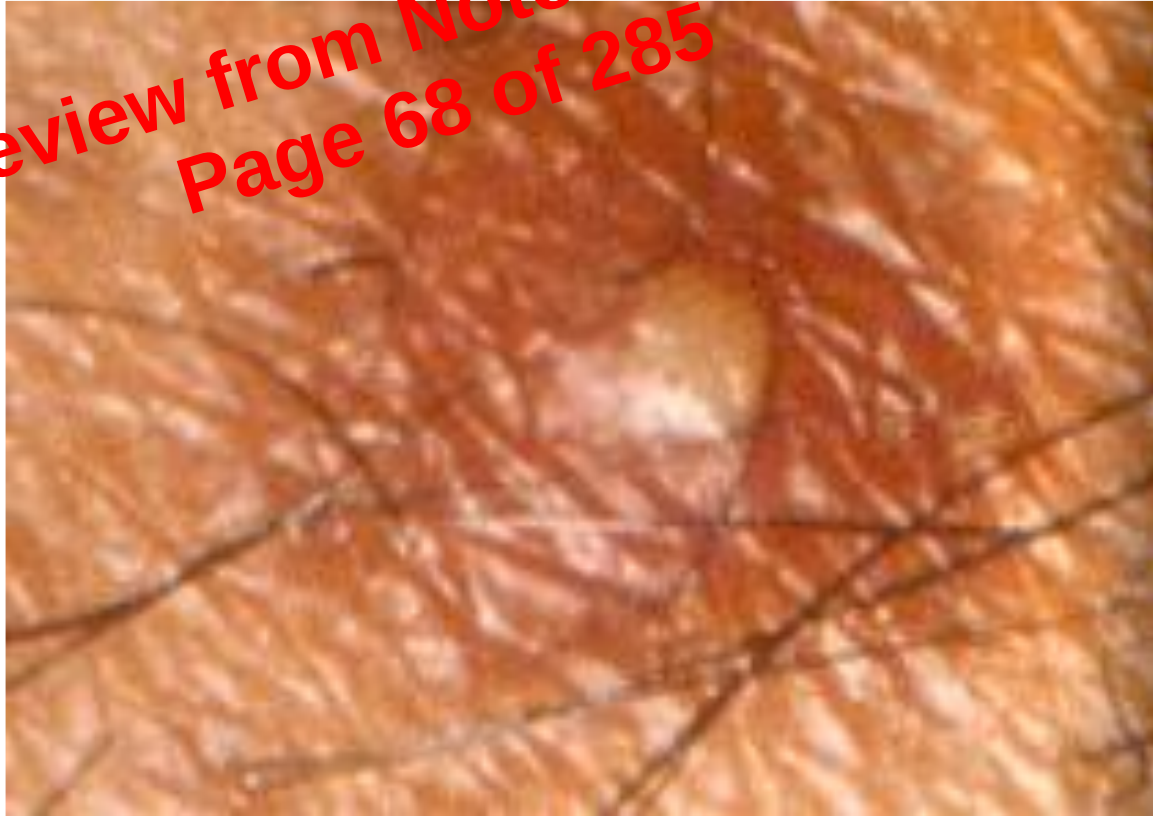

Pseudofolliculite (maladie de BEHCET)

ICHTYLOSE

Preview from Notesale.co.uk
Page 71 of 285



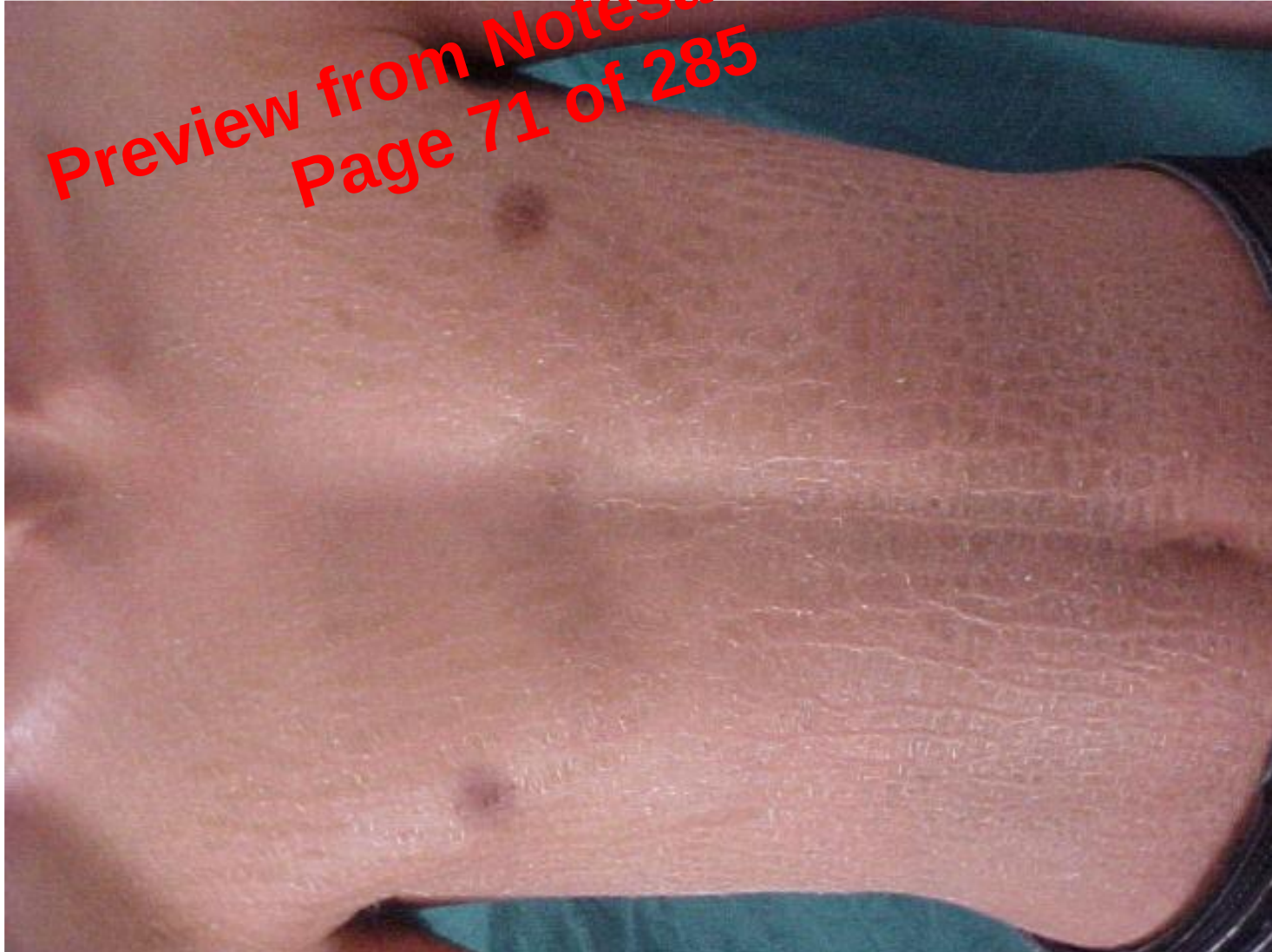

ICHTYOSE

Preview from Notesale.co.uk
Page 72 of 285



L'ATROPHIE

Preview from Notesale.co.uk
Page 74 of 285



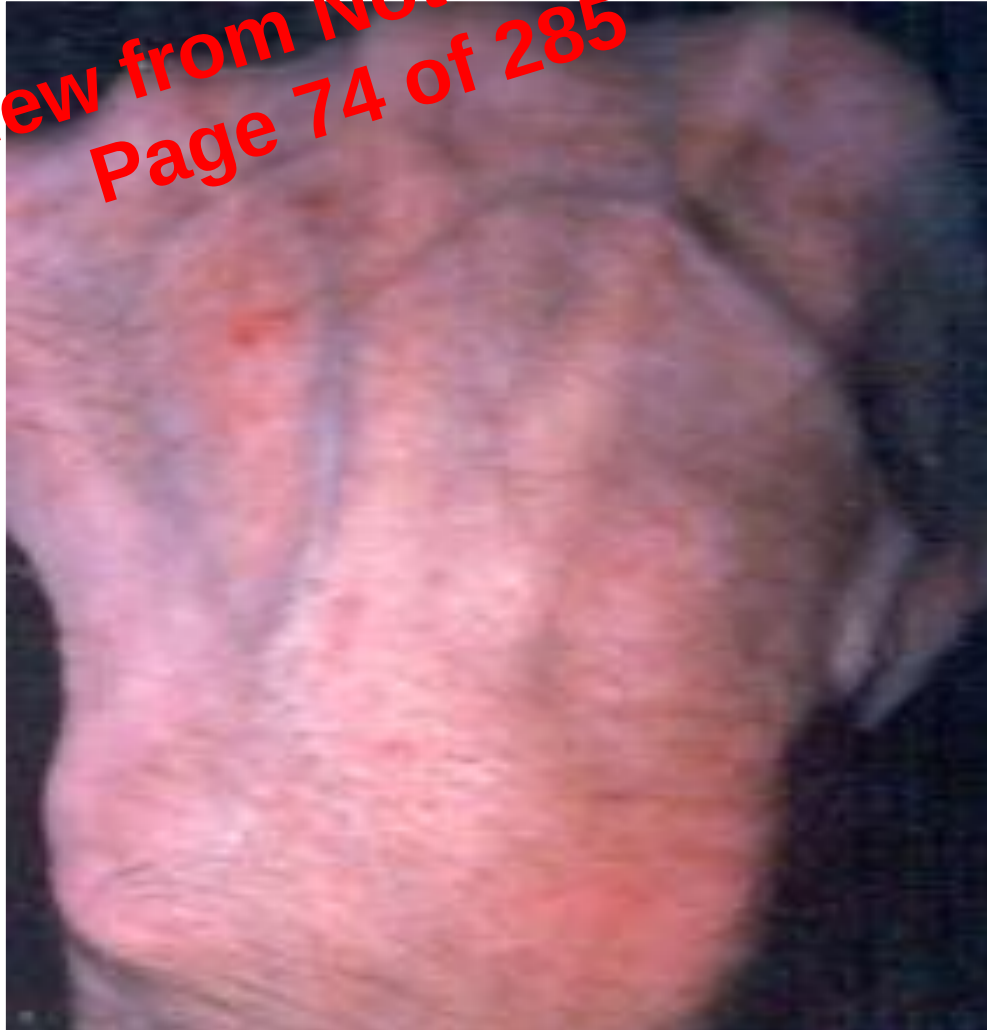

UN DERMAGRAPHISME

Preview from Notesale.co.uk
Page 87 of 285



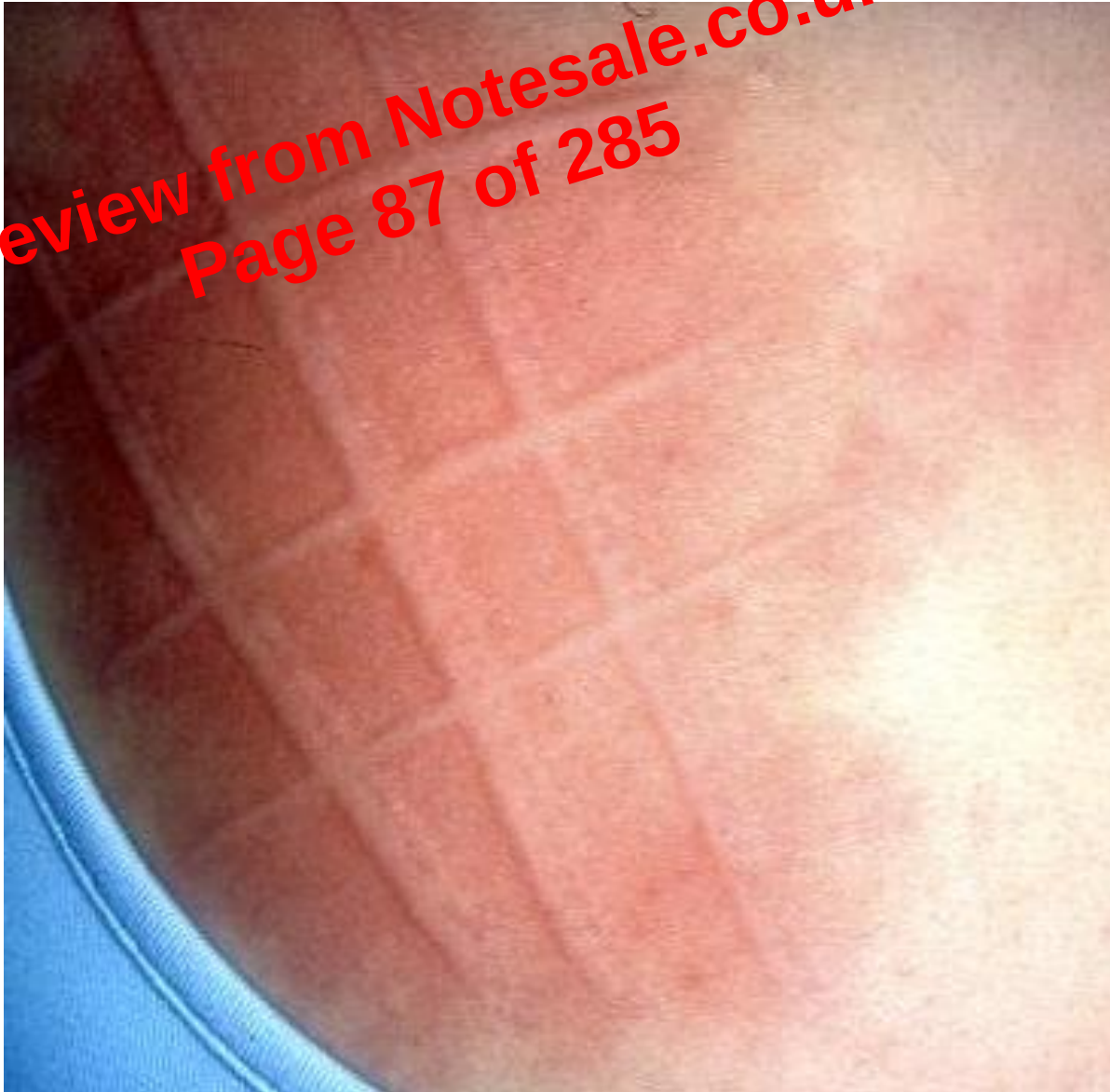

MARBRURES

Preview from Notesale.co.uk
Page 92 of 285



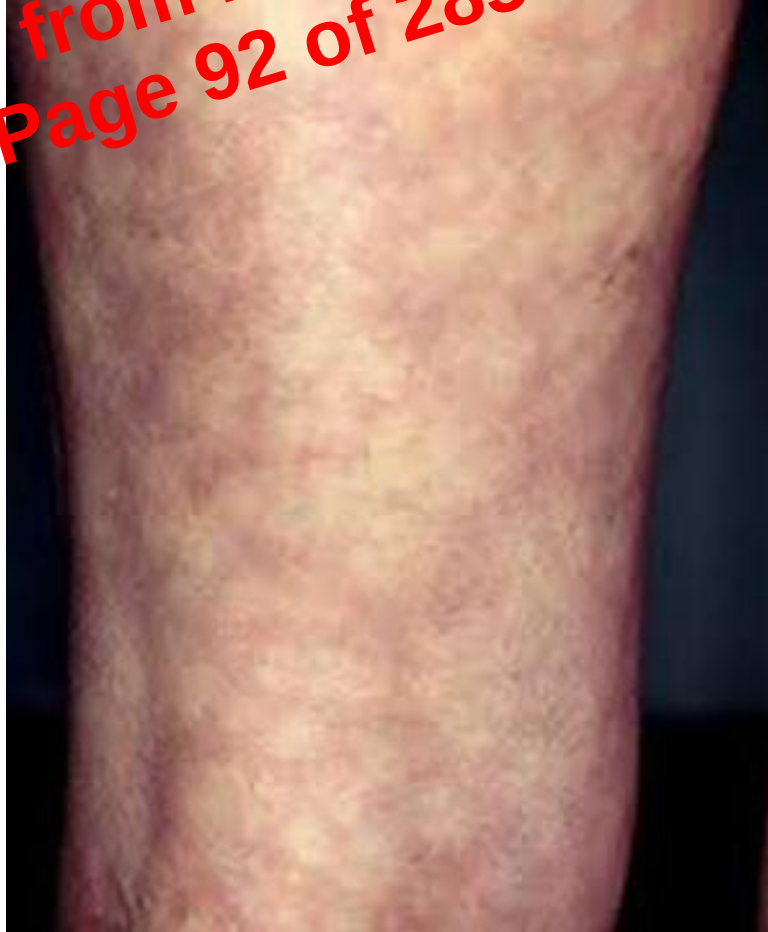

Ecchymoses

Preview from Notesale.co.uk
Page 99 of 285



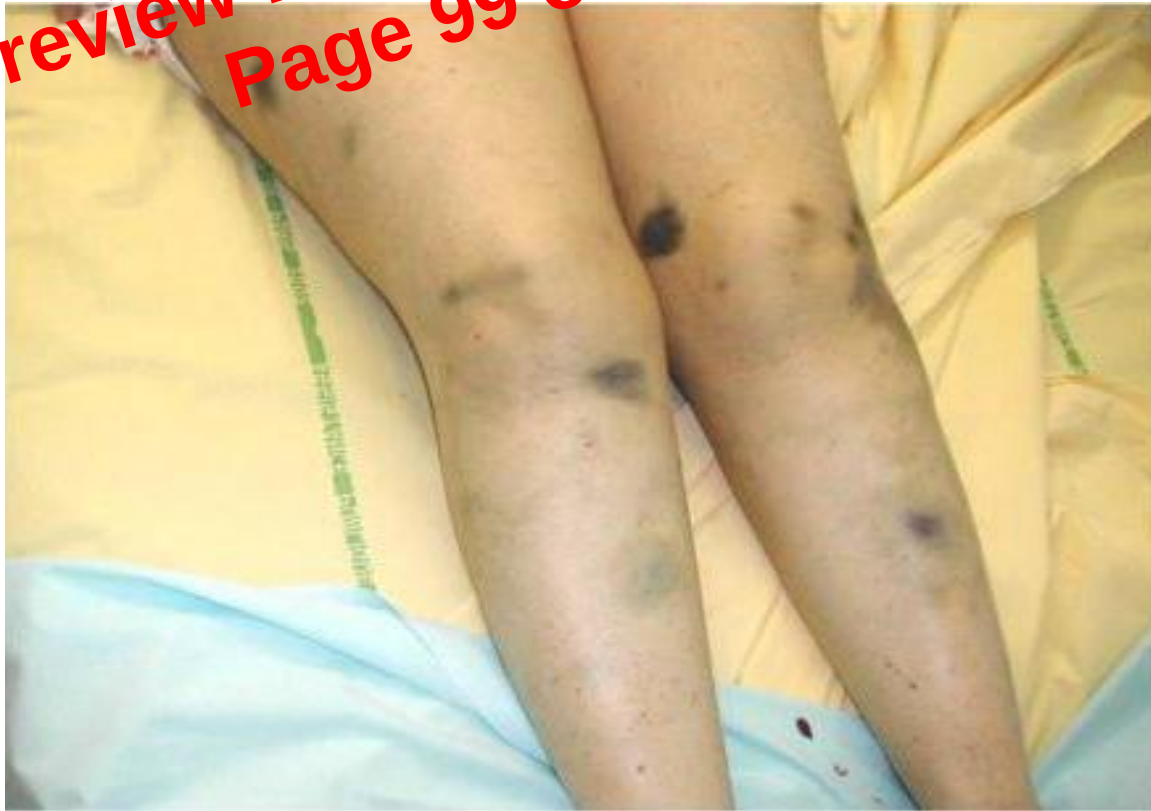

Purpura

Preview from Notesale.co.uk
Page 107 of 285



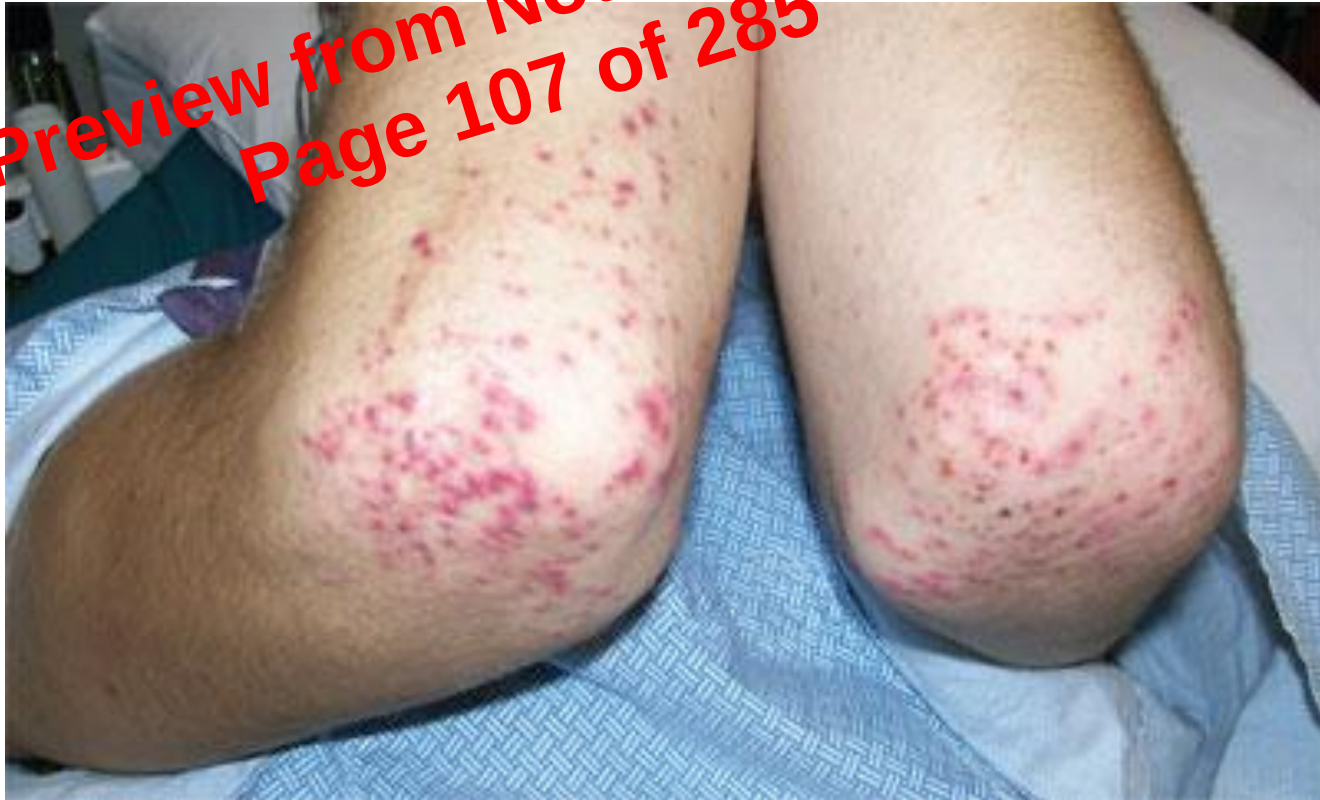

Purpura

Preview from Notesale.co.uk
Page 108 of 285



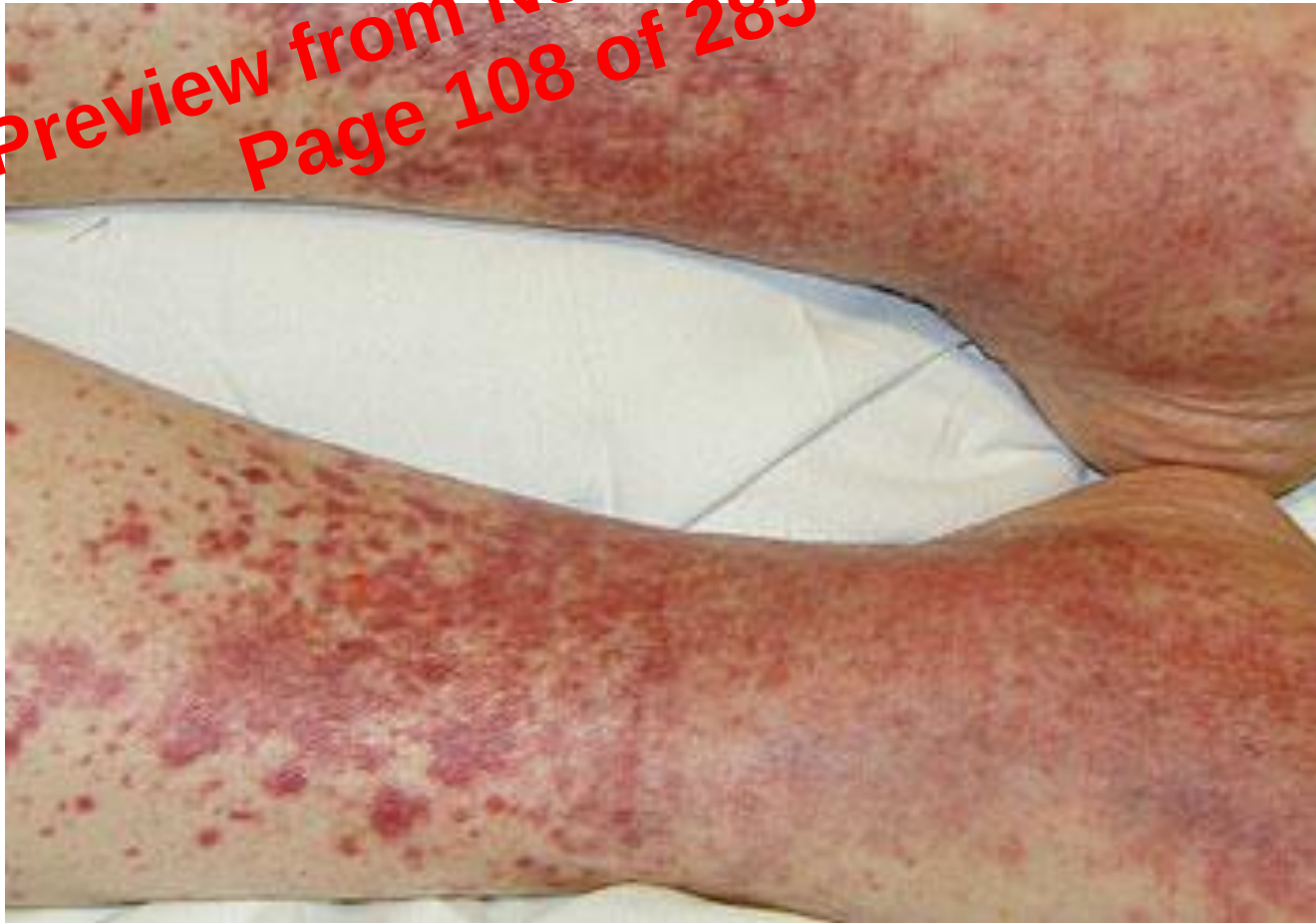

Ictère cutanéomuqueux



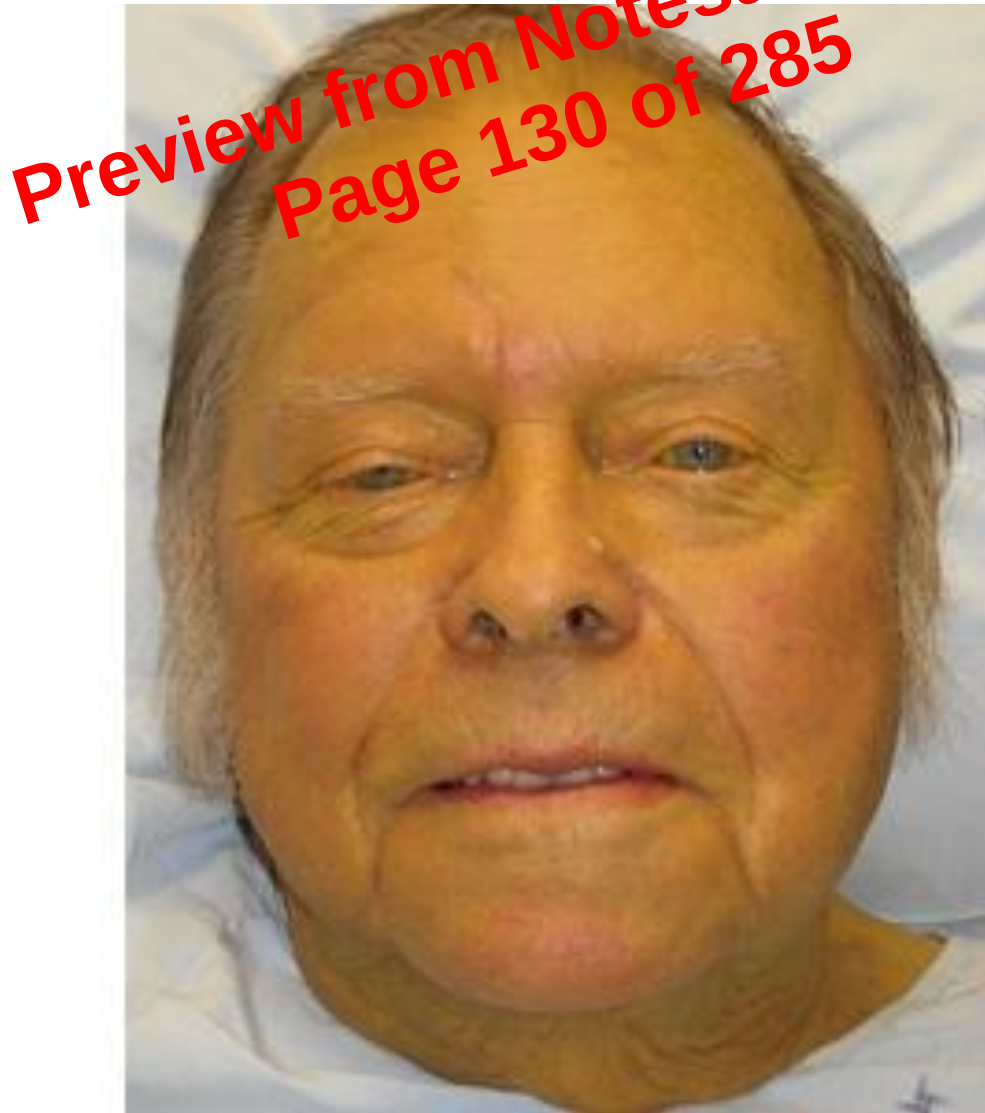

Ictère conjonctival

Preview from Notesale.co.uk
Page 132 of 285



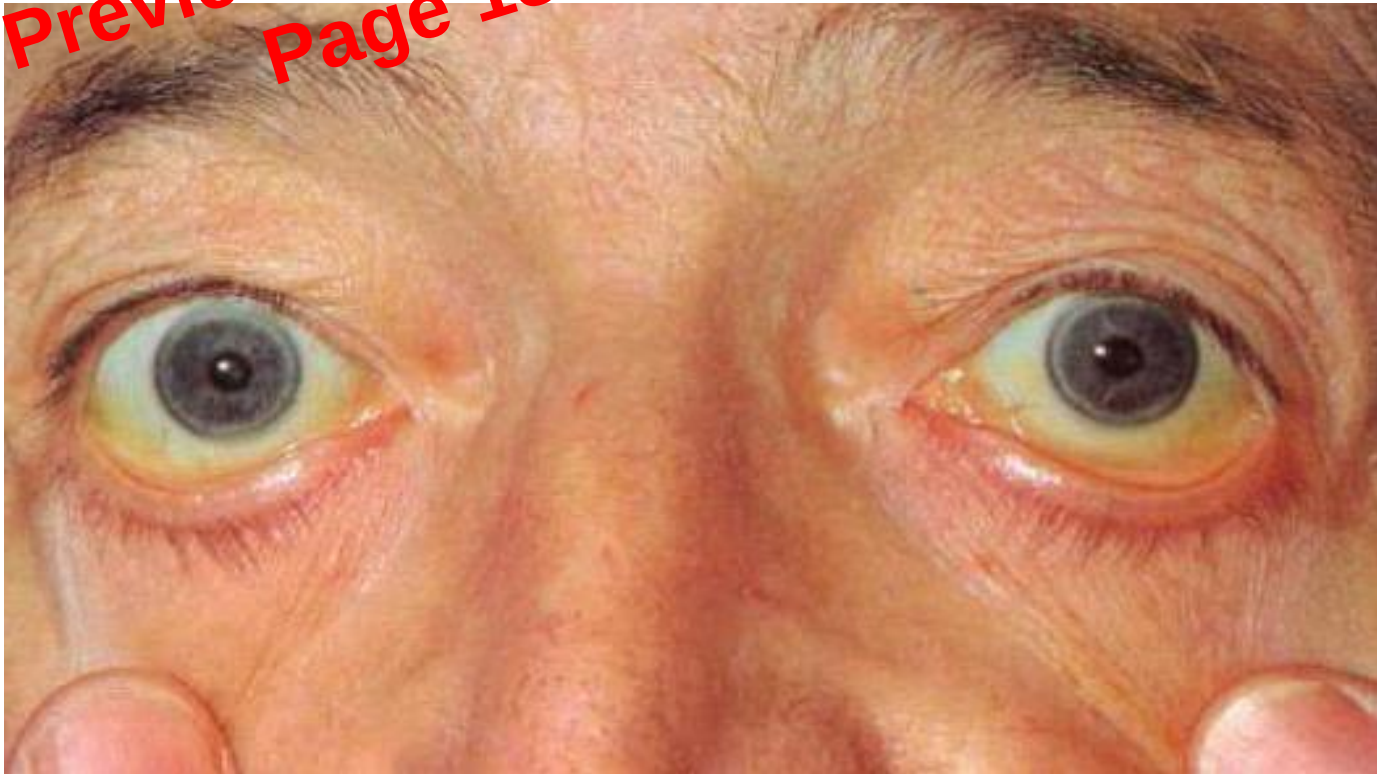

Ascite

Preview from Notesale.co.uk
Page 133 of 285



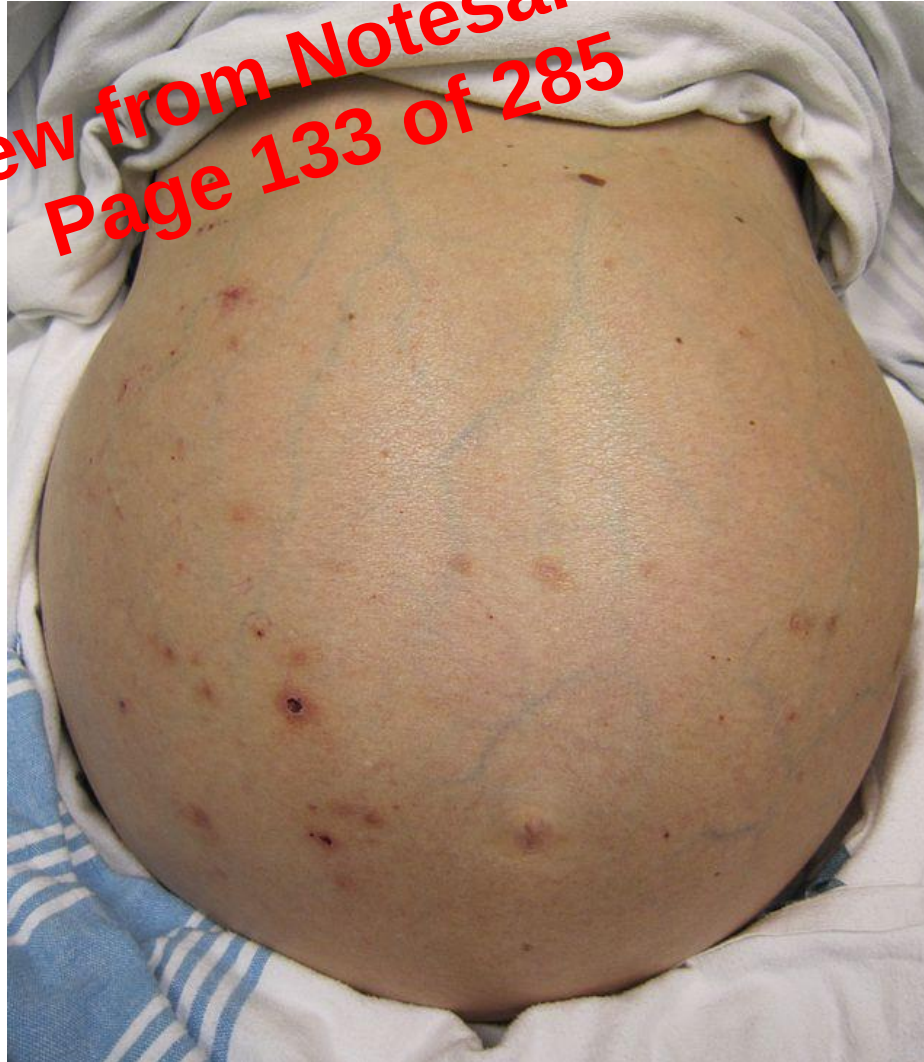

Angiome stellaire

Preview from Notesale.co.uk
Page 137 of 285



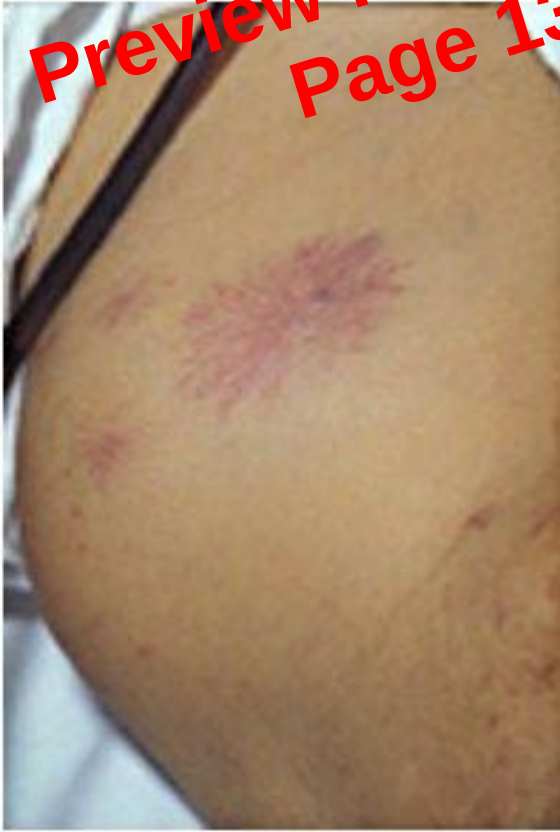

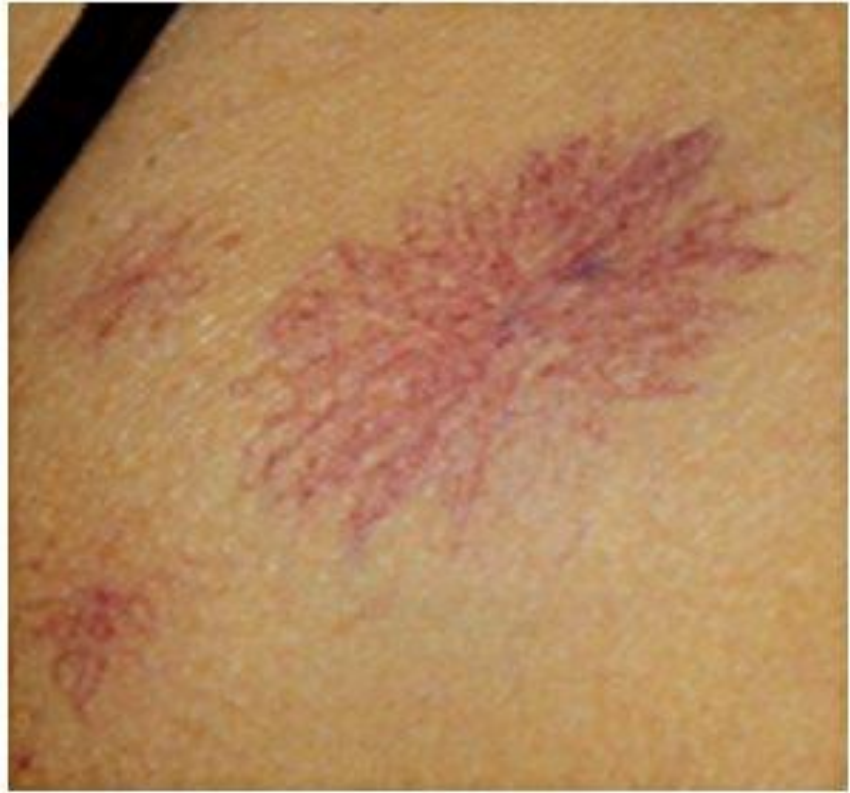

Tuméfaction scrotale gauche

Preview from Notesale.co.uk
Page 140 of 285



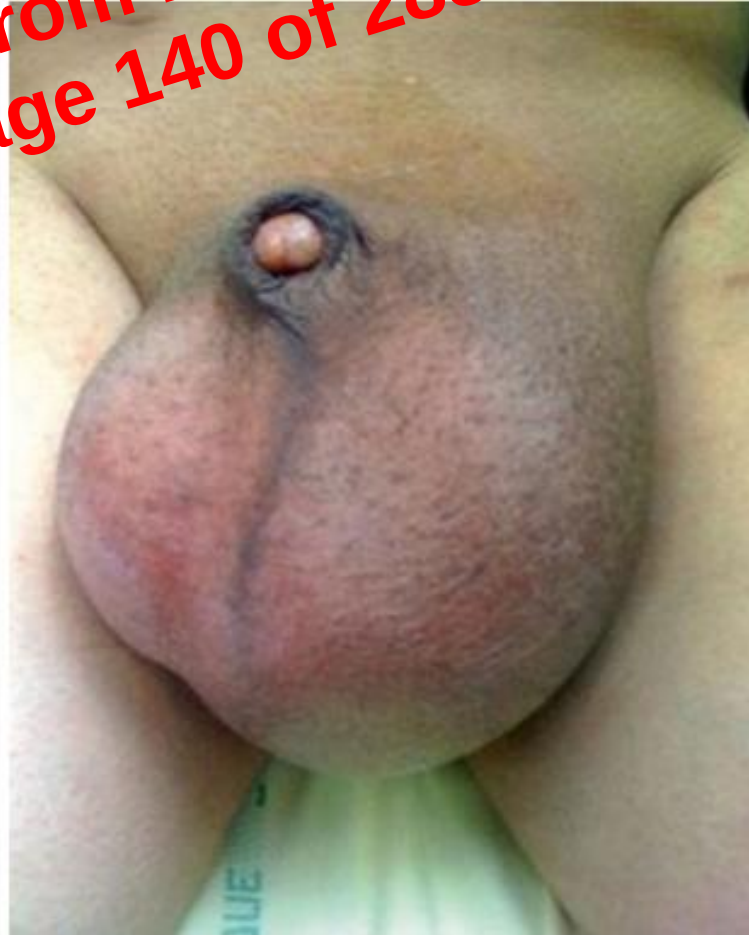

Œdème péri orbitaire bilatéral



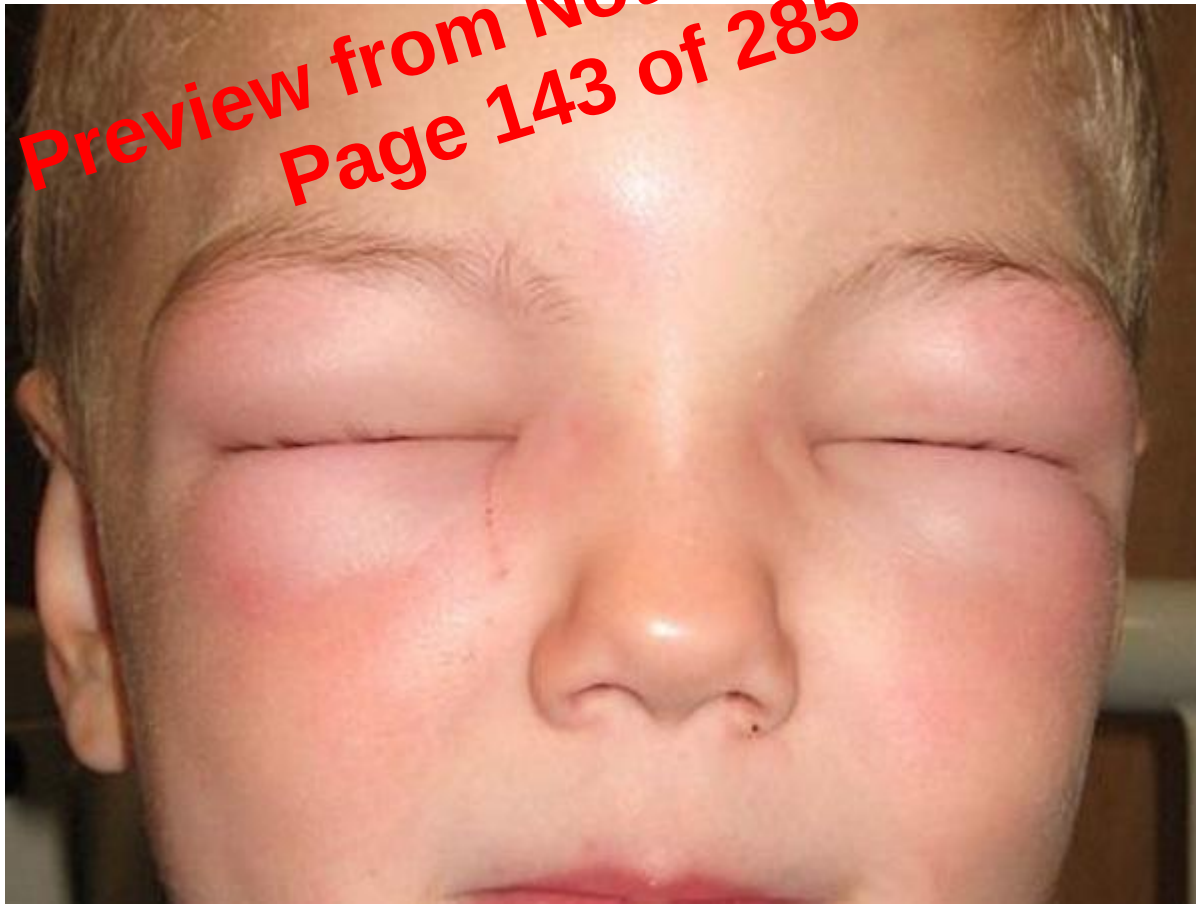

Œdème péri orbitaire gauche

Preview from Notesale.co.uk
Page 144 of 285



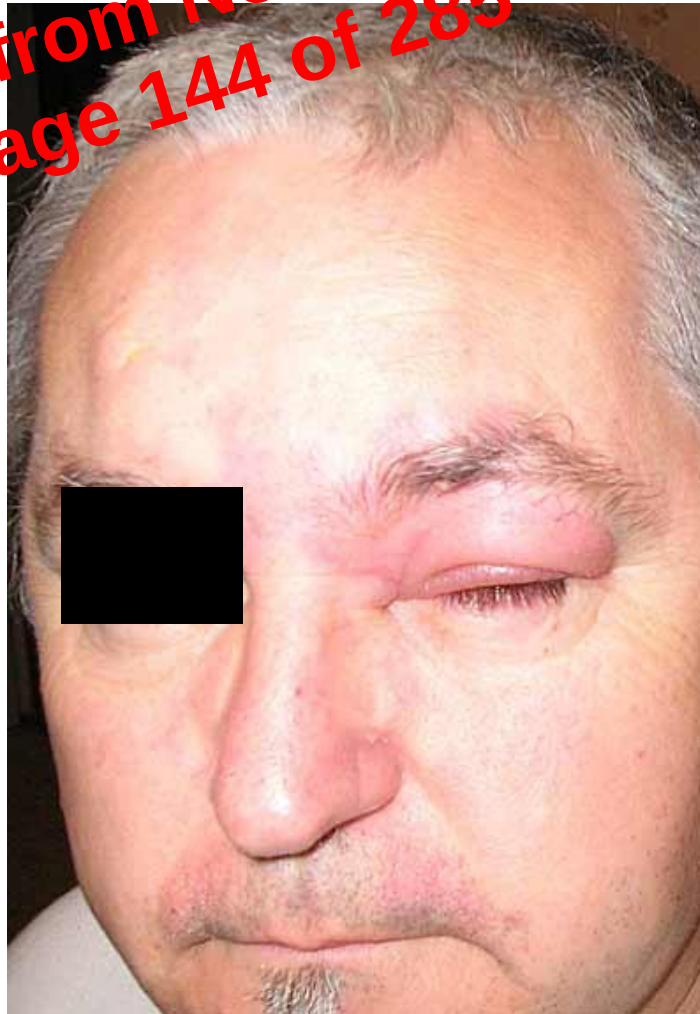

Œdème de la paupière supérieure gauche

Preview from Notesale.co.uk
Page 145 of 285





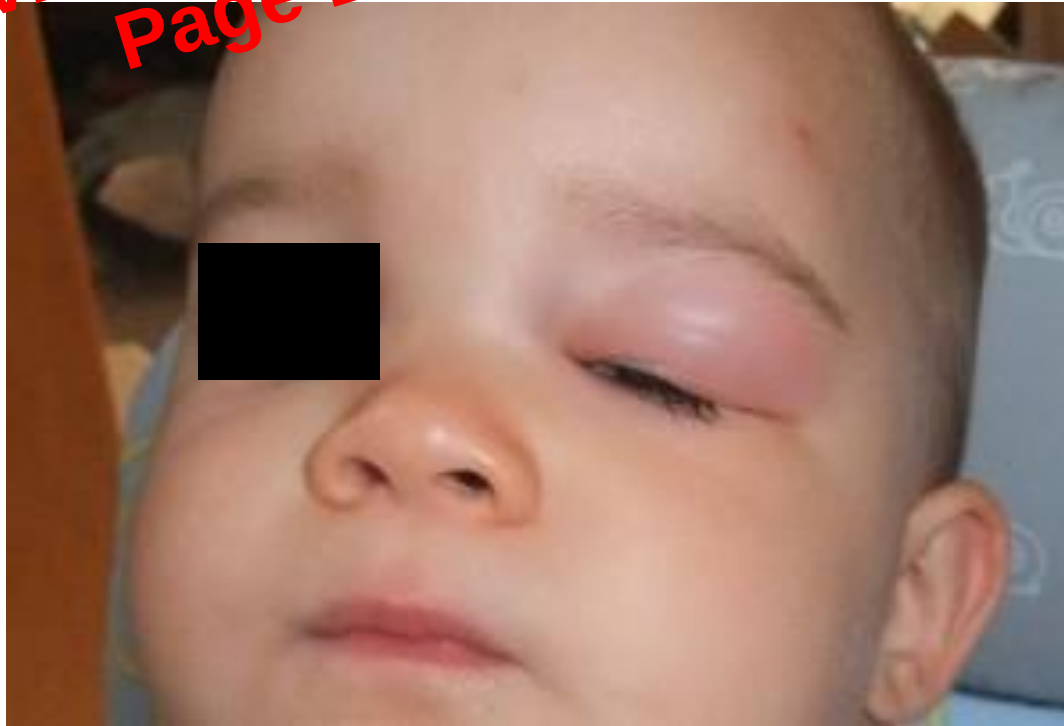

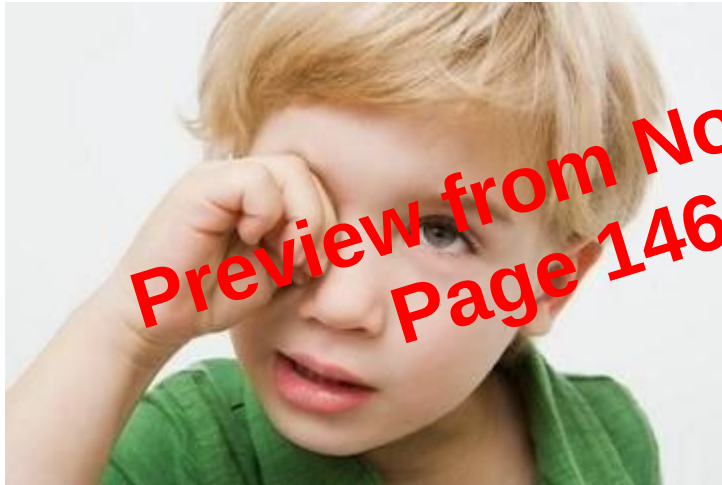

Preview from Notesale.co.uk
Page 146 of 285

Prurit

Chalazion

Preview from Notesale.co.uk
Page 155 of 285



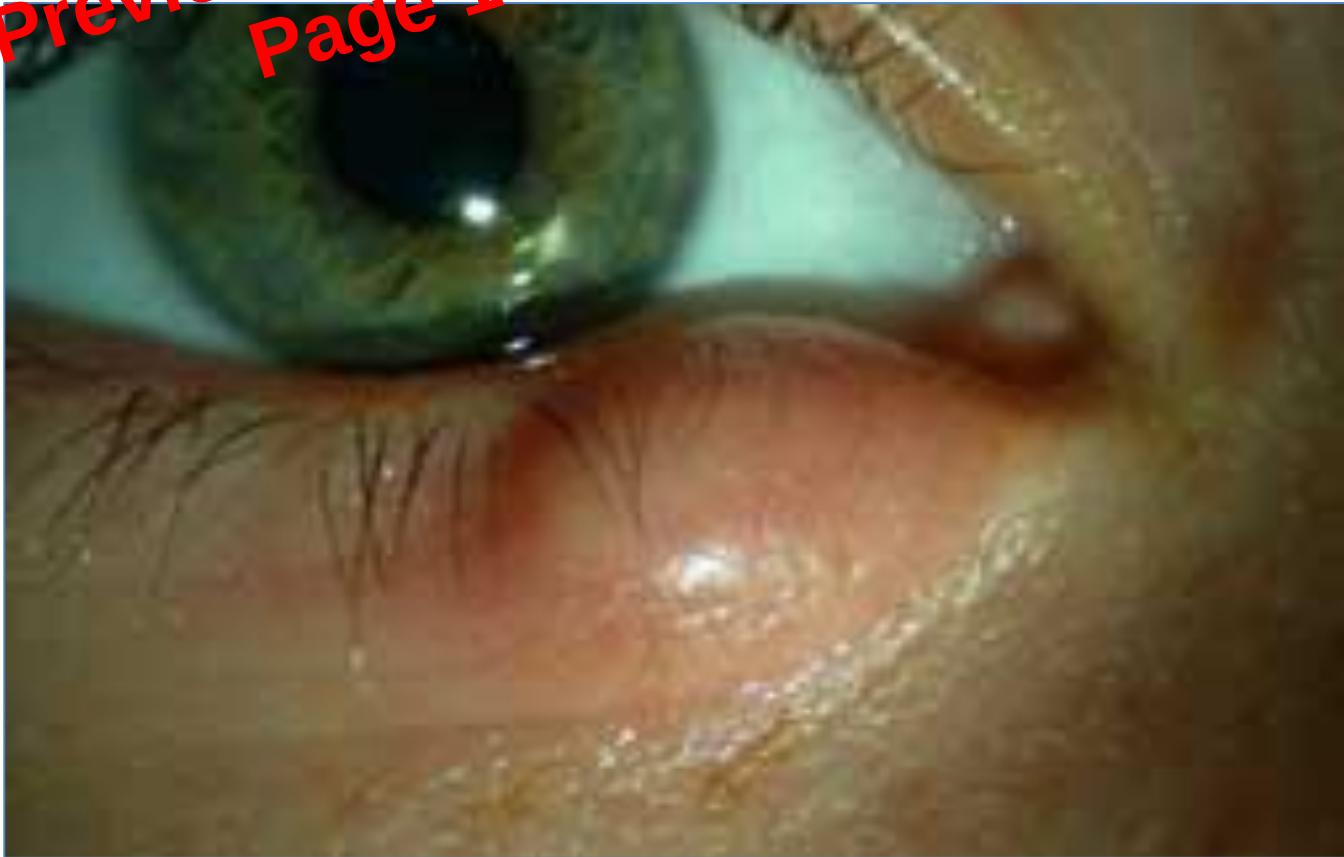

Hémorragie sous conjonctivale

Preview from Notesale.co.uk
Page 158 of 285



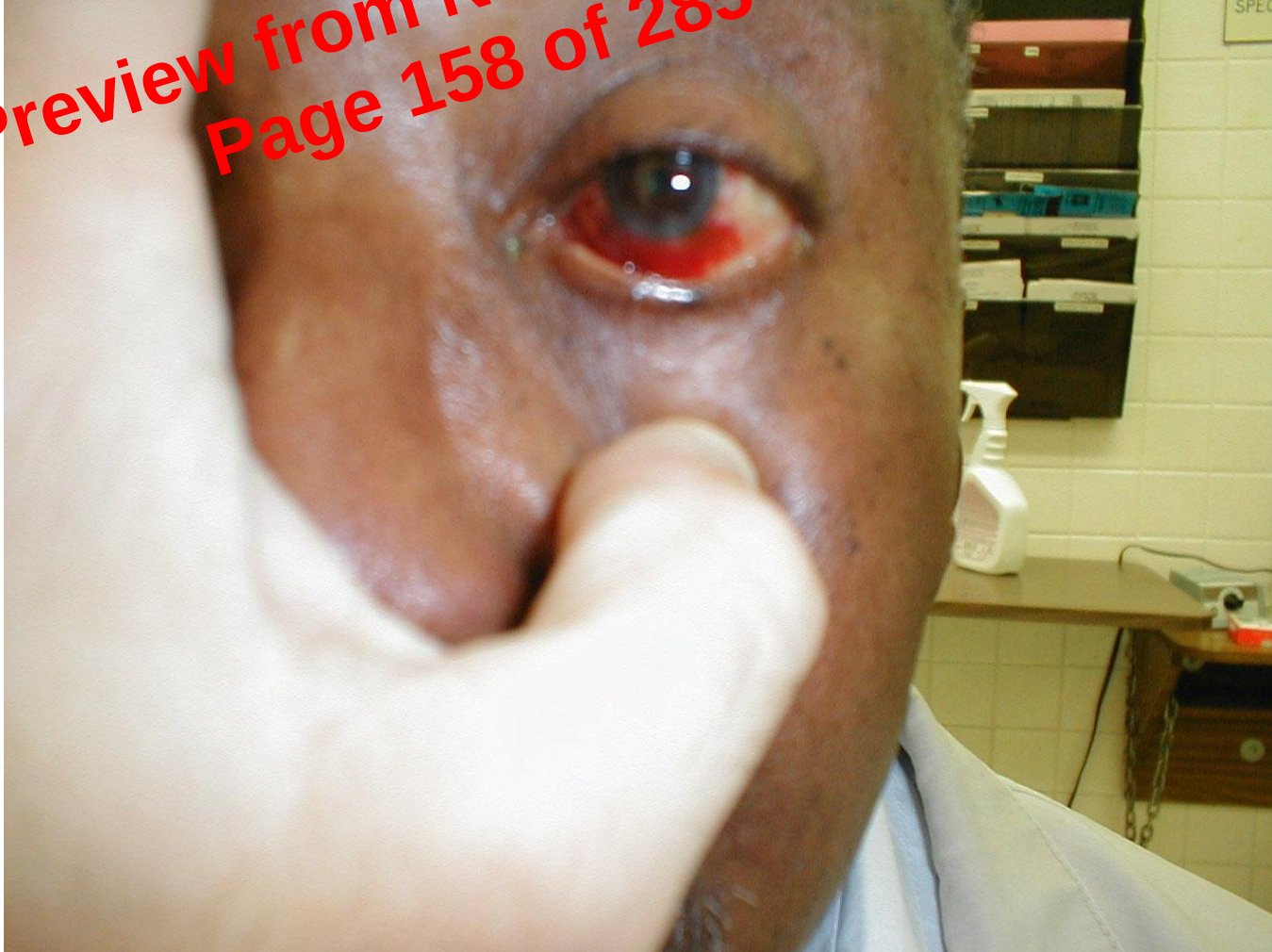

Preview from Notesale.co.uk
Page 167 of 285



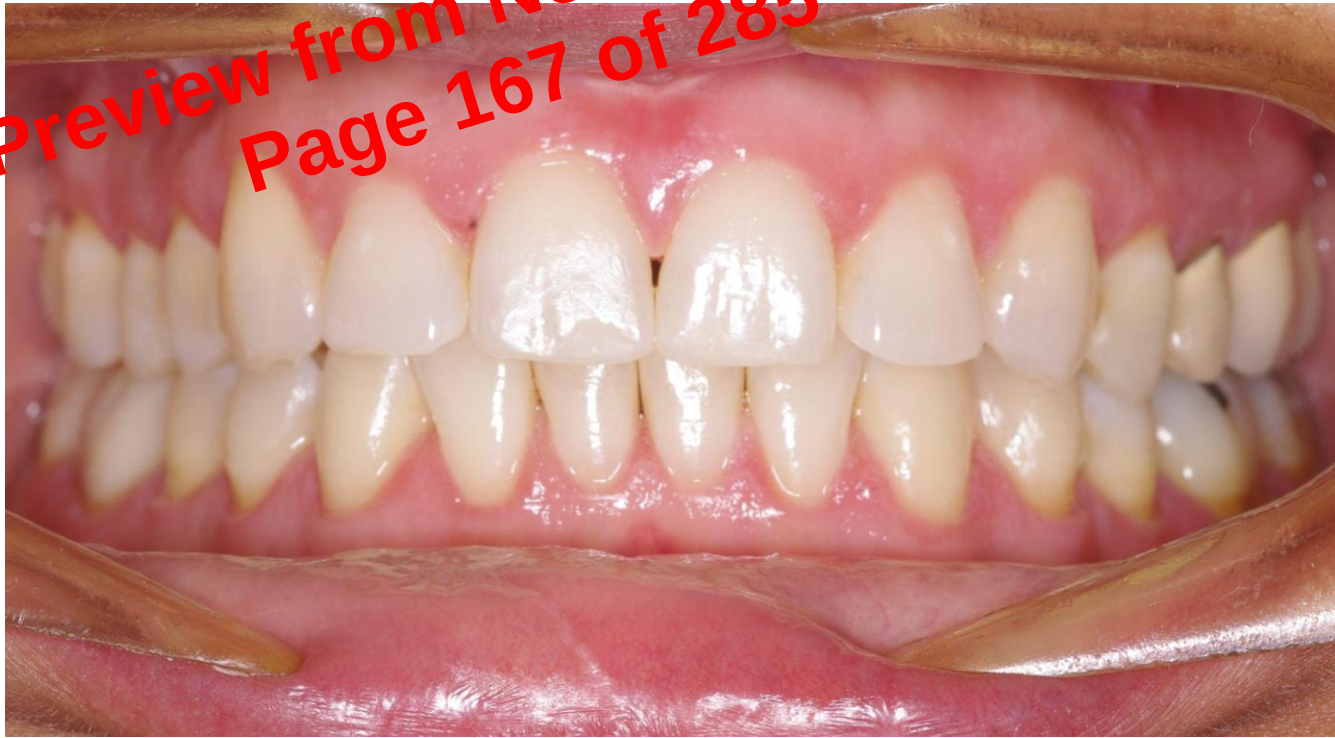

Hypertrophie gingivale

Preview from Notesale.co.uk
Page 168 of 285

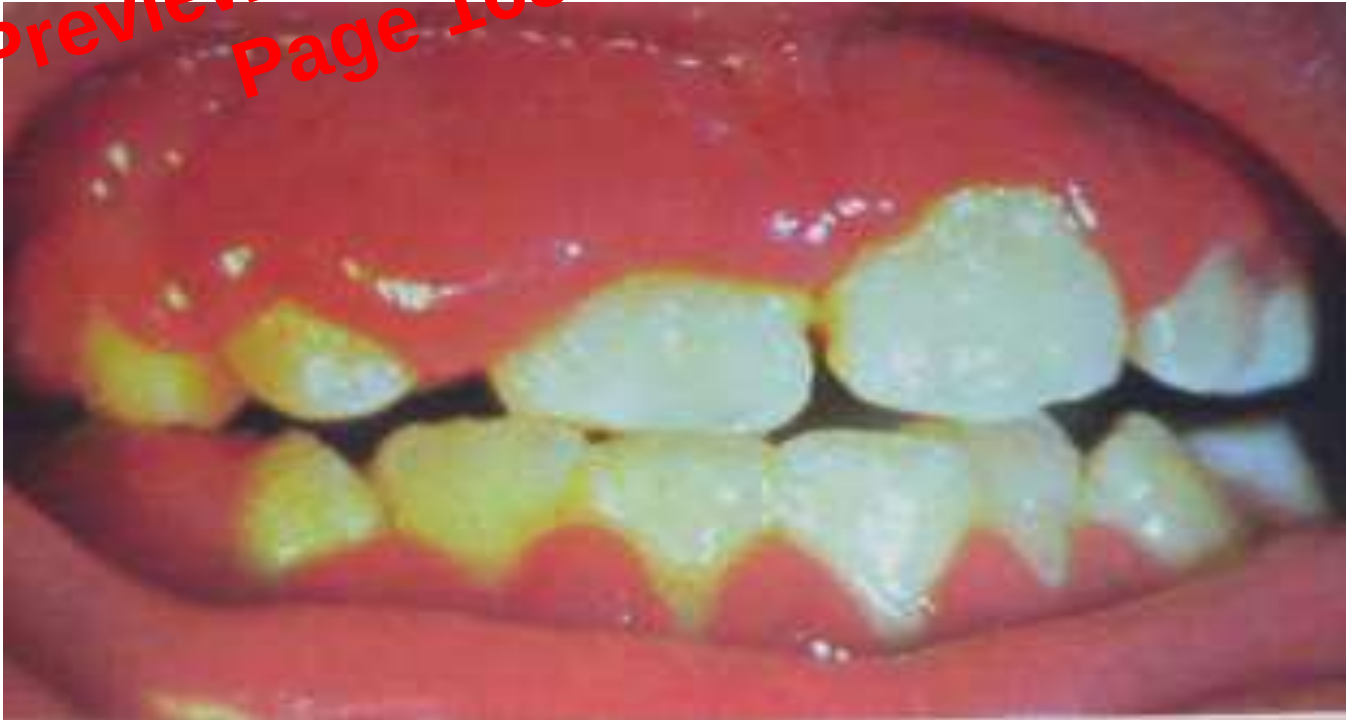

Hypertrophie gingivale

Preview from Notesale.co.uk
Page 170 of 285



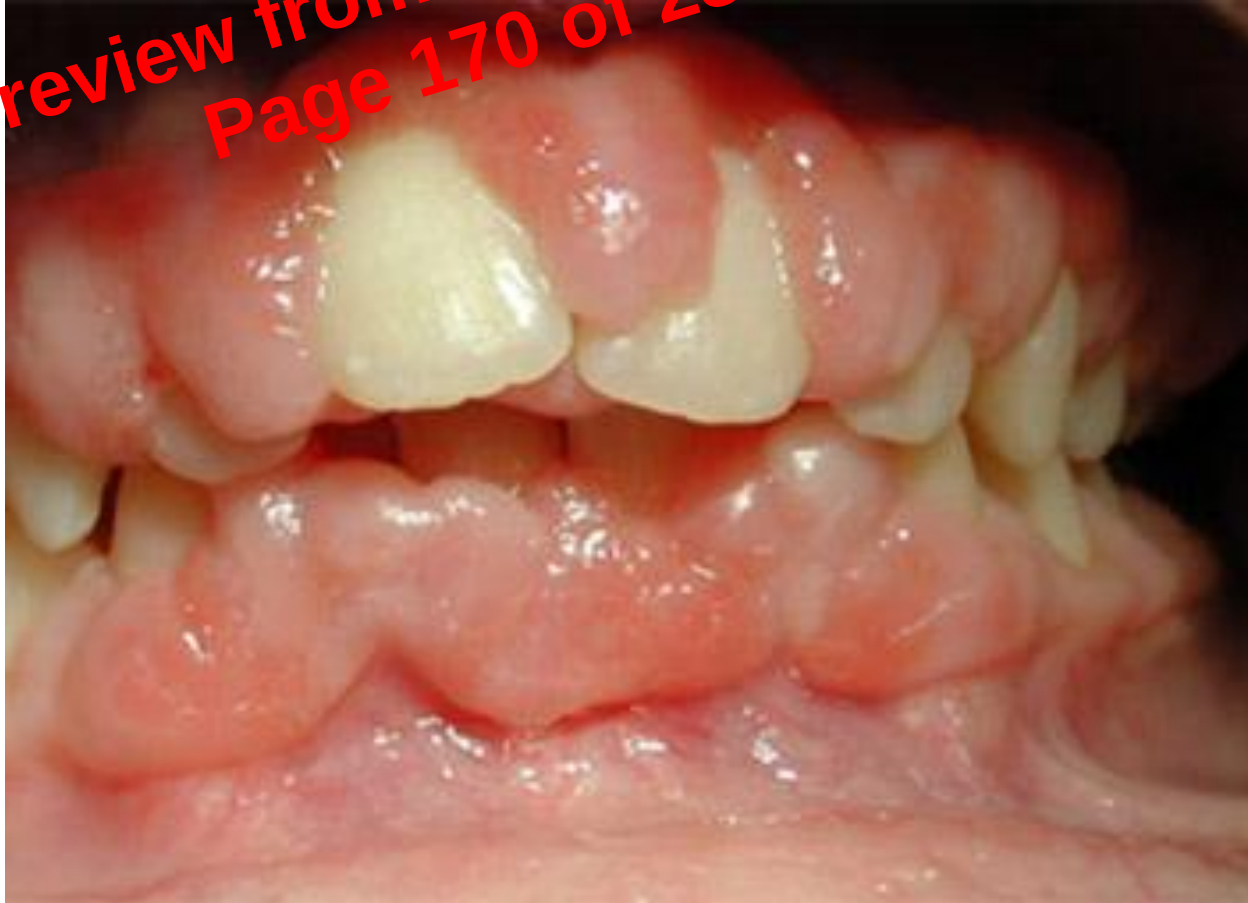

Preview from Notesale.co.uk
Page 171 of 285



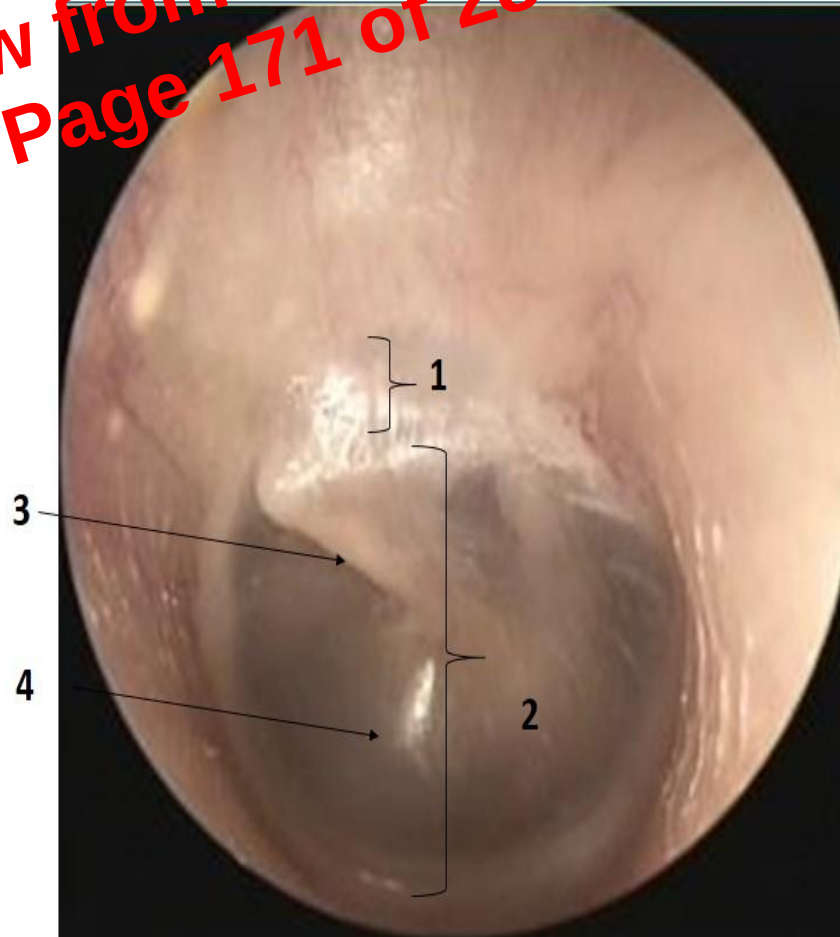

Amygdales hypertrophiées et érythémateuses

Preview from Notesale.co.uk
Page 174 of 285



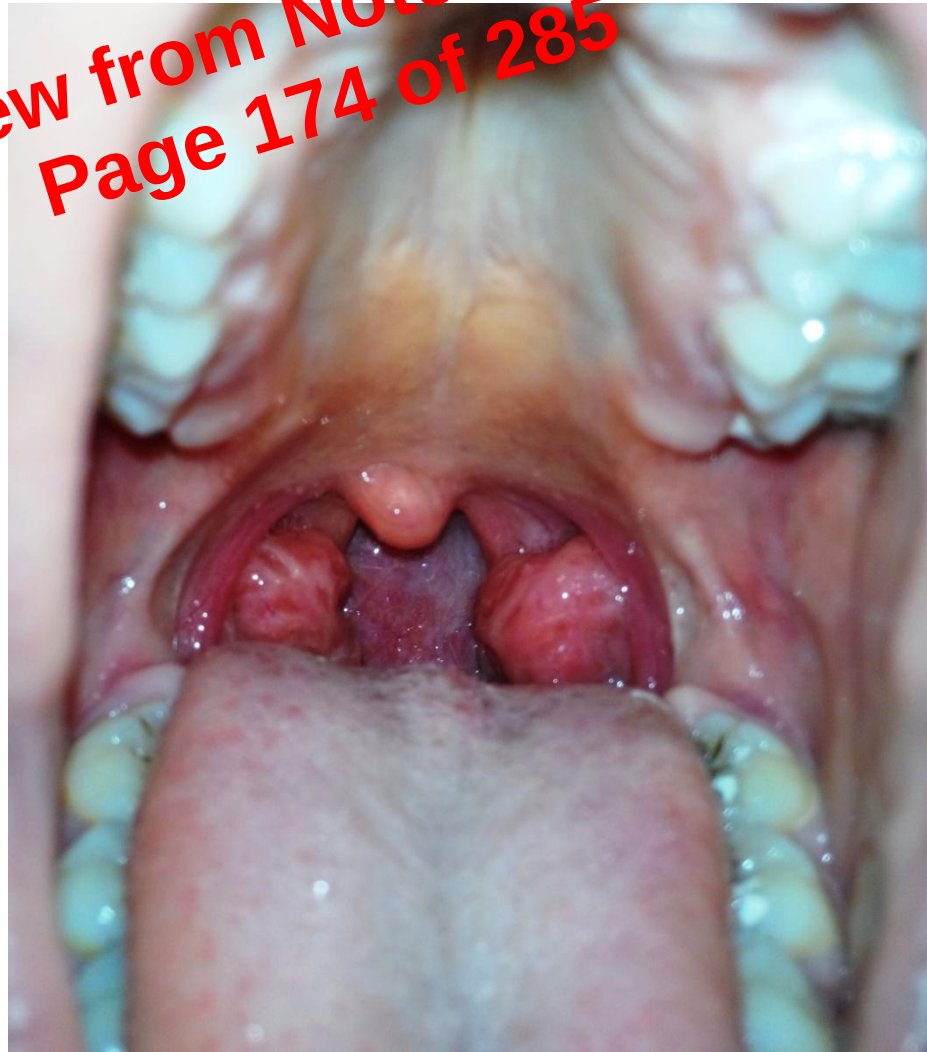

**Dépôt blanc- brun au niveau de la
langue: candidose buccale**

Preview from Notesale.co.uk
Page 176 of 285



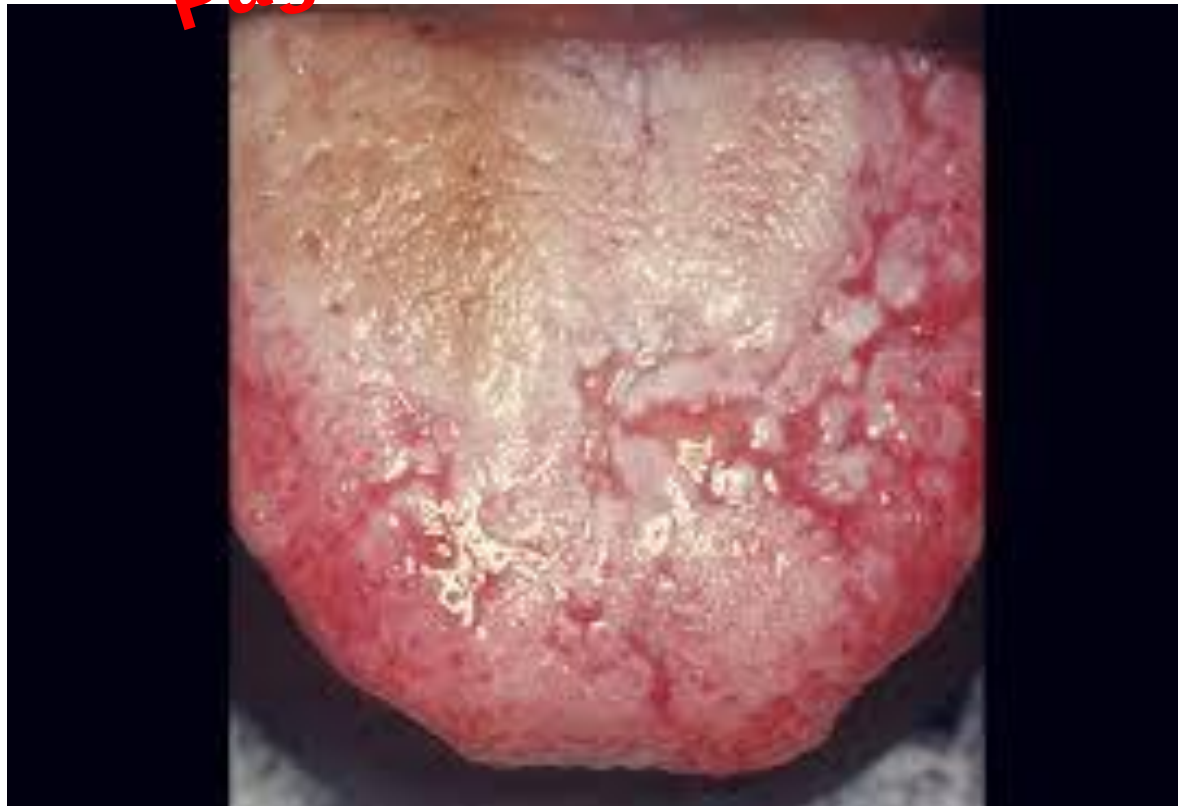

Epistaxis

Preview from Notesale.co.uk
Page 185 of 285



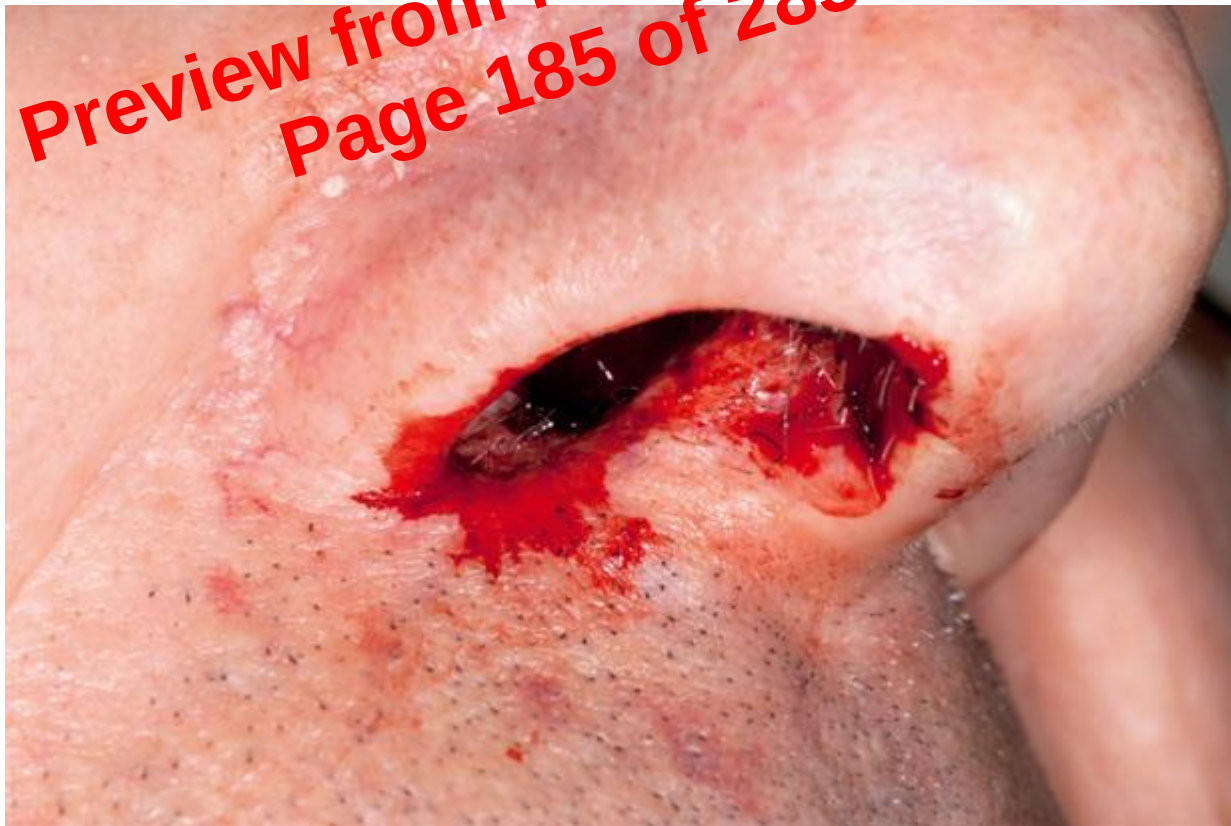

Aphte de la face interne de la lèvre inférieure

Preview from Notesale.co.uk
Page 187 of 285



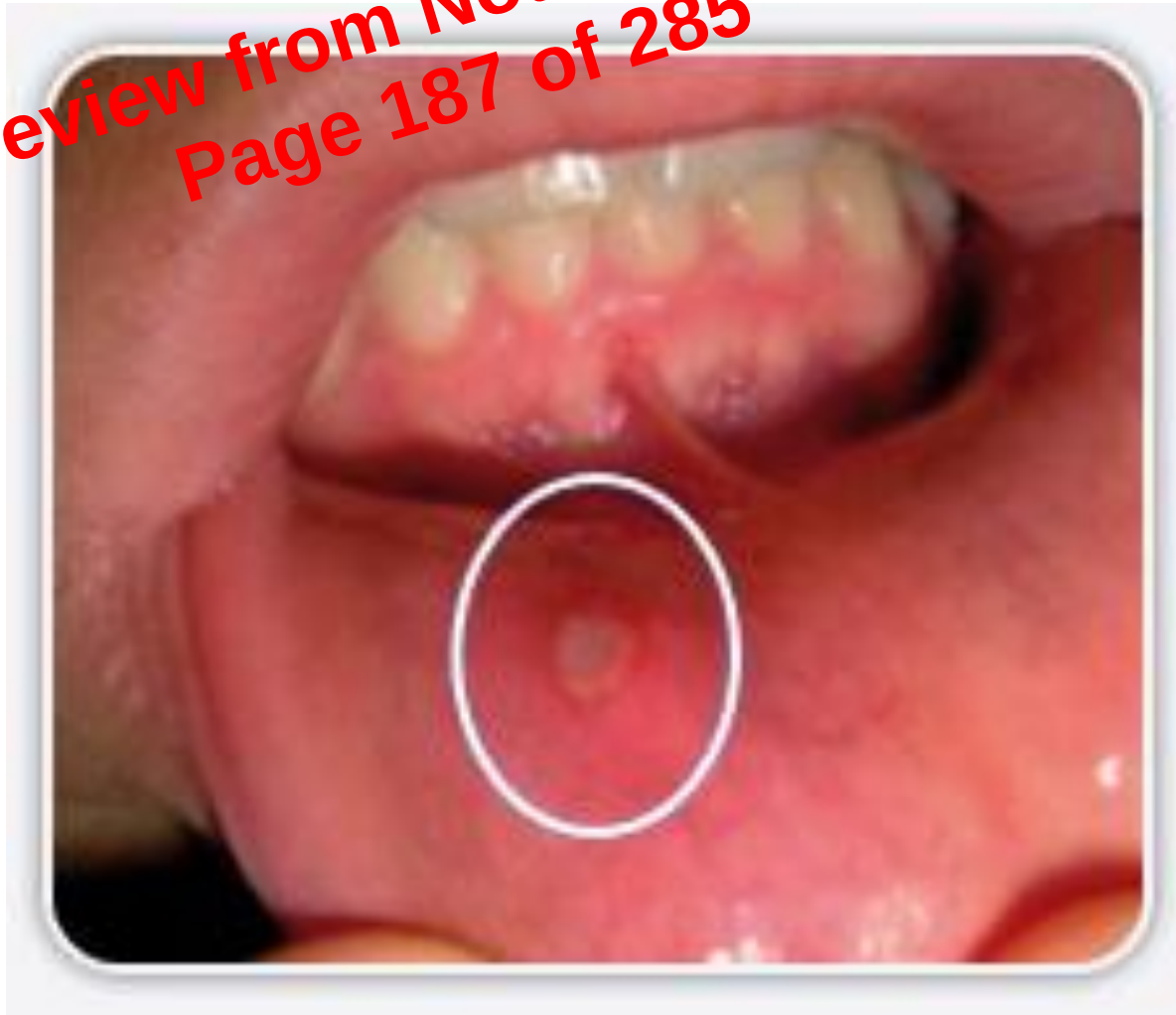

Reflexe tricipital

Preview from Notesale.co.uk
Page 235 of 285



Faciès Cushingoïde

Preview from Notesale.co.uk
Page 261 of 285



Faciès Cushingoïde



Faciès évocateur d'une acromégale

Preview from Notesale.co.uk
Page 264 of 285



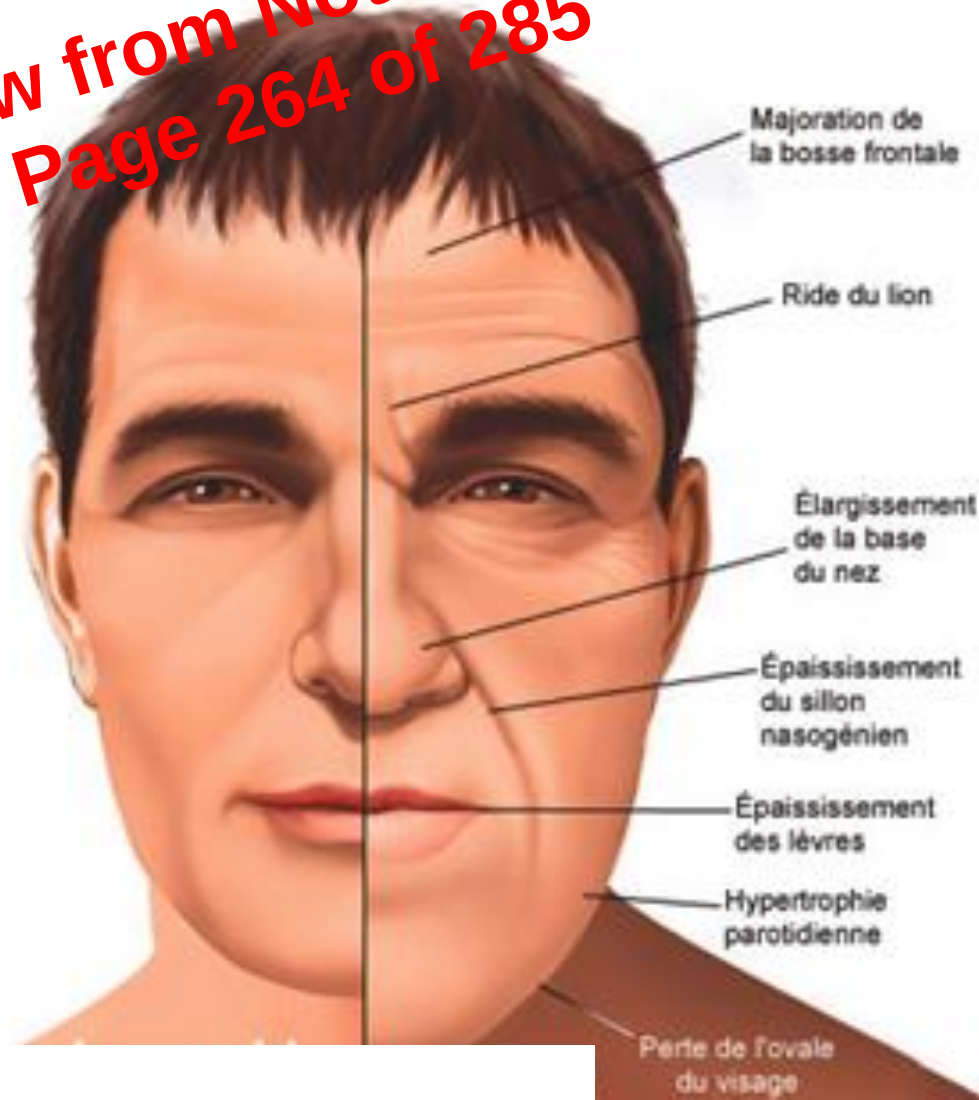

Hirsutisme

Preview from Notesale.co.uk
Page 267 of 285



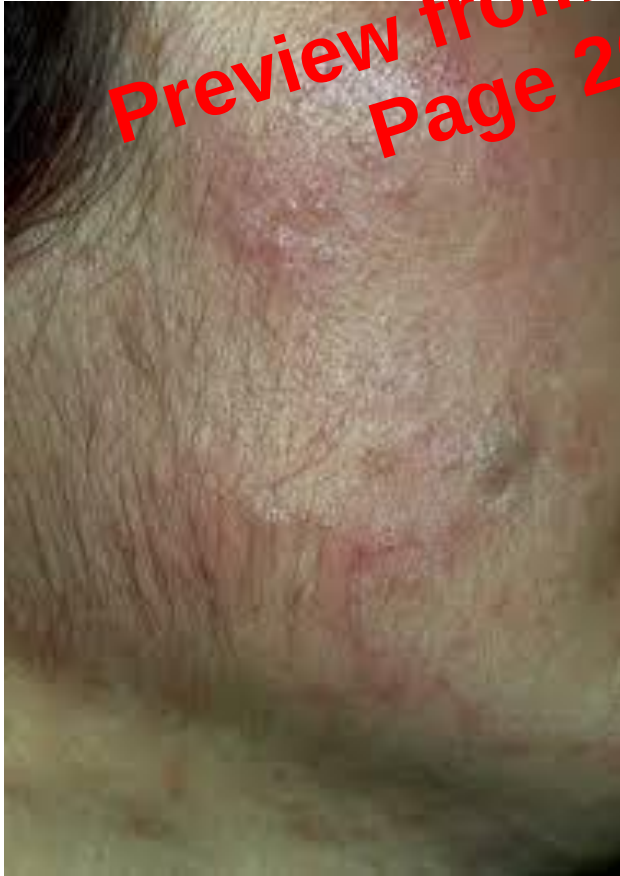

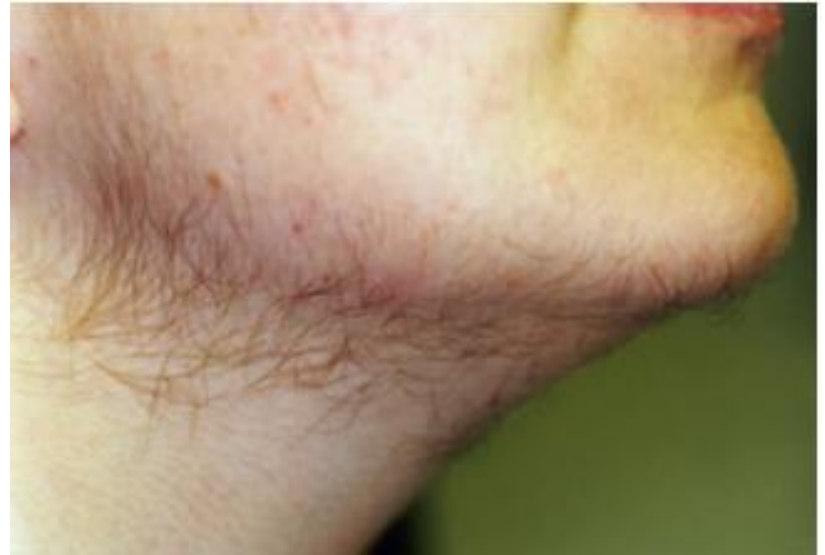

Alopécie

Preview from Notesale.co.uk
Page 269 of 285



Œdème symétrique des membres inférieurs

