Alcohol

Brain stem lesions

Tumours, haemorrhage

Cortex and cerebellar lesions

Tumours, infarction

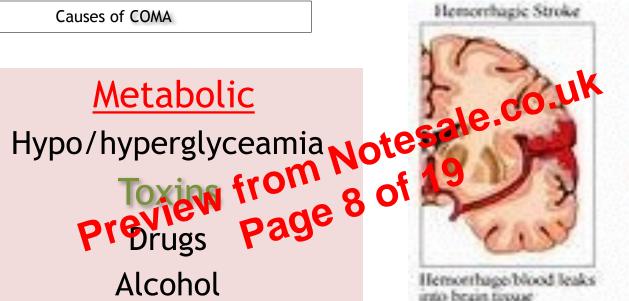



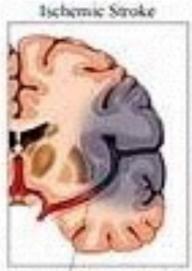

Clot stops blood supply to an area of the brain

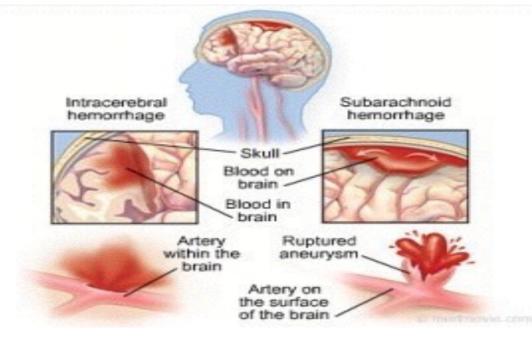

Preview from Notes aleicoettes Mellitus

Preview page 10 of 19 Hyperlipidaemia

Obcasi

Atrial fibrillation

Heart valve lesions

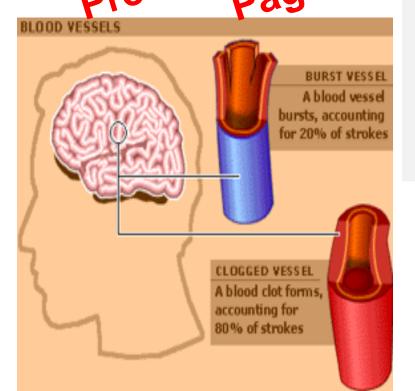

Transient ischaemic attack (TIA)

Focal deficit lasting 24 hours after which there is complete recovery Caused by emboli from carotid artery atheroma

Delerium and

Delerium

Is an acute impairment of consciousness usually worse at night

Caused mostly by drugs or fever

Preview from Notes 18 of page 18 orientation but consciousness

Caused by Alzheimer's Disease in the over 70 year olds mostly

- 10% affected at 65years
- 20% in the over 80s