- Bony fusion
- Fibrous joint
- Cartilaginous
- Synovial

Synarthroses (immovable joints)

• Sutures

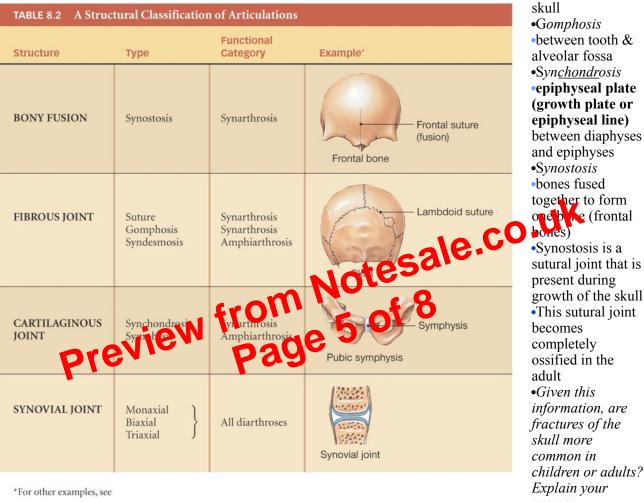

together to form one bare (frontal bones) Synostosis is a sutural joint that is growth of the skull •This sutural joint information, are fractures of the children or adults? answer. •Adults, because

•found only in the

kid's skull is made more with cartilage while adults have a harder surface

Amphiarthroses (slightly movable joints)

- Syndesmosis
 - bones are connected by fibrous connective tissue-like that between tibia and fibula that hurts • when shin splints occurs
- Symphysis
 - fibrocartilage pad in between that resist compression