LOCATION	TYPES	RHYTHM	HR	ECG	CAUSES
VENTRICULAR ARRHYTHMIAS P WAVE IS ABSENT QRS COMPLEX IS WIDENED T WAVE DEFLECTS IN OPPOSITE DIRECTION	PREMATURE VANTRICULAR CONTRACTIONS	IRREGULAR	120		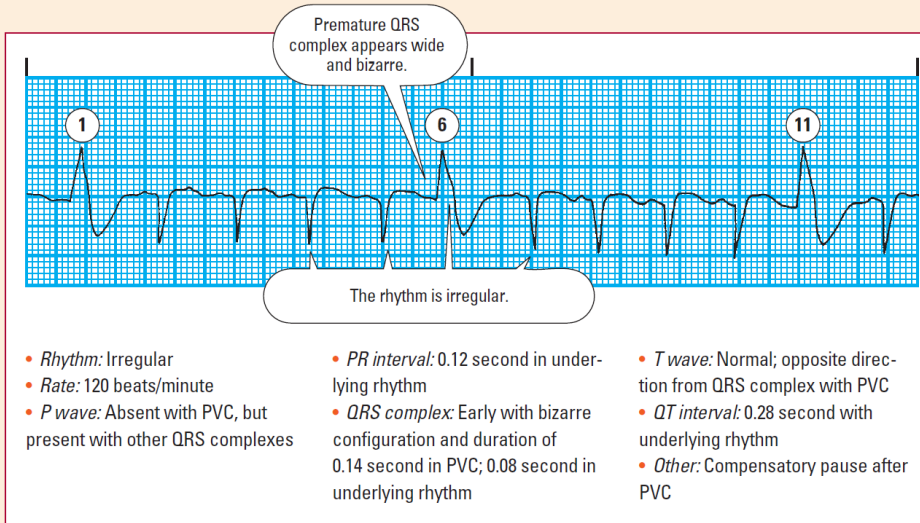 AN ECTOPIC CAUSED BY ELECTRICAL IRRITABILITY IN THE VENTRICULAR CONDUCTION SYSTEM OR MUSCLE TISSUE MAY BE PROVOKED BY: ELECTROLYTE DISTURBANCE HYPOXIA ACIDOSIS VENTRICULAR ENLARGEMENT CAFFEINE ALCOHOL DRUG INTOXICATION MYOCARDITIS
	IDIOVENTRICULAR RHYTHM 🧐	REGULAR	< 40		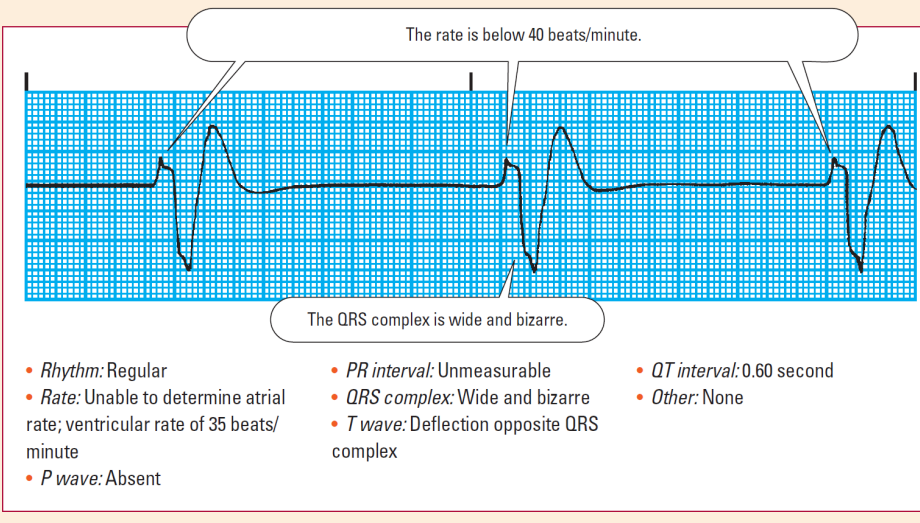 TO PREVENT VENTRICULAR STANDSTILL WHEN NO IMPULSES ARE CONDUCTED TO THE VENTRICLES FROM ABOVE THE BUNDLE OF HISS THE CELLS OF HIS-PURKINJE SYSTEM TAKE OVER AND ACT AS THE HEART'S PACEMAKER TO GENERATE ELECTRICAL IMPULSES
	ACCELERATED IDIOVENTRICULAR RHYTHM 🏃🧐	REGULAR	40-150		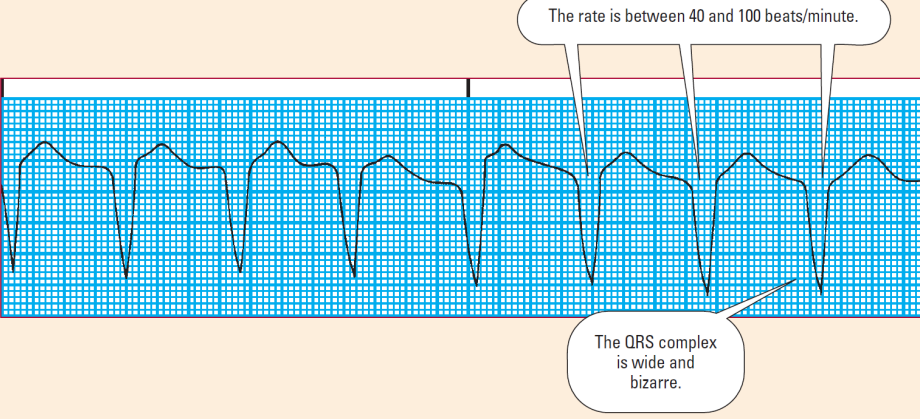 WHEN ALL OF THE HEART'S OTHER PACEMAKERS FAIL TO FUNCTION OR THERE IS A BLOCK IN THE CONDUCTION SYSTEM
	VENTRICULAR TACHYCARDIA [V-Tach]	REGULAR	150-250		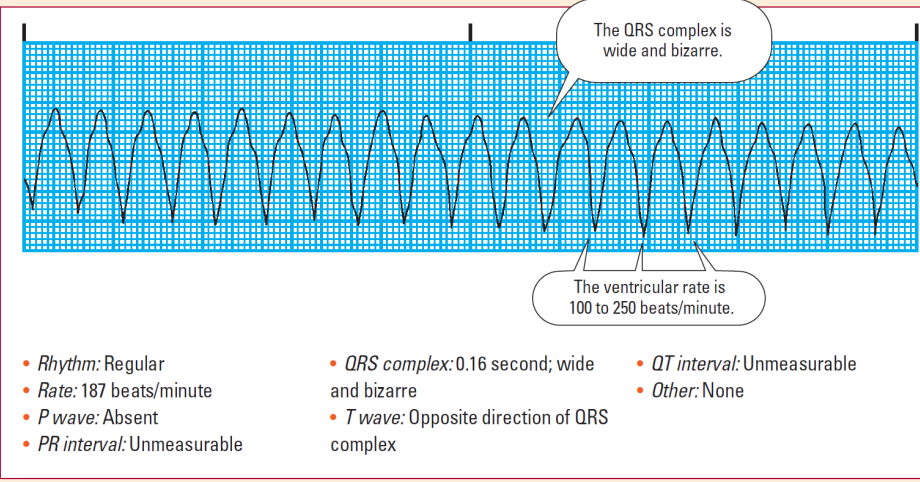 MAY PRECEDE VENTRICULAR FIBRILLATION AND SUDDEN CARDIAC DEATH RESULTS FROM INCREASED MYOCARDIAL IRRITABILITY CAUSED BY MI HEART FAILURE CARDIOMYOPATHY MYOCARDIAL ISCHEMIA CORONARY HEART DISEASE VALVULAR HEART DISEASE
	TORSADES DE POINTES	IRREGULAR	150-250		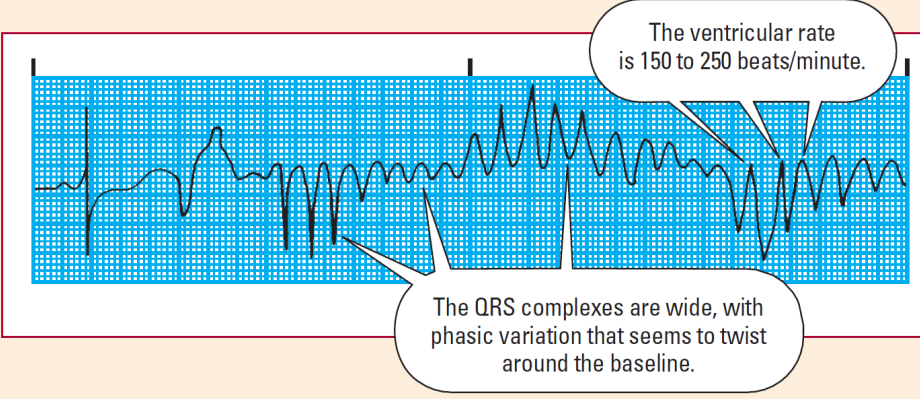 A SPECIAL FORM OF POLYMORPHIC VENTRICULAR TACHYCARDIA QRS COMPLEXES ROTATE ABOUT THE BASELINE DEFLECTING DOWNWARD AND UOWARD FOR SEVERAL BEATS مرة يغوص تحت ومرة يطش فوق 🌊
	VENTRICULAR FIBRILLATION [V-Fib]	CHAOTIC فوضوية تحتوي على			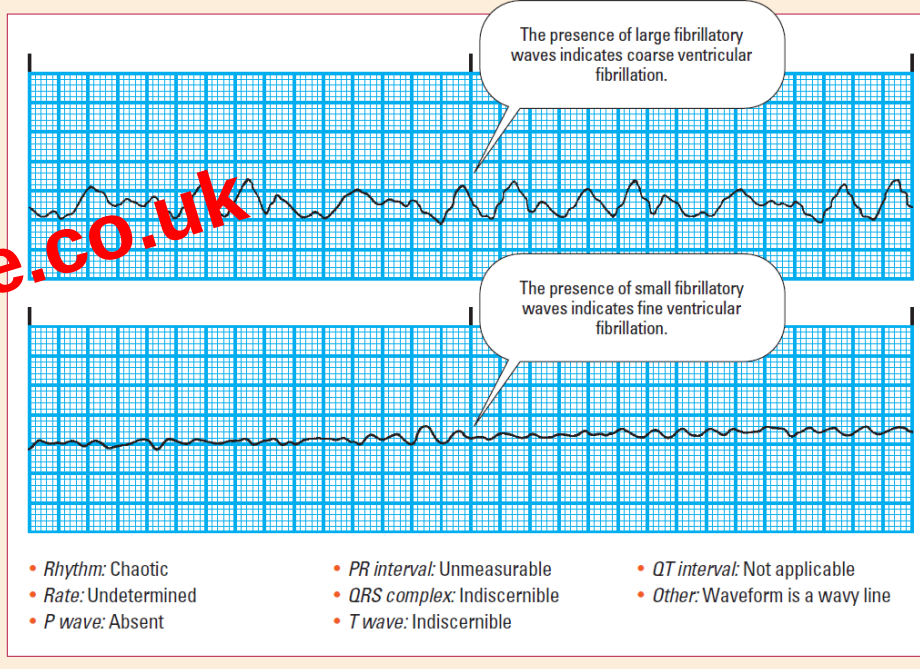 NO EFFECTIVE MUSCULAR CONTRACTION NO CARDIAC OUTPUT قلبه يهز بس ما ينبض يعني صاحبنا جالس يموت فاهمني لاه 🧐
	ASYSTOLE [VENTRICULAR STANDSTILL]				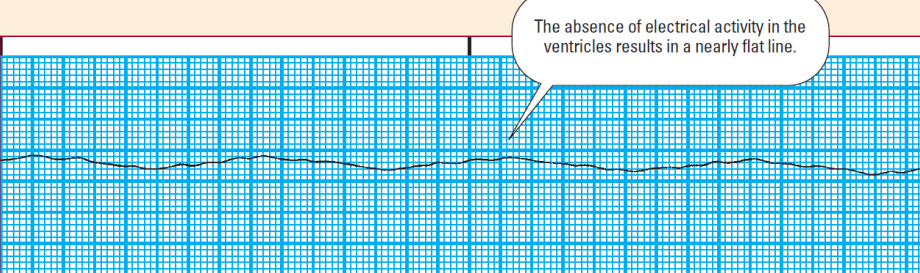 THE PATIENT IS COMPLETELY UNRESPONSIVE NO ELECTRICAL ACTIVITY IN THE HEART NO CARDIAC OUTPUT WITHOUT CPR AND APPROPRIATE TREATMENT THE PATIENT سلم عليه 🧐🙏 CAUSED BY ANYTHING THAT DISRUPTS THE BLOOD SUPPLY TO THE CARDIA MUSCLE :)
	PULSELESS ELECTRICAL ACTIVITY [PEA]				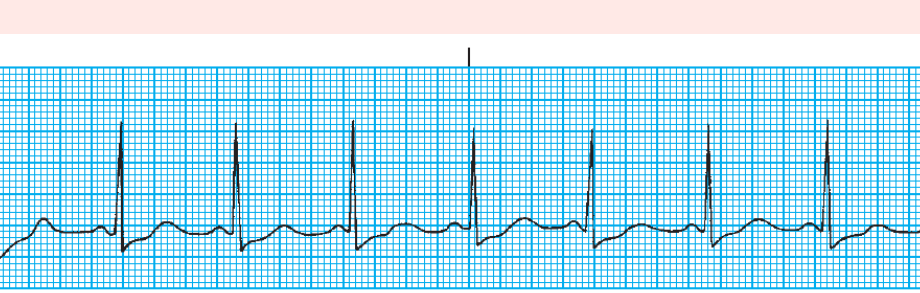 HEART MUSCLE LOSES ITS ABILITY TO CONTRACT EVEN THOUGH ELECTRICAL ACTIVITY IS PRESERVED THE PATIENT GOES INTO CARDIAC ARREST ECG SHOWS الأمور طيبة BUT THERE IS NO PULSE 🧐 CAUSED BY EVERYTHING BAD YOU CAN THINK OF THANK YOU VERY MUCH 🙏