- Carpal Bonesk

   Proximal rown

   The boat-shaped scaphoid;

  - the lunate, which has a 'crescent shape';
  - the three-sided triquetrum bone;
  - the pea-shaped pisiform

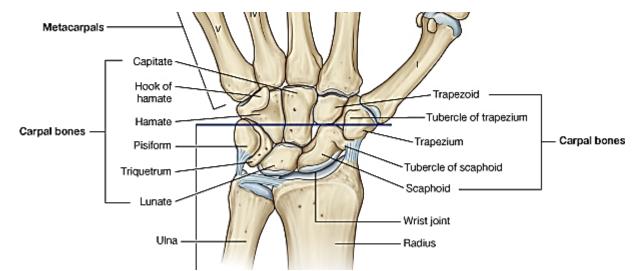

Metacarpal Bonnes

• Each of the five metatarpal bones is related to one of the page

Each metacarpal consists of a base, a shaft

(**body**), and distally, a **head** 

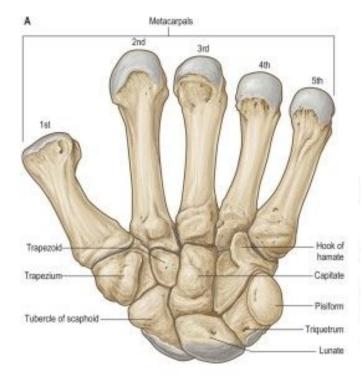

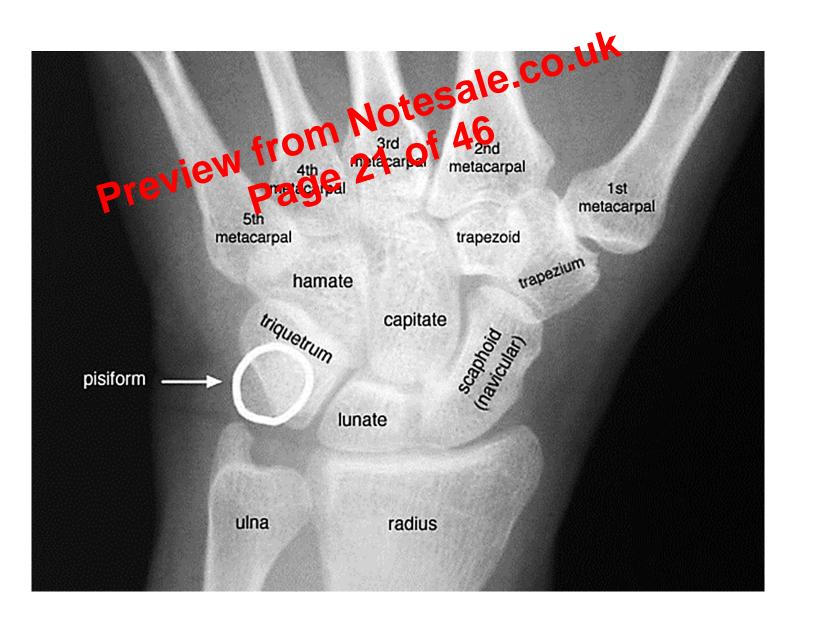

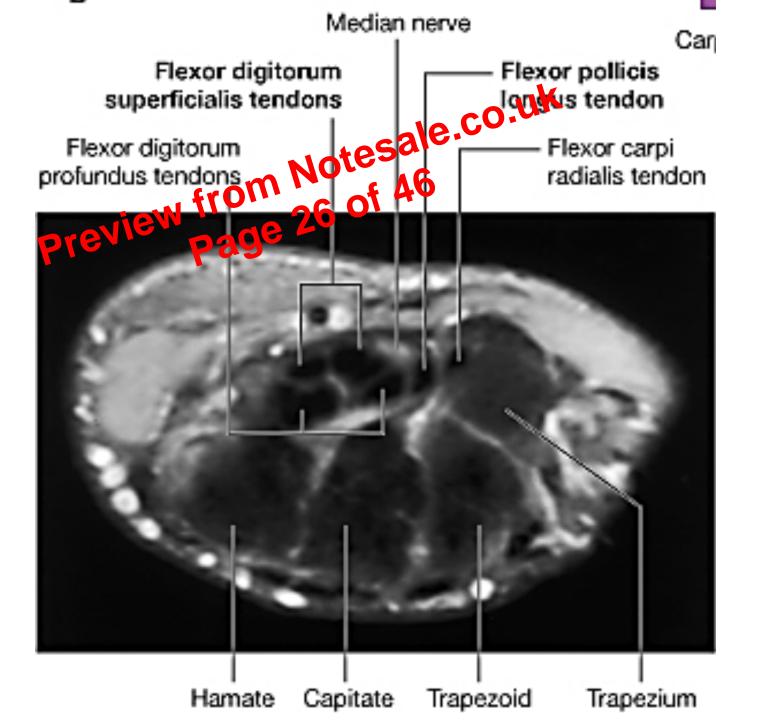

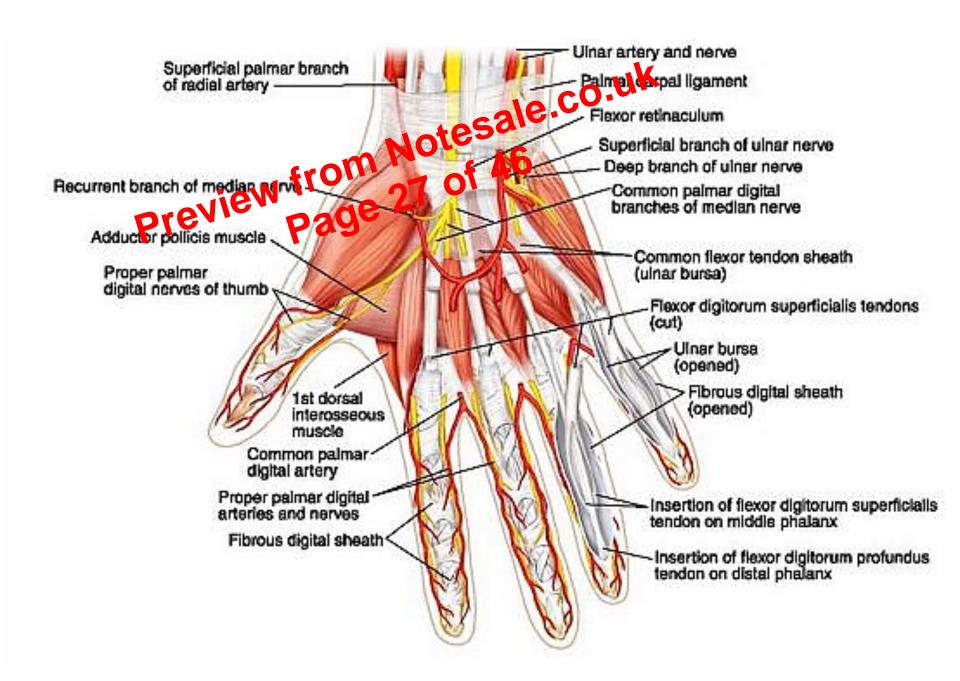

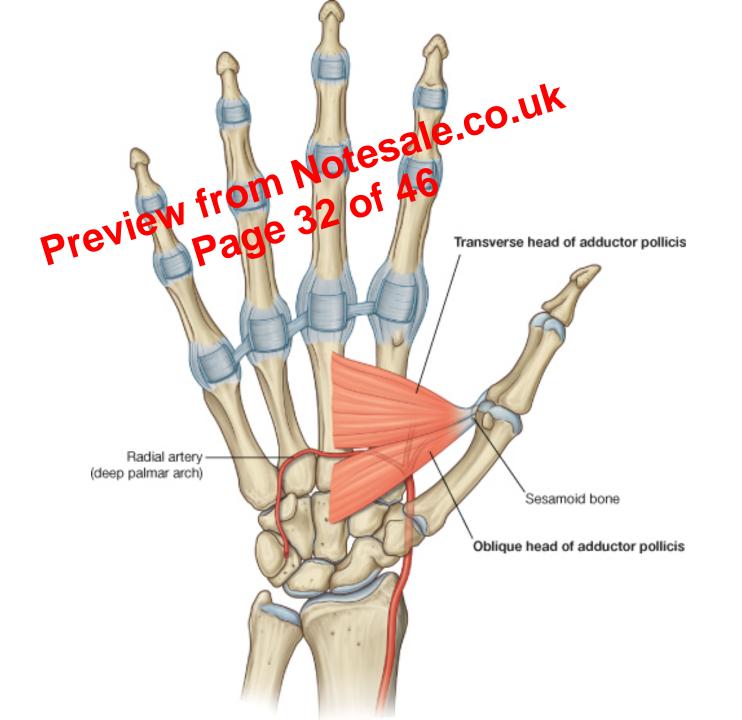

- Subclavian artery peroffes the axillary artery as itterbssep 1996 lateral margin of 1st rib and enters the axilla
- Axillary vein becomes the subclavian vein as it passes over the lateral margin of 1st rib and leaves the axilla to enter the neck
- As they pass over 1<sup>st</sup> rib, the vein and artery are separated by the insertion of the anterior scalene muscle